

# European Guideline on Chronic Pruritus

**In cooperation with the European Dermatology Forum (EDF) and the European Academy of Dermatology and Venereology (EADV)**

Elke Weisshaar<sup>1</sup>, Jacek C Szepietowski<sup>2</sup>, Florence Dalgard<sup>3</sup>, Simone Garcovitch<sup>4</sup>, Uwe Gieler<sup>5</sup>, Ana Gimenez-Arnau<sup>6</sup>, Julien Lambert<sup>7</sup>, Tabi Leslie<sup>8</sup>, Thomas Mettang<sup>9</sup>, Laurent Misery<sup>10</sup>, Ekin Savk<sup>11</sup>, Markus Streit<sup>12</sup>, Erwin Tschachler<sup>13</sup>, Joanna Wallengren<sup>14</sup>, Sonja Ständer<sup>15</sup>

1 Department of Clinical Social Medicine, Environmental and Occupational Dermatology, Ruprecht-Karls-University Heidelberg, Germany

2 Department of Dermatology, Venereology and Allergology, Wroclaw Medical University, Poland

3 Department of Dermatology and Venerology, Skane University Hospital, Lund University, Malmö, Sweden and National Centre for Dual Diagnosis, Innlandet Hospital Trust, Brummundal, Norway

4 Institute of Dermatology, F. Policlinico Gemelli IRCCS, Università Cattolica del Sacro Cuore, Rome, Italy

5 Department of Psychosomatic Dermatology, Clinic for Psychosomatic Medicine, University of Giessen, Germany

6 Department of Dermatology, Hospital del Mar- Institut Mar d'Investigacions Mèdiques (IMIM), Universitat Autònoma de Barcelona (UAB), Barcelona, Spain

7 Department of Dermatology, University Hospital of Antwerp, University of Antwerp, Belgium

8 Department of Dermatology, Royal Free Hospital, London, UK

9 Department of Nephrology, DKD Helios Wiesbaden, Germany

10 Department of Dermatology, University Hospital Brest, France

11 Department of Dermatology, Adnan Menderes University, Aydin, Turkey

12 Department of Dermatology, Kantonsspital Aarau, Switzerland

13 Department of Dermatology, Medical University Vienna, Austria

14 Lund University, Skane University Hospital, Department of Clinical Sciences Lund, Dermatology and Venereology, Lund, Sweden

15 Department of Dermatology, Center for Chronic Pruritus, University Hospital Muenster, Germany

## **Corresponding authors:**

Sonja Ständer M.D.  
Center for Chronic Pruritus, Department of Dermatology  
University Hospital Münster  
Von-Esmarch-Str. 58  
D-48149 Münster, Germany  
Tel: 0049-251-8356510 Fax: 0049-251-8352559  
Email: [sonja.staender@uni-muenster.de](mailto:sonja.staender@uni-muenster.de)

Elke Weisshaar M.D.  
Dept. Clinical Social Medicine, Occupational and Environmental Dermatology  
Ruprecht-Karls University Heidelberg  
Voßstr. 2  
D-69115 Heidelberg, Germany  
Tel: 0049-6221-568752 Fax: 0049-6221-565584  
Email: [elke.weisshaar@med.uni-heidelberg.de](mailto:elke.weisshaar@med.uni-heidelberg.de)

## Abstract

Pruritus is a frequent symptom in medicine. Population-based studies show that every 5<sup>th</sup> person in the general population has suffered from chronic pruritus (CP) at least once in the lifetime with a 12-month incidence of 7%. In patient populations its frequency is much higher depending on the underlying cause, ranging from around 25% in haemodialysis patients to 100% in skin diseases such as urticaria and atopic dermatitis (AD). Pruritus may be the result of a dermatological or non-dermatological disease. Especially in non-diseased skin it may be caused by systemic, neurological or psychiatric diseases, as well as being a side effect of medications. In a number of cases CP may be of multifactorial origin. Pruritus needs a precise diagnostic work-up. Management of CP comprises treatment of the underlying disease and topical treatment modalities, including symptomatic antipruritic treatment, ultraviolet phototherapy and systemic treatment. Treating CP needs to be targeted, multimodal and performed in a step-wise procedure requiring an interdisciplinary approach. We present the updated European guideline on chronic pruritus by a team of European pruritus experts from different disciplines.

This version is an updated version of the guideline that was published in 2012 and updated in 2014 ([www.euroderm.org](http://www.euroderm.org)).

Conflict of Interest: see table enclosed

Financial support: none

Composition of the guideline group: experts in the field from Europe. More than 30% are European Academy of Dermatology and Venereology (EADV) members

## Abbreviations and explanations

|          |   |
|----------|---|
| AD       | Atopic dermatitis                                 |
| AEP      | Atopic eruption of pregnancy                      |
| CGRP     | Calcitonin gene-related peptide                   |
| CKD      | Chronic kidney disease                            |
| CNS      | Central nervous system                            |
| CNPG     | Chronic nodular prurigo                           |
| CP       | Chronic pruritus (longer than 6 weeks)            |
| CPG      | Chronic prurigo                                   |
| CSU      | Chronic spontaneous urticaria                     |
| DIF      | Direct immunofluorescence                         |
| ICP      | Intrahepatic cholestasis of pregnancy             |
| IFSI     | International Forum on the Study of Itch          |
| IIF      | Indirect immunofluorescence                       |
| IL       | Interleukin                                       |
| Itch     | Synonym of pruritus                               |
| NRS      | Numerical rating scale                            |
| NSAID    | Non-steroidal anti-inflammatory drugs             |
| PAR      | Proteinase-activated receptor                     |
| PBC      | Primary biliary cirrhosis                         |
| PEP      | Polymorphic eruption of pregnancy                 |
| PG       | Pemphigoid gestationis                            |
| Pruritus | A skin sensation that elicits the urge to scratch |
| PUO      | Pruritus of undetermined origin                   |
| PTH      | Parathyroid hormone                               |
| PV       | Polycythaemia vera                                |
| RCT      | Randomised controlled trials                      |
| SSRI     | Selective serotonin re-uptake inhibitors          |
| TRP      | Transient receptor potential                      |
| UP       | Uremic pruritus                                   |
| UV       | Ultraviolet                                       |
| VAS      | Visual analogue scale                             |
| VIP      | Vasoactive intestinal peptide                     |
| VRS      | Visual rating scale                               |

|        |   |     |
|--------|---|-----|
| 1      | The challenge of writing this guideline.....                          | 5   |
| 2      | Definitions and clinical classification.....                          | 6   |
| 3      | Epidemiology of chronic pruritus .....                                | 7   |
| 4      | The clinical picture of chronic pruritus .....                        | 9   |
| 4.1    |   |     |
| 4.1.1  | Chronic Pruritus in lesional and non-lesional skin .....              | 9   |
| 4.1.2  | Pruritus in kidney disease .....                                      | 9   |
| 4.1.3  | Pruritus in hepatobiliary diseases (cholestatic pruritus) .....       | 10  |
| 4.1.4  | Pruritus in metabolic and endocrine diseases .....                    | 11  |
| 4.1.5  | Pruritus in malignancy.....   | 11  |
| 4.1.6  | Pruritus in infectious diseases .....                                 | 12  |
| 4.1.7  | Pruritus in neurological diseases .....                               | 13  |
| 4.1.8  | Pruritus in psychiatric diseases.....                                 | 14  |
| 4.1.9  | Drug-induced chronic pruritus.....                                    | 14  |
| 4.2    | Specific patient populations .....                                    | 15  |
| 4.2.1  | Chronic pruritus in the elderly .....                                 | 15  |
| 4.2.2  | Chronic pruritus in pregnancy.....                                    | 15  |
| 4.2.3  | Chronic pruritus in children .....                                    | 16  |
| 5      | Diagnostic management .....   | 178 |
| 5.1    | Patient history and clinical examination.....                         | 178 |
| 5.2    | Diagnostic algorithm and diagnostics .....                            | 21  |
| 6      | Therapy .....   | 212 |
| 6.1    | Therapy: general principles including emollients.....                 | 212 |
| 6.2    | Causative therapy and aetiology-specific treatment.....               | 23  |
| 6.3    | Topical therapy .....   | 24  |
| 6.3.1  | Local anaesthetics .....  | 24  |
| 6.3.2  | Zinc, menthol and camphor .....                                       | 25  |
| 6.3.3  | Capsaicin .....   | 26  |
| 6.3.4  | Topical glucocorticosteroids.....                                     | 27  |
| 6.3.5  | Tacrolimus and pimecrolimus .....                                     | 28  |
| 6.3.6  | Acetylsalicylic acid .....  | 29  |
| 6.3.7  | Doxepin .....   | 30  |
| 6.3.8  | Topical mast cell inhibitors .....                                    | 30  |
| 6.4    | Systemic therapy .....  | 30  |
| 6.4.1  | Antihistamines.....   | 30  |
| 6.4.2  | Mast cell inhibitors.....   | 33  |
| 6.4.3  | Glucocorticosteroids .....  | 33  |
| 6.4.4  | Opioid receptor agonists and antagonists .....                        | 34  |
| 6.4.5  | Gabapentin and pregabalin.....  | 35  |
| 6.4.6  | Antidepressants .....   | 36  |
| 6.4.7  | Serotonin receptor antagonists .....                                  | 38  |
| 6.4.8  | Thalidomide.....  | 39  |
| 6.4.9  | Leukotriene receptor antagonists and TNF $\alpha$ antagonists .....   | 39  |
| 6.4.10 | Cyclosporine, methotrexate, azathioprine and tacrolimus .....         | 40  |
| 6.4.11 | Neurokinin receptor 1 antagonist .....                                | 41  |
| 6.4.12 | Biologics .....   | 42  |
| 6.4.13 | Physical treatment modalities .....                                   | 43  |
| 6.5    | Ultraviolet phototherapy.....   | 45  |
| 6.6    | Treatment in special populations.....                                 | 48  |
| 6.6.1  | Treatment of chronic pruritus in the elderly .....                    | 48  |
| 6.6.2  | Treatment of chronic pruritus in pregnancy .....                      | 50  |
| 6.6.3  | Treatment of chronic pruritus in children .....                       | 51  |
| 6.7    | Psychosomatic therapy (relaxation techniques and psychotherapy) ..... | 533 |
| 7      | Key summary of discussion .....                                       | 54  |
| 8      | References .....  | 70  |

## **1 The challenge of writing this guideline**

Chronic pruritus (CP) is a frequent symptom in the general population and in many skin and systemic diseases (Weisshaar and Dalgard 2009). Due to its severity and the fact that it is frequently refractory to therapy, it causes a high burden and impairs quality of life. This guideline addresses all causes and types of CP including chronic prurigo. In its early stage, CP is considered a symptom of the underlying disease. However, with time, CP may develop its own dynamics that are no longer linked to the course of the underlying disease. In this stage, and much like chronic pain, this can be considered a distinct syndrome (CP syndrome) or even a disease in its own right. The observation that different patients with CP report similar severity, course and burden of CP despite the diversity of the underlying origins supports the view that CP requires independent consideration. Nevertheless, this guideline presents a diagnostic and therapeutic approach that is applicable to all types of CP. However, as a consequence of the diversity of possible underlying diseases, each form of CP should also be considered individually. Studies have demonstrated that early intervention in certain types of CP may lead to a significant improvement [e.g. therapy of polycythemia vera-associated aquagenic pruritus with janus kinase (JAK) inhibitors].

Still, there is a significant lack of randomised controlled trials (RCTs) investigating different types of CP in detail, which can be explained by the diversity and complexity of this symptom, the multifactorial aetiologies of pruritus and the lack of well-defined outcome measures, biomarkers and therapy targets. To complicate matters, RCTs exist for some types of pruritus, but with conflicting results. However, new therapies for improved medical care have been suggested and are summarised in this guideline. Expert recommendations are also provided. In addition, if the underlying cause is detected, disease-specific guidelines should be consulted [e.g. atopic dermatitis (AD) (Misery, Alexandre et al. 2007, Magerl, Borzova et al. 2009, Darsow, Wollenberg et al. 2010, Wollenberg, Oranje et al. 2016), urticaria (Zuberbier, Aberer et al. 2018), scabies (Salavastru, Chosidow et al. 2017), adult palliative care (Siemens, Xander et al. 2016)]. The health care systems in many countries and their social economic situation with ever diminishing financial resources increase the need for guidelines. These recommendations are based on a consensus of participating countries, while also

allowing for adaptation to country-specific treatment modalities and health care structures. Furthermore, it should be borne in mind that several topical and systemic therapies can only be prescribed “off-label” and require informed consent. If such “off-label” therapies cannot be initiated in the physician’s office, cooperation with a specialised centre for pruritus might be helpful. The guideline addresses all medical disciplines that work with patients suffering from CP.

This updated and revised guideline considers the Appraisal of Guideline Research and Evaluation Instrument (AGREE 2015) and the methods of the GRADE working group ([www.gradeworkinggroup.org](http://www.gradeworkinggroup.org)). All consented recommendations are written at the end of each section on treatment in Sect. 6.

## **2 Definitions and clinical classification**

The definitions presented in this guideline are based on the terminology defined by the International Forum for the Study of Itch (IFSI). The European participants of this guideline agreed to use this terminology. All contributors accept pruritus and itch to be synonymous. This guideline also defines pruritus/itch as a sensation that provokes the desire to scratch. Patients do not only scratch; they also rub, pinch or damage their skin with devices (all summarised from this point onward under the term scratching). In some diseases involving itch, patients' scratching does not lead to skin damage (e.g. urticaria); in other diseases, scratching leads to a worsening of itch (e.g. urticaria factitia) and is accordingly avoided. These differences hinder scratching or scratch lesions from serving as common objective markers for the severity of itch.

According to the IFSI, CP is defined as pruritus lasting 6 weeks or longer (Ständer, Weisshaar et al. 2007). This is a practical distinction defined by clinicians in order to facilitate the decision to perform a diagnostic work-up. In some cases, pruritus may precede the diagnosis of the underlying disease by years (premonitory pruritus); in others, it is the early sign of a neoplastic disease such as Hodgkin lymphoma (paraneoplastic disease). In line with the IFSI, the term “pruritus sine materia” will not be used in this guideline (Ständer, Weisshaar et al. 2006). In patients with no identified underlying disease, the term “pruritus of unknown origin” or “pruritus of undetermined origin” (PUO) is used. The term “pruritus of unknown aetiology” should be avoided as in most clinically well-defined forms of pruritus the

neurobiological mechanisms of CP are unknown [e.g. chronic kidney disease (CKD)-associated pruritus].

The IFSI classification comprises a clinical distinction of patients with Group I pruritus on primarily diseased/inflamed skin, Group II pruritus on normal skin and Group III pruritus with chronic secondary scratch lesions (Ständer, Weisshaar et al. 2007). According to this classification, the aetiology of CP is classified into categories as “dermatological”, “systemic”, “neurological”, “somatoform”, “mixed origin” and “others” (Ständer, Weisshaar et al. 2007). Neurological pruritus refers mostly to diseases involving the central and/or peripheral nervous system resulting in diseased or malfunctioning neurons firing action potentials with origins at any point along the afferent pathway (Twycross, Greaves et al. 2003, Oaklander 2012). In most cases, this is better described as neuropathic pruritus inducing an overlap of pain, pruritus and par- or dysaesthetic sensations. Somatoform pruritus is defined as pruritus where psychic, psychiatric and psychosomatic factors play a critical role in the onset, intensity, aggravation or persistence of the pruritus.

### **3 Epidemiology of chronic pruritus**

Data on the prevalence of CP is very limited. The prevalence of CP seems to increase with age (Rea, Newhouse et al. 1976), but epidemiological studies are lacking. It is estimated that about 60% of the elderly (over 65 years of age) suffer from mild to severe occasional pruritus every week (Zylicz, Twycross et al. 2004), referred to as pruritus in the elderly. A population-based cross-sectional study in 19,000 adults showed that about 8%–9% of the general population experienced acute pruritus, which was a dominant symptom across all age groups (Dalgard, Svensson et al. 2004). Moreover, it was revealed that pruritus is strongly associated with chronic pain (Dalgard, Dawn et al. 2007). Recent surveys indicate a point prevalence of CP to be around 13.5% in the general adult population (Matterne, Apfelbacher et al. 2011, Matterne, Apfelbacher et al. 2013) and 16.8% in employees seeking early detection cancer screenings (Ständer, Schäfer et al. 2010). The 12-month-prevalence of CP was 16.4% and its lifetime prevalence 22.0% in a German population-based cross-sectional study (Matterne, Apfelbacher et al. 2011). All these data suggest a higher prevalence of CP in the general population than previously reported (Matterne, Apfelbacher et al. 2011). For the first time, a recent study found a 12-month cumulative incidence of CP of

7% and incident pruritus was significantly associated with higher age (Matterne, Apfelbacher et al. 2013). Multivariate analysis revealed eczema, dry skin, asthma, liver disease, an elevated body mass index and higher anxiety scores to be determinants of prevalent CP (Matterne, Apfelbacher et al. 2013).

CP may be due to both dermatological and systemic diseases. However, the origin of pruritus is unknown in up to 20% of affected patients (Weisshaar and Dalgard 2009). For example, pruritus is present in all patients with AD and urticaria (Yosipovitch, Goon et al. 2002) and in about 80% of psoriatic patients (Szepietowski, Reich et al. 2002, Szepietowski, Reich et al. 2004). Systemic diseases such as primary biliary cirrhosis (PBC) and CKD are associated with CP in 80%–100% and 25%–70%, respectively (Szepietowski and Salomon 2004); however, the great variability of numbers may be explained by a lack of disease definition and prevalence estimates. The first representative cohort study investigating CP in haemodialysis patients showed 25.2% to suffer from CP (point prevalence), while the lifetime prevalence was 35.2% (Weiss, Mettang et al. 2016). Pruritus is a frequent symptom in patients with Hodgkin's lymphoma, occurring in more than 30% of this patient group (Weisshaar and Dalgard 2009). In a retrospective study on 139 patients with CP, most cases of severe and long-lasting itch were found in patients with multiple systemic diseases and in patients with pruritus of unknown origin, while pruritus of the scalp and face was often a presenting symptom of psychiatric disease (Ferm, Sterner et al. 2010).

Only few studies have addressed the frequency of pruritus in primary care. According to the Australian BEACH Program, a continuous national study of general practice activity, pruritus was the presenting complaint for 0.6% of consultations, excluding perianal, periorbital or auricular pruritus (Britt, Pan et al. 2004). In the UK, the fourth national study of morbidity statistics from general practice (McCormick, Fleming et al. 1995) was conducted in 1991/1992 with 502,493 patients (1% sample of England and Wales), resulting in 468,042 person-years at risk. Pruritus and related conditions were present in 1.04% of consultations (male, 0.73%; female, 1.33%). In Crete, where patients with cutaneous disorders mostly present to hospitals rather than to primary care centres, PUO was diagnosed in 6.3% of 3,715 patients in 2003 (Symvoulakis, Krasagakis et al. 2006). In Germany and the Netherlands the prevalence of pruritus as a reason for consultation in primary care resulted in approximately



0.7% of all consultations, most of these resulting in a diagnosis of skin disease (SESAM2 study from 1999–2000, unpublished data from the Dutch Transition project from 1995 to 2003) (Frese, Herrmann et al. 2011).

The reader is referred to Sect. 4.2 for a more detailed discussion of the epidemiology of CP in specific patient populations..

## **4 The clinical picture of chronic pruritus**

### **4.1.1 Chronic Pruritus in lesional and non-lesional skin**

CP may occur as a common symptom in patients with dermatoses with primary skin lesions and systemic, neurologic and psychiatric/psychosomatic diseases without primary skin lesions (Ständer et al. 2007). In the three latter instances, the skin may appear normal or have skin lesions induced by scratching. In chronic and severe cases, patients can develop chronic prurigo (CPG), which may present as chronic nodular prurigo (CNPG) or other subtypes (Pereira, Steinke et al. 2018). In these cases, a clinical diagnosis is difficult to establish and diagnostics should be performed. Systemic diseases frequently accompanied by pruritus are summarised in Table 1. In recent years, several entities of pruritus on inflamed and normal skin have been characterised in more detail. Some frequent patient populations and systemic diseases inducing CP are presented in the following sections.

### **4.1.2 Pruritus in kidney disease**

The pathophysiology of CKD-associated pruritus is unknown. Implicated mechanisms have included direct metabolic factors: increased concentrations of divalent ions (calcium, magnesium), parathyroid hormone (PTH), histamine and tryptase, dysfunction of peripheral or central nerves, the involvement of opioid receptors ( $\mu$ - and  $\kappa$ -receptors) and xerosis cutis (dry skin) have been suggested as likely candidates (Blachley, Blankenship et al. 1985, Stockenhuber, Sunder-Plassmann et al. 1987, Stahle-Backdahl, Hagermark et al. 1989, Peer, Kivity et al. 1996, Pauli-Magnus, Mikus et al. 2000, Dugas-Breit, Schopf et al. 2005, Wikstrom, Gellert et al. 2005, Duque, Thevarajah et al. 2006, Kimmel, Alscher et al. 2006). Some data point to a possible role for micro-inflammation, which is relatively frequent in uraemia (Mettang, Pauli-Magnus et al. 2002, Kimmel, Alscher et al. 2006). Two uremic toxins, p-cresylsulfate and indoxylsulfate, were recently

suggested to be involved in the pathogenesis of CP in kidney disease (Wang, Lu et al. 2016).

One representative study on CP in 177 haemodialysis patients showed that 43.5% had normal looking skin (IFSI II), 37.9% had secondary scratch lesions including CPG (IFSI III) and 18.6% had a skin disease (IFSI I) (Hayani, Weiss et al. 2016).

#### 4.1.3 Pruritus in hepatobiliary diseases (cholestatic pruritus)

CP is a frequent symptom in patients with hepatobiliary disease and cholestasis due to mechanical obstruction, metabolic disorders or inflammatory diseases (Bergasa 2005, Beuers, Kremer et al. 2014, Kremer, Bolier et al. 2014). It is termed cholestatic pruritus (ChP), although cholestasis is not a prerequisite of pruritus related to diseases of the liver. ChP may be quite severe and can even precede the diagnosis of, e.g. primary biliary cholangitis (PBC) by years (Bergasa, Mehlman et al. 2000, Kremer, Namer et al. 2015). Pruritus is less frequent in patients with infectious liver disease (hepatitis B or C) or toxic liver disease (e.g. alcohol-induced). The true prevalence of CP in hepatobiliary diseases is not known due to lacking epidemiological data. It seems that CP is most frequent in PBC, primary sclerosing cholangitis (PSC) and secondary sclerosing cholangitis (SSC). CP usually peaks in the evening and night, frequently presenting without any primary skin lesion but sometimes with secondary scratch lesions and CPG. It is often generalised, affecting palms and soles in the early stage (Cacoub, Poynard et al. 1999).

It has recently been shown that increased serum autotaxin (ATX) [the enzyme that metabolises lysophosphatidylcholine (LPC) into lysophosphatidic acid (LPA)] levels, and thereby increased LPA levels, are specific for pruritus in cholestasis, including intrahepatic cholestasis of pregnancy and paediatric cholestatic disorders (Beuers, Kremer et al. 2014, Kremer, Bolier et al. 2014, Kremer, Namer et al. 2015), but not for other forms of systemic pruritus (Kremer, Dijk et al.). Rifampicin significantly reduced itch intensity and ATX activity in pruritic patients. The beneficial antipruritic action of rifampicin may be explained partly by pregnane X receptor (PXR)-dependent transcription inhibition of ATX expression (Kremer, Dijk et al.). Successful treatment with  $\mu$ -receptor opioid antagonists such as nalmefene and naltrexone supports the hypothesis that opioid receptors and a high opioid tone influences ChP (Bergasa, Schmitt et al. 1998).

#### 4.1.4 Pruritus in metabolic and endocrine diseases

In endocrine disorders such as hyperthyroidism and diabetes mellitus, less than 10% of patients report pruritus (Neilly, Martin et al. 1986, Jabbour 2003). In patients with hypothyroidism, pruritus is most probably driven by xerosis of the skin. Patients with primary hyperparathyroidism do complain of itch in a substantial number of cases (Caravati, Richardson et al. 1969). The pathophysiology of pruritus in primary hyperparathyroidism is not known. These patients often experience a lack of vitamin D and minerals (e.g. zinc etc.), which probably contributes to CP. Iron deficiency may be associated with CP (Adams 1989). The mechanism for this is unknown. Iron overload as in haemochromatosis may lead to CP (Nestler 1983, Hamilton and Gould 1985). CP in metabolic and endocrine disease frequently occurs as generalised pruritus, but localised forms such as genital CP may occur, e.g. in diabetes mellitus (Neilly, Martin et al. 1986, Wahid and Kanjee 1998). The clinical picture is not specific, frequently accompanied by dry skin and sometimes showing secondary scratch lesions (IFSI III) (Weisshaar and Dalgard 2009).

#### 4.1.5 Pruritus in malignancy

Several malignant disorders including tumours, bone marrow diseases, myeloproliferative and lymphoproliferative disorders may be accompanied by pruritus. The term “paraneoplastic pruritus” is used to describe pruritus in patients with cancer (Weisshaar, Weiss et al. 2015). The true frequency of this symptom in malignant disease is unclear and epidemiological data in this field are limited. One study in a cohort of cancer patients showed that 5.9% suffer from generalised itch (Kilic, Gul et al. 2007). Gastrointestinal tumours and haematological malignancies were among the tumours that most commonly cause pruritus (Kilic, Gul et al. 2007). Most of the patients affected do not exhibit specific dermatoses, but unaffected skin or non-specific eruptions with and without papules and excoriations. In general, the prevalence of pruritus in haematological malignancies is higher compared to non-haematological malignancies; it is estimated to be around 30% in Hodgkin lymphoma, around 15%–50% in non-Hodgkin lymphoma and around 15%–50% in polycythemia vera (PV) (Weisshaar, Weiss et al. 2015, Tefferi, Vannucchi et al. 2018). The mechanisms of pruritus in malignancy are still not understood. Several mediators and mechanisms have been discussed in the literature such as toxic products generated by the tumour itself, allergic reactions

to compounds released and a direct affect on the brain or nerves (in brain tumours), the latter being referred to as neuropathic pruritus (Bernhard 1994, Zylicz, Twycross et al. 2004). Recently, interleukin-31 (IL-31), a Th-2 cytokine, was found to be highly associated with itch in lymphoma and highly expressed in malignant T-cells (Singer, Shin et al. 2013). In PV, more than 50% of patients suffer from pruritus (Egli, Wieczorek et al. 1988, Diehn and Tefferi 2001, Tefferi, Vannucchi et al. 2018). Aquagenic pruritus with pinching sensations after contact with water is a characteristic but not necessary feature. It has been suggested that high levels of histamine released by the augmented numbers of basophilic granulocytes might trigger the itch (Gilbert, Warner et al. 1966). For PV this seems to be most pronounced in patients showing the JAK2 617V mutation (Siegel, Tauschert et al. 2013, Tefferi, Vannucchi et al. 2018).

Pruritus in Hodgkin's disease often starts on the legs and is most severe at night, but generalised pruritus soon ensues. Several factors such as secretion of leukopeptidases and bradykinin, histamine release and high IgE levels with cutaneous depositions may contribute to pruritus in lymphoma (Krajnik and Zylicz 2001). Patients with carcinoid syndrome may experience pruritus in addition to flushing, diarrhoea and cardiac symptoms (Brunner 1995).

A recent population-based cohort study in 8,744 patients with CP showed that CP without concomitant skin changes is a risk factor for undiagnosed haematological and bile-duct malignancy (Fett, Haynes et al. 2014). A nationwide Danish cohort study based on registry data showed a 1-year absolute cancer risk of 1.63%, and a 13% higher than expected number of both haematological and various solid cancers among patients with pruritus was found. This related in particular to haematological cancers, above all Hodgkin lymphoma (Johannesdottir, Farkas et al. 2014); however, the study was unable to differentiate between acute and chronic itch.

#### 4.1.6 Pruritus in infectious diseases

Acute or chronic pruritus may occur with skin infections and infestations, among which scabies is the most prominent example (Serling, Leslie et al. 2011). Viral infections such as herpes simplex, herpes zoster and varicella can present with acute pruritus. CP may occur in 4% of herpes zoster patients, which is termed post-herpetic itch (Weisshaar and Dalgard 2009).

Some generalised infections are accompanied by pruritus. Above all, patients infected with human immunodeficiency virus (HIV) may develop CP, which can be the initial presentation of HIV infection. The true prevalence is not known but could be as high as 45% according to cross-sectional study (Kaushik, Cerci et al. 2014). In a significant number of HIV patients itching has no detectable cutaneous or systemic cause; however, HIV patients are prone to develop pruritic papular eruption (PPE), a major cause of CP in African HIV patients (Weisshaar, Apfelbacher et al. 2006, Weisshaar and Dalgard 2009). There is evidence for a high association between prurigo and HIV infection, but regional variations need to be considered (Weisshaar, Apfelbacher et al. 2006).

Whether toxocariasis infections lead to pruritus in a substantial number of patients remains to be confirmed (Afifi, Aubin et al. 2004). Pruritus has been reported in up to 15% of patients with chronic hepatitis C virus (HCV) infection and may be a presenting symptom (Maticic, Poljak et al. 2008).

#### 4.1.7 Pruritus in neurological diseases

Space occupying lesions (tumours, abscesses, haemorrhage) of the nervous system and degenerative neurological diseases, e.g. multiple sclerosis, are rare causes of neuropathic pruritus with variable clinical presentation (Adreev and Petkov 1975, Canavero, Bonicalzi et al. 1997, Matsuura, Kimura et al. 2015, Misery 2016). Pruritus due to these neurological disorders may be the presenting symptom prior to diagnosis and could be transient, continuous or paroxysmal in nature (Wolking, Lerche et al. 2013). Entrapment syndromes of specific peripheral nerves such as notalgia paraesthetica, brachioradial pruritus, cheiralgia paraesthetica and meralgia paraesthetica present with pruritus localised to a specific anatomical area (Wallengren 1998, Savk and Savk 2005, Veien and Laurberg 2011, Mirzoyev and Davis 2013, Savk 2016). A typical accompanying clinical finding is the presence of various paraesthetic sensations, including a feeling of electrical current, prickling, tingling, burning and numbness. A recently recognised clinical phenomenon is generalised pruritus triggered by a localised neurological disorder, e.g. brachioradial pruritus (Kwatra, Stander et al. 2013, Zeidler and Ständer 2014). In a broader perspective, neuropathy of small cutaneous nerve fibres in dermatological disorders such as keloids, burns and post-zoster pruritus may also be classified under pruritus in neurological diseases (Lee, Yosipovitch et al. 2004, Goutos 2013, Dhand and Aminoff 2014, Mittal,

Srivastava et al. 2016). Analogously, pruritus in several systemic diseases associated with small fibre neuropathy is similarly included, the list being led by diabetes (Brenaut, Marcorelles et al. 2015).

#### 4.1.8 Pruritus in psychiatric diseases

It is estimated that at least 32% of psychiatric patients on a psychiatric ward report itch (Mazeh, Melamed et al. 2008). A large population survey showed that adults with depression are twice as likely to experience itch (Dalgard, Lien et al. 2007) and that the severity of itch increases with symptoms of depression among adolescents (Halvorsen, Dalgard et al. 2009). The pathophysiological background seems to correlate with production and interaction of neuropeptides such as serotonin (Zhao, Huo et al. 2013). Individuals with anxiety tend to itch over time and this has implications for the therapeutic approach (Evers, Schut et al. 2016). Symptoms of obsessive compulsive disorder can manifest with CP, as seen in patients with skin picking (Craig-Muller and Reichenberg 2015, Tomas-Aragones, Consoli et al. 2016). "Scalp itch" is often a symptom of depression or a precursor to psychosis. CP can be a symptom in psychotic patients, manifesting as delusional parasitosis, a rare condition that is challenging to treat both for dermatologists and for psychiatrists (Lepping, Huber et al. 2015). Overall, the psychiatric population is little studied with regard to skin symptoms, but it is now established that psychiatric morbidity contributes to the pathophysiology of CP in the absence of skin disease (Pereira, Kremer et al. 2016).

#### 4.1.9 Drug-induced chronic pruritus

Drug-induced pruritus without visible skin lesions accounts for approximately 5% of adverse cutaneous reactions. Almost any drug may induce pruritus by various pathomechanisms (Table 2) (Reich, Stander et al. 2009). Some may cause urticarial or morbilliform rashes presenting with acute pruritus. Furthermore, drug-induced hepatotoxicity or cholestasis, as well as drugs that cause xerosis, photoallergy or phototoxicity may produce CP on normal skin (Kaplan 1984). Increased release of pruritogens (histamine, serotonin, neuropeptides), neurological alterations and neuronal deposition in the skin have also been suggested, but the pathogenesis of drug-induced itch is not fully understood (Ebata 2016). Hydroxyethyl starch (HES), a compound used for fluid restoration, can induce generalised or localised CP in 12%–42% of treated patients (Metze,

Reimann et al. 1997). Duration depends on the cumulative dose, usually persisting for an average of 15 months (after HES deposits in the tissues have been metabolised). In approximately two-thirds of HES-induced pruritus it is generalised and presents without any skin lesions (Reich, Stander et al. 2009, Weisshaar and Dalgard 2009).

## **4.2 Specific patient populations**

### **4.2.1 Chronic pruritus in the elderly**

Only a small number of studies have investigated pruritus in the elderly. They are characterised by selection bias and differing endpoints (pruritic skin disease or itch). An American study of cutaneous complaints in the elderly identified pruritus as the most frequent, accounting for 29% of all complaints (Beauregard and Gilchrest 1987). A Turkish study in 4,099 elderly patients found that pruritus was the most common skin symptom, affecting 11.5% of patients. Women were more frequently affected (12.0%) than men (11.2%). Patients older than 85 years showed the highest prevalence (19.5%) and pruritus was present more frequently in winter months (12.8%) (Yalcin, Tamer et al. 2006). In a Thai study, pruritic diseases were the most common skin complaint (41%) among the elderly, while xerosis was identified as the most frequent ailment (38.9%) in a total of 149 elderly patients (Thaipisuttikul 1998). The exact mechanisms of CP in the elderly are unknown. Pathophysiological changes of the aged skin, decreased function of the stratum corneum, xerosis cutis, co-morbidities and polypharmacy may all contribute to its aetiology (Sommer, Hensen et al. 2007).

### **4.2.2 Chronic pruritus in pregnancy**

There are no epidemiological studies assessing the prevalence of CP in pregnancy. Pruritus is the leading dermatological symptom in pregnancy, estimated to occur in about 18% of pregnancies (Weisshaar, Diepgen et al. 2005). It can present as specific dermatoses of pregnancy [polymorphic eruption of pregnancy (PEP), pemphigoid gestationis (PG), intrahepatic cholestasis of pregnancy (ICP), atopic eruption of pregnancy (AEP)], but may also occur in other dermatoses coinciding by chance with pregnancy or in pre-existing dermatoses (Holmes 1988, Weisshaar, Diepgen et al. 2005, Ambros-Rudolph, Mullegger et al. 2006, Girling 2006). Indeed, one of every five consultations for pruritus in

pregnancy is not related to the specific dermatosis of pregnancy (Roger, Vaillant et al. 1994).

PEP is one of the most common gestational dermatoses, affecting around one in 160 pregnancies. While PG, PEP and ICP characteristically present in late pregnancy, AEP starts before the third trimester in 75% of cases (Ambros-Rudolph, Mullegger et al. 2006, Weisshaar and Dalgard 2009). ICP is characterised by severe pruritus without any primary skin lesions; however, secondary skin lesions occur due to scratching. It is more prevalent among native Indians in Chile (27.6%) and Bolivia (13.8%) depending on ethnic predisposition and dietary factors (Reyes, Gonzalez et al. 1978, Reyes, Taboada et al. 1979). ICP has decreased in both countries, e.g. to 14% in Chile. ICP is more common in women of advanced maternal age, multiple gestations, a personal history of cholestasis on oral contraceptives and during winter months. Scandinavian and Baltic countries are also more affected (1%–2%). In Western Europe and North America ICP is observed in 0.4%–1% of pregnancies (Reyes, Gonzalez et al. 1978, Reyes, Taboada et al. 1979, Clark, Dwarakanath et al. 1999). PEP is one the most common gestational dermatoses, affecting about one in 160 pregnancies. While PG, PEP and ICP characteristically present in late pregnancy, AEP starts before the third trimester in 75% of cases (Ambros-Rudolph, Mullegger et al. 2006, Weisshaar and Dalgard 2009). ICP is characterised by severe pruritus without any primary skin lesions, but secondary skin lesions occur due to scratching. It is a hormonally triggered, reversible cholestasis occurring in late pregnancy (late second or third trimester) in genetically predisposed women. The prevalence is around 1%, but varies: it is higher in Scandinavia, South America and South Africa (Saverall, Sand et al. 2015). The aetiopathogenesis is multifactorial and involves genetic, hormonal and environmental factors such as seasonal variability and dietary factors (Ozkan, Ceylan et al. 2015).

#### 4.2.3 Chronic pruritus in children

There are no epidemiological studies assessing the prevalence of CP in children (Weisshaar, Diepgen et al. 2005, Weisshaar and Dalgard 2009). The spectrum of differential diagnosis of CP in children is wide (Weisshaar, Diepgen et al. 2005, Metz, Wahn et al. 2013), but is dominated by skin diseases, in particular AD. The cumulative prevalence of AD is between 5% and 22% in developed countries. The German Atopic Dermatitis Intervention Study (GADIS) showed a significant



correlation between the intensity and severity of pruritus in AD and sleeplessness (Staab, Diepgen et al. 2006, Weisshaar, Diepgen et al. 2008). Chronic spontaneous urticaria (CSU) is a source of pruritus in approximately 3% of children (Gaig, Olona et al. 2004), for which a complete characterization of the disease is needed.

A Norwegian cross-sectional questionnaire-based population study in adolescents revealed a pruritus prevalence of 8.8%. Pruritus was associated with mental distress, gender, sociodemographic factors, asthma, rhinoconjunctivitis and eczema (Halvorsen, Dalgard et al. 2009). Itching of mild to moderate severity may occur in acne (Lim, Chan et al. 2008, Reich, Trybucka et al. 2008).

If children are aged > 6 years, the visual analogue scale (VAS), numerical rating scale (NRS) or verbal rating scale can be employed (Wahlgren 2005). In order to accurately assess the impact of CP in a child's life, some recommended scales include Skindex-16, Skindex-Teen, infant's dermatology life quality index (Lewis-Jones 2001), children's dermatology life quality index (Lewis-Jones and Finlay 1995) and ItchyQoL (Desai, Poindexter et al. 2008). Instruments that measure the effect of the families' quality of life include the dermatitis family impact questionnaire (Lawson, Lewis-Jones et al. 1998). The course of advanced learning for the management of itch (CALM-IT) task force recommend a multidisciplinary and multidimensional approach for children CP (Metz, Wahn et al. 2013).

It must be assumed that systemic causes of CP in children are mostly based on genetic diseases or systemic diseases, e.g. biliary atresia or hypoplasia, familial hyperbilirubinemia syndromes, polycystic kidney disease or CKD (Weisshaar and Dalgard 2009, Wojtowicz-Prus, Kilis-Pstrusinska et al. 2016). Drug-induced pruritus without any specific skin symptoms appears to be rare in children (Weisshaar and Dalgard 2009). Common medications associated with CP in adults play a minor role in children due to limited use at that age.

## **5 Diagnostic management**

### **5.1 Patient history and clinical examination**

Patient history and clinical examination are key to clarifying the aetiology of pruritus, which in turn allows adequate treatment. A number of typical features in the patient history may be helpful and sometimes even diagnostic to identifying the

cause of pruritus, e.g. duration, localisation, time course of pruritus and trigger factors, as well as a detailed personal and family history. To obtain this information from the patient, it is helpful to go through their history with a patient history-based algorithm (Fig. 1). The following questions can help to compile a patient history:

1. Duration and onset of itch (“When did itch start?”) enables a differentiation between acute and CP (more or less than 6 weeks) (Ständer, Weisshaar et al. 2007).
2. Localisation of pruritus (“Where does it itch?”) makes it possible to distinguish localised pruritus from generalized pruritus.

Localized pruritus is usually caused by itchy dermatosis, when it occurs at localisations where inflamed skin is already present. Localised itch on primarily non-inflamed skin is suggestive for neurological disease, especially when itch appears in an asymmetrical pattern (Oaklander 2011, Oaklander 2012, Stumpf and Ständer 2013, Cohen, Andrews et al. 2014, Brenaut, Marcorelles et al. 2015): unilateral localized pruritus on the back is typical for notalgia paraesthetica, whereas itch on lateral aspects of the arms (especially the forearms) is characteristic for brachioradial pruritus. Both diseases have a neuropathic origin (Savk, Savk et al. 2000, Cohen, Masalha et al. 2003, Savk and Savk 2005). Pruritus may occur in internal diseases, where it can occur in typical localisations, e.g. on the back and legs in CKD-associated pruritus (Ponticelli and Bencini 1995, Hayani, Weiss et al. 2016) and on the palms and soles in cholestatic pruritus. Localised vulvar pruritus can be a symptom of iron deficiency (Stäubli 1981).

Generalised pruritus can be caused by itchy dermatosis even if the inflamed skin does not show generalised spread, e.g. in patients with psoriasis (Yosipovitch, Goon et al. 2000). However, generalised pruritus on primarily normal skin is highly suggestive for not only internal but also neuropathic or psychiatric diseases (Polat, Oztas et al. 2008) or use of a drug that causes CP. Interestingly, in one study, whole-body pruritus was found more frequently in patients with dermatosis than in pruritus due to systemic disease (Weisshaar, Apfelbacher et al. 2006).

3. Intermittent pruritus can be distinguished from constant itch by asking “When does it itch?”. Intermittent pruritus can be a symptom of spontaneous urticaria. In patients with factitial urticaria, pruritus occurs intermittently, typically starting

as localised itch and generalising with scratching. Constant pruritus is typical for internal diseases, e.g. renal or liver diseases or pruritus in patients with malignant lymphoma.

4. The time course of pruritus (“When is itch at its maximum/minimum?”) can be indicative for a number of diseases: nocturnal generalised pruritus in association with chills, fatigue and B symptoms (weight loss, fever and nocturnal sweating) is suggestive of malignancy such as Hodgkin’s disease. Seasonal pruritus during wintertime (“winter pruritus”) is found in exsiccation eczema in the elderly.
5. Identification of pre-existing skin diseases in the patient history is crucial, especially if pruritus on primarily inflamed skin is assumed. In such cases, a history of AD, psoriasis or lichen planus is suggestive that pruritus has occurred due to an exacerbation of the known disease. An atopic background should always be verified or excluded. It is not uncommon for an atopic disposition to be the only explanation for the onset of pruritus in patients with PUO. However, the most important question to classify pruritus regards skin condition at the time of initial onset of pruritus (“How did the skin look when itch first appeared?”): if pruritus first appeared on primarily diseased (inflamed) skin, pruritic dermatosis—which needs to be diagnosed—is causative. If pruritus appeared on normal looking skin [“pruritus on primarily non-diseased (non-inflamed) skin”], one should consider a systemic, neuropathic or psychiatric disease, drug side effects, pregnancy or dermatosis without visible skin changes (Ständer, Weisshaar et al. 2007).
6. History of pruritus (“How did pruritus or the skin develop over time?”) shows the dynamic of the disease course. Trigger factors and the relationship between pruritus and specific activities can be important: pruritus appearing during physical activity can be caused by AD, cholinergic pruritus and cholinergic urticaria. Pruritus provoked by skin cooling after emerging from a warm shower/bath can be a sign of aquagenic pruritus, polycythaemia vera or xerosis cutis.
7. Intensity and quality of itch (burning, painful, stinging, prickling) are best quantified with special tools that have been developed for the assessment of pruritus. For intensity, validated categorical or continuous monodimensional scales, such as the NRS or VAS, are most commonly used. The quality of

pruritus is assessed in a descriptive way by use of itch questionnaires. A validated questionnaire for quality of life assessment is the ItchyQol (Krause, Kessler et al. 2013).

8. Knowledge of pre-existing internal diseases is of importance when pruritus on primarily non-inflamed skin is assumed. In a patient with chronic renal failure or cholestatic liver disease, the primary disease will initially be suspected to cause itch. Unfortunately, there are no defined laboratory cut-off values (e.g. blood creatinine levels) that are indicative for the causative role of an internal disease.
9. A complete history includes documentation of medication use and change of medication in the preceding 12 months prior to the onset of pruritus. Drugs that typically provoke pruritus include opioids, retinoids, antibiotics and new drugs for cancer therapy, especially epidermal growth factor receptor (EGFR) and vascular endothelial growth factor receptor (VEGFR) inhibitors, as well as tyrosine kinase inhibitors. In patients with a history of previous surgery and infusion treatments, hydroxyethyl starch (HES) should be considered as a possible cause.
10. Family history is indicative of familial skin diseases or internal disorders that are accompanied by itch. Finally, the personal environment may be instructive: if multiple family members are affected by new-onset of pruritus, scabies or other parasites should be considered.

Clinical examination of the patient should always include a thorough inspection of the entire skin including scalp, nails, oral cavity and anogenital region. While examining skin lesions, the distinction between primary and secondary skin lesions is of the utmost importance, since this allows a distinction between the three clinical presentations of pruritus as proposed by the IFSI classification (Ständer, Weisshaar et al. 2007).

If primary skin lesions such as macules/erythema, vesicles, papulo-vesicles, blisters, pustules or wheals are observable and, according to the patient history, have been present since the onset of itch, pruritus on primarily diseased (inflamed) skin can be diagnosed. Further investigations can be performed to determine the underlying dermatosis, including skin biopsy, microbiological investigations and, in certain cases, laboratory testing (e.g. IgE, indirect immunofluorescence).

Secondary skin lesions encompass excoriations, ulcerations, necrosis, crusts, papules, nodules, lichenification, atrophy and scars, as well as hyper- and hypopigmentation of the skin. In patients with CP these lesions are most likely caused by scratching. If a patient with CP reports that no skin lesions were visible at onset, pruritus on primarily non-diseased (non-inflamed) skin can be diagnosed. An internal disease, medications, pregnancy or specific skin diseases could be causative. Laboratory and radiological investigations, adapted to the patient history and pre-existing diseases, are mandatory to obtain a final diagnosis.

If a patient presents with extensive scratch lesions with a duration of many months or years (e.g. CPG, CPGN), pruritus with chronic secondary scratch lesions is diagnosed. The underlying cause may be a systemic, neurological, psychiatric or dermatological disease. Skin biopsy, laboratory and radiological investigations, as well as procedures suited to the patient's history and pre-existing diseases will yield a final diagnosis.

In addition to examining the entire integument, a general physical examination should be performed in all patients with unclear pruritus, including palpation of abdominal organs and lymph nodes, and a rectal examination.

**Expert recommendation:** We recommend taking a detailed history of any patient with chronic pruritus. This should include general characteristics of pruritus (e.g. duration, time course, localisation, intensity and quality), knowledge of the personal history, including precise information on medication and family history. We recommend a complete dermatological examination.

## 5.2 Diagnostic algorithm and diagnostics

Laboratory screening, clinical and technical approaches and investigations are summarised in Tables 3 and 4. All this helps to follow a diagnostic algorithm (Fig. 1).

## 6 Therapy

### 6.1 Therapy: general principles including emollients

It is important to establish an individual antipruritic therapy regimen that takes into account the age of the patient, pre-existing diseases, medications as well as the quality and intensity of CP. Elderly patients, pregnant women and children need special attention (see Sects. 6.6.1, 6.6.2 and 6.6.3). As the care of patients with

CP often extends over a long period, with initial uncertainty about the origin of the pruritus, frustration regarding the failure of past therapies and general psychological stress frequently occurs. Taking a careful history on the occurrence and characteristics of pruritus is very important (see Sect. 5.1). The diagnostic procedures and therapy should be discussed with the patient in order to achieve the best possible concordance and compliance.

As a first step, the patient should be informed about general pruritus-relieving measures (Table 5). These include simple and helpful tips such as keeping room temperatures low and applying moisturisers to improve skin barrier and reduce itching. Although many patients report that cold showers reduce itch, no scientific studies have been performed to confirm this observation. On the other hand, brief hot showers have shown itch-relieving effects in experimental studies applying heat to chronic pruritus and atopic skin (Yosipovitch, Duque et al. 2007, Pfab, Valet et al. 2010). Also, lukewarm baths with colloidal oatmeal may restore skin barrier and sooth pruritus (Lisante, Nuñez et al. 2017). Moisturisers with water and liquid paraffin base are used in soothing creams and emulsions. Several active ingredients are used in emollients suitable for dry skin. The effects of urea (5%–10%) and glycerol (20%) on pruritus are the best studied (Swanbeck and Rajka 1970, Breternitz, Kowatzki et al. 2008). Propylene glycol (20%) and lactic acid (1.5%–5%) may also contribute to hydration of the skin and to a reduction in pruritus (Lindh and Bradley 2015). In addition, propylene glycol and lactic acid have antimicrobial properties, making preservatives redundant. Another antipruritic agent with antimicrobial properties is potassium permanganate, which can be used as an active ingredient in baths.

Emollients containing N-palmitoylethanolamine (PEA) (0.3%), an endogenous lipid, have been shown to significantly improve skin barrier function (Yuan, Wang et al. 2014) and weak to moderate antipruritic and analgesic effects in experimentally induced pain, pruritus and erythema by topical application (Dvorak, Watkinson et al. 2003, Rukwied, Watkinson et al. 2003). In (non-vehicle controlled) clinical trials and case series, it proved to have antipruritic effects in CPG, AD, CKD-associated pruritus and PUO (Szepietowski, Szepietowski et al. 2005, Ständer, Reinhardt et al. 2006, Eberlein, Eicke et al. 2008), as well as analgesic effects in postherpetic neuralgia (Phan, Siepmann et al. 2010). In a monocentric, double-blind RCT of 60 patients with AD it was shown that the preservation and

loss of moisture (measured by transepidermal water loss) were greatly improved with a PEA containing cream compared to the vehicle (Yuan, Wang et al. 2014); however, a vehicle-controlled study with 100 subjects did not show any significant difference between the lotion with and without PEA (Visse, Blome et al. 2017). Thus a PEA-containing topical can be considered an emollient therapy. Allergenic compounds (e.g. fragrances or preservatives) and irritant substances (e.g. surfactants) in emollients should be avoided.

Prior to further symptomatic therapy, the patient should undergo a careful diagnostic evaluation, as well as treatment for any underlying disease (Fig. 1, Tables 3 and 4). Pharmacologic interventions for specific pruritic diseases, e. g. AD and urticaria, should be performed according to the current guideline of the specific disease and the field's Cochrane Group (Zuberbier, Bindselev-Jensen et al. 2006, EASL 2009, Zuberbier, Aberer et al. 2014, Wollenberg, Oranje et al. 2016, Salavastru, Chosidow et al. 2017, Wollenberg, Barbarot et al. 2018, Wollenberg, Barbarot et al. 2018, Zuberbier, Aberer et al. 2018).

If pruritus continues to persist, consecutive or combined step-by-step symptomatic treatment is necessary (Table 11). Before considering systemic treatment, patient adherence to topical treatment, including skin care, needs to be ensured (Simon and Bieber 2014). Severe generalised CP often requires multiple treatment approaches, which may be administered alone or in different combinations and sometimes repeated. Some therapies are not approved for CP and can only be prescribed “off-label”, which requires separate informed consent.

**Expert recommendation:** We recommend the use of moisturisers and emollients depending on the status of the skin.

## **6.2 Causative therapy and aetiology-specific treatment**

CP can be addressed by treating the underlying disease, e.g. specific treatments for underlying dermatoses, avoidance of contact allergens, discontinuation of implicated drugs, specific internal, neurological and psychiatric therapies, surgical treatment of an underlying tumour or transplantation of organs. Normally, there is sudden relief of pruritus when the underlying disease improves, e.g. when Hodgkin's disease responds to chemotherapy or when a patient with PBC has received a transplant. For some underlying diseases, specific treatments have proven to be successful in relieving pruritus, even if the underlying disease is not

treated. Aetiology-specific treatments act on a known or hypothetically assumed pathogenesis of pruritus in underlying diseases. Evidence of efficacy can be found in controlled studies for only a few of these treatments. Treatments for CP in specific diseases are presented in Tables 7–11. When deciding the choice of treatment, consideration should be given to the level of evidence, side-effects, practicability, costs, availability of a treatment and individual factors such as patient age.

## 6.3 Topical therapy

### 6.3.1 Local anaesthetics

Local anaesthetics (LA) are a heterogeneous group of compounds, e.g. benzocaine, lidocaine and polidocanol. They act via different groups of skin receptors, interfering with peripheral neural transmission of pruritus. Topical LA are widely used for the symptomatic treatment of localised forms of CP, such as neuropathic pruritus, CKD-associated pruritus, post-burn pruritus and paraneoplastic pruritus, as well as in the palliative care setting (Kopecky, Jacobson et al. 2001).

In experimental studies, LA exhibited only limited antipruritic effects in both histamine- and cowhage-induced pruritus, with short-term duration (10 min) after topical application (Weisshaar, Forster et al. 1997, Bauer, Schwameis et al. 2015). Successful use in the treatment of localised forms of pruritus such as notalgia paraesthetica has been reported in case series (Layton and Cotterill 1991, Weisshaar, Heyer et al. 1996).

Polidocanol, an anionic surfactant with local anaesthetic properties, selectively reduces cowhage-induced pruritus via PAR-2 inhibition (Hawro, Fluhr et al. 2014). It is commonly used in different galenic formulations, alone (polidocanol 2%–10%) or in combination with other active substances (urea) to treat larger skin areas, i.e. atopic skin.

Topical 1% pramoxine hydrochloride has been shown to ameliorate CKD-associated pruritus in a double-blind, placebo-controlled study and can be used to treat larger skin areas, also in combination with other antipruritic compounds (lactic acid, hydrocortisone) (Young, Patel et al. 2009).



Ethyl chloride spray, a topical cooling and anaesthetic agent, reportedly reduces histamine-induced itch in experimental studies and finds limited application in localised pruritus secondary to allergy skin testing (Gal-Oz, Rogowski et al. 2010).

**Expert recommendation:** We suggest the application of topical anaesthetics for localised pruritus including polidocanol for selected cases of generalised pruritus.

### 6.3.2 Zinc, menthol and camphor

Although zinc oxide has been used in dermatology for over 100 years due to its anti-inflammatory, antiseptic and antipruritic properties and its safety, there is only scarce literature on its effects. Prescriptions of zinc are frequent, with concentrations varying from 10%–50% in creams, liniments, lotions, ointments and pastes that are useful in the treatment of pruritus, especially localised forms of pruritus, in children as well as in adults (Welsh 1955). Calamine, which is often found in cooling liniments, contains 98% zinc oxide (Welsh 1955). In an experimental study zinc oxide was shown to be as effective as moderate potency corticosteroid in suppressing contact dermatitis (Wallengren 2011).

Menthol is an alcohol obtained from mint oils, or prepared synthetically. Applied to the skin and mucous membranes, it causes a sensation of coldness, followed by an analgesic effect (Welsh 1955). Menthol is used in dusting powders, liniments, lotions and ointments in concentrations from 1% to 10% (Welsh 1955). It has been shown to have a cooling effect for up to 70 min and to act as a counter-irritant (Yosipovitch, Szolar et al. 1996). Menthol binds to the TRPM8 receptor (Green and Schoen 2007), which belongs to the same TRP family of excitatory ion channels as TRPV1, the capsaicin receptor. These two receptors have been shown to occasionally co-exist in the same primary afferent neurons and promote thermo-sensations at a wide range of temperatures, 8–28°C and >42°C, respectively (Green and Schoen 2007). First studies showed that topicals containing the TRPM8 agonist combination or menthoxypropanediol ameliorate CP (Ständer, Augustin et al. 2017, Misery, Santerre et al. 2018).

Camphor, an essential oil-containing terpene, is soluble in alcohol (Welsh 1955). Applied to the skin, it causes a sensation of warmth followed by a mild degree of anaesthesia (Welsh 1955). Camphor has been used in dermatology for decades in liniments, lotions and ointments at concentrations ranging from 2% to 20%. It has been shown to specifically activate another constituent of the TRP ion channel family, namely TRPV3 (Macpherson, Hwang et al. 2006). Camphor was recently

demonstrated to activate the capsaicin receptor, TRPV1, while menthol also activates the camphor receptor, TRPV3. These findings illustrate the complexity of sensory perception and explain the efficacy of ointments containing both menthol and camphor (Welsh 1955).

**Expert recommendation:** We recommend topical application of menthol and its derivatives. We suggest topical application of camphor or zinc.

### 6.3.3 Capsaicin

Capsaicin (trans-8-methyl-N-vanillyl-6-nonenamide) is the pungent agent of chilli peppers and is used as a pain-relieving medication (Szolcsanyi 2004). Topical application of capsaicin activates sensory C-fibres to release neurotransmitters that induce dose-dependent erythema and burning. After repeated applications of capsaicin, the burning fades due to tachyphylaxis and retraction of epidermal nerve fibres (Szolcsanyi 2004). However, pruritus recurs some weeks following discontinuation of therapy, indicating no permanent degeneration of the nerve fibres (Wallengren and Hakanson 1992).

The greater the initial dose of capsaicin and the more frequent the applications, the sooner desensitization will appear and pruritus will disappear. The burning sensation accompanying topical treatment may be reduced by lidocaine or cooling of the skin (Knolle, Zadrazil et al. 2013, Misery, Erfan et al. 2015, Zeidler, Lüling et al. 2015). Unusual adverse effects include cough or sneezing due to inhalation of capsaicin from the skin or from the jar, as well as its effect on sensory nerve fibres in the mucous membranes (Szolcsanyi 2004). A lower concentration of capsaicin and less frequent applications will induce tachyphylaxis later, but may ensure better compliance. The concentration of capsaicin varies in different studies, but 0.025% capsaicin is well tolerated by most patients. If capsaicin is not available in this concentration as a standard drug, it can be produced using a lipophilic vehicle. Capsaicin is also readily soluble in alcohol (0.025% capsaicin in spir dil) suitable to treat burning scalp. A weaker concentration of 0.006% capsaicin is recommended for intertriginous skin, e.g. pruritus ani (Lysy, Sistier-Ittah et al. 2003). High dose capsaicin treatment (8% patch) for neuropathic pruritus induced CP relief for up to 12 weeks and longer (Wagner, Roth-Daniek et al. 2012).

Topical capsaicin's effects have been confirmed in controlled clinical trials for different pain syndromes and neuropathy, as well as notalgia paraesthetica (Wallengren and Klinker 1995), brachioradial pruritus (Wallengren 1998), pruritic

psoriasis (Bernstein, Parish et al. 1986, Ellis, Berberian et al. 1993) and haemodialysis-related pruritus (Breneman, Cardone et al. 1992, Tarng, Cho et al. 1996). Case reports and case series described effects in hydroxyethyl starch-induced pruritus (Szeimies, Stolz et al. 1994, Reimann, Luger et al. 2000), prurigo nodularis (Hoogenberg, Tupker et al. 1992, Tupker, Coenraads et al. 1992, Reimann, Luger et al. 2000, Ständer, Luger et al. 2001), lichen simplex (Tupker, Coenraads et al. 1992, Reimann, Luger et al. 2000), nummular eczema (Reimann, Luger et al. 2000), aquagenic pruritus (Lotti, Teofoli et al. 1994) and psoralen and ultraviolet A (PUVA)-associated pruritus (Kirby and Rogers 1997). High-concentration topical capsaicin for the treatment of postherpetic neuralgia and HIV neuropathy have been evaluated in a Cochrane review (Derry, Sven-Rice et al. 2013).

**Expert recommendation:** We suggest topical capsaicin for localized forms of CP.

#### 6.3.4 Topical glucocorticosteroids

Topical glucocorticosteroids are the first line therapy for inflammatory dermatoses and the antipruritic effect they display has been attributed to an indirect consequence of their anti-inflammatory properties. Thus they are not currently recommended for the treatment of pruritus in the absence of a skin disease. Once- or twice-daily application of a medium or high potency glucocorticosteroid to the trunk and extremities or a low potency preparation on the face or intertriginous areas for approximately 1–3 weeks is recommended in the case of pruritic dermatoses (Elmariah and Lerner 2011). Prolonged use and application to large areas is to be avoided. Children, pregnant women and elderly patients are especially susceptible to the adverse effects of glucocorticosteroids and should be closely monitored (Patel and Yosipovitch 2010, Chi, Kirtschig et al. 2017).

Some recent data hint at the possibility of an alternative mode of antipruritic action of glucocorticosteroids. Pruritus experimentally induced by histamine was significantly suppressed by topical hydrocortisone when compared to placebo (Zhai, Frisch et al. 2000). In another experimental model itch relief from nickel allergy provided by methylprednisolone aceponate was very rapid and preceded resolution of all other eczema findings, suggesting a direct antipruritic effect of the agent rather than just an indirect anti-inflammatory one (Curto, Carnero et al. 2014).

Some studies suggest that topical corticosteroids such as betamethasone valerate are effective in CNPG (Saraceno, Chiricozzi et al. 2010, Siepmann, Lotts et al. 2013). Intralesional application in single nodules of CPG may be considered but there are no studies verifying the efficacy of this therapy.

**Expert recommendation:** We recommend application of topical glucocorticosteroids in CP associated with inflammatory dermatoses and CPG. We recommend against topical glucocorticosteroids in CP on non-inflamed skin. We recommend against long-term treatment with topical glucocorticosteroids.

### 6.3.5 Tacrolimus and pimecrolimus

The effects of the topical calcineurin inhibitors (TCIs) tacrolimus and pimecrolimus on pruritus are mediated both through their immunological and their neuronal properties (Ständer and Luger 2003). Paradoxically, while they can induce transient pruritus at the beginning of treatment, in the medium-term they may provide an alternative treatment for many causes of pruritus. An initial burning sensation upon application, which may be due to activation of TRPV1, can be a biomarker of antipruritic effect on individual patients with CP (Leslie, Greaves et al. 2015). TCIs are highly effective against pruritus in AD, and do not have the atrophying effects of topical corticosteroids on the skin (Fleischer and Boguniewicz 2010, Wollenberg, Oranje et al. 2016). Furthermore, 0.1% tacrolimus ointment is more effective at reducing symptoms of AD when compared with low-potency corticosteroids, 0.03% tacrolimus and 1% pimecrolimus cream (Cury Martins, Martins et al. 2015). Clinical trials have shown benefit of both pimecrolimus and tacrolimus in seborrhoeic dermatitis, genital lichen sclerosis, intertriginous psoriasis and cutaneous lupus erythematosus and—only for tacrolimus—in resistant pruritus ani (Simpson and Noble 2005, Wollina, Hansel et al. 2006, Kalb, Bagel et al. 2009, Chi, Kirtschig et al. 2011, Kuhn, Gensch et al. 2011, Papp, Papp et al. 2011, Ang-Tiu, Meghrajani et al. 2012, Avgerinou, Papafragkaki et al. 2012, Suys 2012). Both substances can be used to treat localised forms of CP such as genital pruritus (Ständer, Schürmeyer-Horst et al. 2006). In other diseases, the available data are limited to small case series, or individual cases, e.g. hand eczema (pimecrolimus), rosacea (tacrolimus), graft-versus-host disease (tacrolimus), vulval pruritus (tacrolimus) or Netherton's syndrome (tacrolimus, pimecrolimus). Topical tacrolimus has been shown anecdotally to be effective in

pruritus associated with systemic diseases such as PBC (Aguilar-Bernier, Bassas-Vila et al. 2005) and chronic renal insufficiency (Pauli-Magnus, Klumpp et al. 2000, Kuypers, Claes et al. 2004). Despite early reports of efficacy of tacrolimus on CKD-associated pruritus, these observations have not been confirmed in a controlled study and so it is not recommended in these patients, although it may have some benefit in combination with systemic therapies (e.g. nalfurafine) (Duque, Yosipovitch et al. 2005, Ghorbani, Feily et al. 2011, Mettang 2016).

Numerous clinical trials have demonstrated the safety of using TCIs routinely, in children as well as adults (Cury Martins, Martins et al. 2015, Luger, Boguniewicz et al. 2015). The transient burning upon application diminishes after 5–10 days of regular (e.g. twice-daily) application in most cases (Bornhövd, Burgdorf et al. 2001). Some patients may experience flushing upon taking alcohol; however, this can be blocked with acetylsalicylic acid (500 mg) taken in advance of drinking alcohol (Wollenberg, Oranje et al. 2016). Long-term studies are required to assess the risk of lymphoma in both adult and paediatric patients using TCIs; however, this seems to be extremely rare (Siegfried, Jaworski et al. 2013). In the elderly population TCIs are recommended for inflammatory skin diseases and, if effective, can be used indefinitely (Leslie 2016).

**Expert recommendation:** We suggest tacrolimus and pimecrolimus for the treatment of localized forms of CP.

#### 6.3.6 Acetylsalicylic acid

Topical acetylsalicylic acid (acetylsalicylic acid/dichlormethane solution) has been described to have antipruritic effects in occasional patients with lichen simplex and CPG (Yosipovitch, Sugeng et al. 2001, Katagiri 2016). However, this beneficial effect could not be confirmed in experimentally induced itch with histamine (Thomsen, Benfeldt et al. 2002).

**Expert recommendation:** We cannot make a recommendation with respect to topical acetylsalicylic acid for the treatment of CP.

#### 6.3.7 Doxepin

The tricyclic antidepressant doxepin showed antipruritic effects when applied as a 5% cream in double-blind studies for treatment of AD (Drake, Fallon et al. 1994), lichen simplex, nummular dermatitis and contact dermatitis (Drake and Millikan

1995). Topical doxepin therapy is not licensed and not used in any European country except for the UK (Xepin©) (Greenberg 1995, Shelley, Shelley et al. 1996, Bonnel, La Grenade et al. 2003).

#### 6.3.8 Topical mast cell inhibitors

Pruritus in AD responds to topical sodium cromoglycate (Haider 1977), which was confirmed by a placebo-controlled study (Stainer, Matthews et al. 2005). Comparison with vehicle showed that topical sodium cromoglycate (especially 4%) was effective in histamine-induced itch (Vieira Dos Santos, Magerl et al. 2010).

**Expert recommendation:** We suggest against the use of topical mast cell inhibitors for the treatment of CP.

### **6.4 Systemic therapy**

#### 6.4.1 Antihistamines

Antihistamines are the most widely used systemic antipruritic drugs in dermatology (Leslie 2013). Drugs that target the H1 receptor can effectively block the acute itch of cutaneous conditions as urticaria or insect bites, among others (Thurmond, Kazerouni et al. 2015).

First-generation antihistamines, such as chlorpheniramine, clemastine, cyproheptadine, diphenhydramine, hydroxyzine, and promethazine are known to bind not only to H1-receptors, but also to muscarinic,  $\alpha$ -adrenergic, dopamine or serotonin receptors and have a central sedative effect. Hydroxyzine is the most commonly used first-generation antihistamine showing sedative, anxiolytic and antipruritic activities. In adult patients it is recommended as an antipruritic agent at a dosage of 25 mg at night, increasing to 25 mg three to four times a day if necessary. In children under 6 years the effective dose is up to 50 mg/day in divided doses, and 50–100 mg/day in children aged 6–12 years (Leslie 2015). However, the sedative effect of such antihistamines induce impaired sleep, interfering with the REM phase. A prospective cohort study recently suggested that its cumulative long-term use (and other cholinergic drugs) is associated with increased risk of dementia (Gray, Anderson et al. 2015). Increased drowsiness may be problematic in the elderly (Leslie 2016). Due to these side effects, the use of sedative antihistamines is nowadays limited, and the dose modified accordingly, especially in vulnerable populations (Leslie and Grattan 2017).

Second-generation antihistamines such as cetirizine, levocetirizine, loratadine, desloratadine, ebastine, fexofenadine, rupatadine or bilastine have minimal activity on non-histaminic receptors, little sedative effect, and a longer duration of action compared to the first generation (O'Donoghue and Tharp 2005). For the treatment of PUO, loratadine (10 mg), fexofenadine (180 mg) or cetirizine (10 mg) are helpful. Cetirizine may be preferred for its mild sedative properties (Millington, Collins et al. 2018). Oral cetirizine has been shown to be preferable in CP to narrowband (NB) ultraviolet B (UVB) phototherapy, for reasons of cost-effectiveness and time-saving (Gokdemir and Doruk 2011).

In general, the non-sedative H1-receptor antagonists offer an effective reduction of CP in diseases associated with increased mast cell degranulation such as urticaria or mastocytosis (Sharma, Bennett et al. 2014). Rupatadine, a dual inhibitor of histamine H1 and PAF receptors, has been shown to significantly reduce the severity of pruritus in mastocytosis, as well as mosquito bite allergy and urticaria in both adults and children (Mullol, Bousquet et al. 2015). In adult patients with confirmed mosquito-bite allergy, rupatadine 10 mg administered prophylactically has been shown to be effective in reducing subsequent wealing and skin pruritus (Karppinen, Brummer-Korvenkontio et al. 2012). The newest antihistamine, bilastine, is highly selective for the H1 receptor. With properties of rapid onset, prolonged duration of action, no need for dose adjustment, and low potential for central nervous system (CNS) impairment or drug–drug interaction, bilastine is a front runner among other second-generation antihistamines in the management of chronic urticaria (Wang, Lim-Jurado et al. 2016). European guidelines on urticaria (Zuberbier, Aberer et al. 2018) recommend second-generation anti H1-antihistamines as the first-line therapy for chronic spontaneous urticaria, starting at licensed doses and being increased to up to four times the dose if licensed doses fail to control the disease. Systemic H1-antihistamines are often employed to treat pruritus in AD. The older, sedating H1-antihistamines may be more useful for this indication especially in acute AD flares, improving sleep quality in the short term, although these are not recommended for long-term use in children (Wollenberg, Oranje et al. 2016). The European guideline on AD does not recommend the general use of any antihistamines for AD, since there is no high-level evidence that non-sedating antihistamines reduce itch in AD, or that sedating antihistamines

are of benefit, except for aiding sleep (Apfelbacher, van Zuuren et al. 2013, He, Feldman et al. 2018).

It is currently thought that pruritus in psoriasis is also not histamine-mediated, and therefore antihistamines are not routinely recommended (Thurmond, Kazerouni et al. 2015). Recently, however, both sedating and non-sedating antihistamines have been shown to be moderately effective in reducing itch in patients with psoriasis, but further studies are needed on larger patient groups (Domagala, Szepietowski et al. 2017).

Antihistamines are widely used as first-line drugs for the treatment of CP associated with various systemic diseases such as chronic renal failure, cholestasis, hematopoietic diseases and thyroid disorders. However, conventional doses of antihistamines in the treatment of pruritus in internal diseases have not proven to be effective (O'Donoghue and Tharp 2005).

Antihistamines have been shown to be safe in specific populations. However, while there is no particular antihistamine that is universally effective for the treatment of pruritus, certain antihistamines [e.g. loratadine, cetirizine or rupatadine (Potter, Mitha et al. 2016)] are thought to be safer for use in children, pregnancy and lactation, and so may be preferred in these patients (Leslie, Greaves et al. 2015). The use of first-generation antihistamines is to be avoided in pregnant women (Gonzalez-Estrada and Geraci 2016). For the paediatric management of pruritus, long-term use of first-generation antihistamines is not recommended (Zuberbier, Aberer et al. 2014, Wollenberg, Oranje et al. 2016). The associated psychomotor impairment may impact the education and safety of children, and remains even while the child becomes used to the sedating effects (Powell, Leech et al. 2015). Second-generation antihistamines with appropriate dose adjustment are the first-line therapy for chronic urticaria in children (Belloni Fortina and Fontana 2014).

Although identified in human skin, H<sub>2</sub>-receptors play a minor role in pruritus, and H<sub>2</sub>-receptor antagonists alone have no antipruritic effect (Paul and Bodeker 1986, Hoare, Li Wan Po et al. 2000). A combination of H<sub>2</sub>-antihistamines and H<sub>1</sub>-antihistamines has been used in the treatment of pruritus in small trials, but the results are conflicting (Paul and Bodeker 1986, Hoare, Li Wan Po et al. 2000). It has recently been found that H<sub>3</sub>- and H<sub>4</sub>-histamine receptors are involved in pruritus, with the H<sub>4</sub> in particular being associated with mast cell function, as well



as T cells, dendritic cells, monocytes and eosinophils (Tey and Yosipovitch 2011). The efficacy of an H4 receptor antagonist is currently under research in clinical studies and may be available as an antipruritic therapy in the near future (Engelhardt, Smits et al. 2009). There is pre-clinical evidence that local antagonism of the H3 receptor can induce scratching; therefore, new drugs that target the H3R are anticipated in the field, with the hope that more effective treatment of chronic pruritus can be offered to patients in the future (Thurmond 2015).

A case series suggests that up dosing of antihistamines may also be beneficial in CP (Schulz, Metz et al. 2009).

**Expert recommendation:** We recommend treating CP in urticaria with non-sedating H1-antihistamines. We suggest non-sedating H1-antihistamines in CP in mastocytosis. We suggest non-sedating and/or sedating H1-antihistamines as an initial symptomatic therapy of CP.

#### 6.4.2 Mast cell inhibitors

Ketotifen (1 mg twice daily), showed antipruritic effects in patients with CKD-associated pruritus, but less than gabapentin (Amirkhanlou, Rashedi et al. 2016). Cromolyn sodium and placebo were compared in 62 haemodialysis patients and a significant decrease in itch was seen in the treatment group, but without effects on tryptase level (Vessal, Sagheb et al. 2010).

**Expert recommendation:** We suggest against the use of systemic mast cell inhibitors for the treatment of CP.

#### 6.4.3 Glucocorticosteroids

Systemic glucocorticoids (GCs) are commonly used to treat severe CP associated with inflammatory skin disease or systemic disease, supported only by limited clinical evidence. In clinical experience, pruritus ceases within approximately 30 min of i.v. glucocorticosteroids in the treatment of urticaria or drug-induced exanthema. Likewise, in AD, allergic contact dermatitis, dyshidrosis and bullous pemphigoid a rapid reduction in pruritus is observed, which can be explained by their high anti-inflammatory potency. Thus, while systemic glucocorticosteroids should not be considered as an antipruritic for long-term therapy, short-term use is possible in cases of severe pruritus in inflammatory skin diseases; however, they

should not be used for a period of more than 2 weeks (Streit, Von Felbert et al. 2002) due to their severe side-effects.

Severe, intractable lymphoma-related paraneoplastic CP can be successfully treated with short courses of systemic GCs (Wang and Yosipovitch 2010). An improvement in cutaneous T-cell lymphoma-related pruritus via suppression of IL-31 production, which has been shown to correlate with pruritus severity, was reported using dexamethasone (Cedeno-Laurent, Singer et al. 2015, Nattkemper, Martinez-Escala et al. 2016).

Prednisone is the most commonly selected oral corticosteroid, initially at a daily dose ranging from 2.5 mg to 100 mg or more, usually starting at a dose of 30–40 mg daily. In exceptional cases i.v. methylprednisolone is used at a dose of 500 mg–1 g/day, due to its high potency and low sodium-retaining activity. It is important to remember that the dosage should be tapered in accordance with pruritus severity. Before discontinuing systemic therapy, one may change to topical corticosteroid therapy. Corticosteroids should be used with caution in children, the elderly and in patients with relevant metabolic disorders such as diabetes.

**Expert recommendation:** We suggest systemic glucocorticoids as a short-term treatment in selected cases of refractory CP, especially in paraneoplastic pruritus and palliative care.

#### 6.4.4 Opioid receptor agonists and antagonists

Experimental and clinical observations have demonstrated that pruritus can be evoked or intensified by endogenous or exogenous  $\mu$ -opioids (Fjellner and Hagermark 1982). This phenomenon can be explained by activation of CNS opioid receptors, mainly  $\mu$ -opioid receptors. Reversing this effect with  $\mu$ -opioid antagonists thus leads to an inhibition of pruritus (Phan, Siepmann et al. 2010). The opposite is true for  $\kappa$ -opioids. Their binding to  $\kappa$ -opioid receptors leads to inhibition of pruritus (Phan, Lotts et al. 2012).

Several clinical studies have demonstrated that different  $\mu$ -opioid receptor antagonists may significantly diminish pruritus (Bergasa, Talbot et al. 1992, Bergasa, Alling et al. 1995, Wolfhagen, Sternieri et al. 1997, Bergasa, Schmitt et al. 1998, Bergasa, Alling et al. 1999, Bergasa 2005, Phan, Bernhard et al. 2012). In double-blind RCT,  $\mu$ -opioid receptor antagonists such as nalmefene, naloxone and naltrexone have exhibited high antipruritic potency. For example, pruritus in

chronic urticaria, AD and cholestatic pruritus has shown therapeutic response to nalmeferene (10 mg twice daily) and naltrexone (50–100 mg /day) (Banerji, Fox et al. 1988, Monroe 1989). Controlled studies have also been performed in patients with CKD-associated pruritus (Peer, Kivity et al. 1996, Ghura, Patterson et al. 1998, Pauli-Magnus, Mikus et al. 2000, Legroux-Crespel, Clèdes et al. 2004). Results were variable, ranging from significant reduction of pruritus to no response. Naltrexone (50 mg/d) was more effective than placebo on CP in patients with AD (Malekzad, Arbabi et al. 2009). Case reports have demonstrated efficacy of naltrexone in several pruritic dermatoses.

Nalfurafine, a preferential  $\kappa$ -opioid receptor agonist, was investigated in CKD-associated CP in two large RTCs (Wikstrom, Gellert et al. 2005, Kumagai, Ebata et al. 2010). Both trials demonstrated significant clinical benefit of nalfurafine in patients with CKD-associated pruritus (Phan, Lotts et al. 2012) within the first 7 days of treatment. Similar outcomes in terms of results and adverse drug effects were obtained in an open-label long-term study with 5 mg nalfurafine given orally in 211 haemodialysis patients over a period of 52 weeks (Kumagai, Ebata et al. 2012). In a RCT on 318 patients with refractory cholestatic pruritus nalfurafine (2.5 and 5.0 mg given orally per day) reduced itch significantly more than placebo as measured on a VAS scale (28.56 and 27.46 vs. 19.25) (Kumada, Miyakawa et al. 2016). The drug is currently licensed only in Japan.

**Expert recommendation:** We suggest mu-opioid receptor antagonists in refractory CP, especially in cholestatic pruritus.

#### 6.4.5 Gabapentin and pregabalin

Gabapentin is an antiepileptic and anxiolytic drug also used in neuropathic pain and pruritus (Misery 2005). The mechanisms of action of gabapentin, a 1-amino-methyl-cyclo-hexane acetic acid and a structural analogue of the inhibitory neurotransmitter  $\gamma$ -aminobutyric acid (GABA), remain unclear. It is used in postherpetic neuralgia (Argoff, Katz et al. 2004), especially with paroxysmal pain or pruritus. Pilot studies have been performed for the treatment of pruritus caused by burns and wound healing in children demonstrating antipruritic effects of gabapentin (Mendham 2004). Double-blind RCTs were performed for CKD-associated pruritus (300 mg thrice weekly or 400 mg twice weekly after haemodialysis sessions) (Gunal, Ozalp et al. 2004, Naini, Harandi et al. 2007) and cholestatic pruritus (Bergasa, McGee et al. 2006). Gabapentin was safe and

effective for treating CKD-associated pruritus (Vila, Gommer et al. 2008, Razeghi, Eskandari et al. 2009). It was shown to be effective in six cases of brachioradial pruritus, but more disappointing in notalgia paraesthetica (Kanitakis 2006, Matsuda, Sharma et al. 2016). An anecdotal indication is cutaneous T-cell lymphoma (Demierre and Taverna 2006).

Pregabalin is similar to gabapentin and a more recent drug. Its use has been suggested in a case of cetuximab-related pruritus, aquagenic pruritus and in CKD patients unable to tolerate gabapentin (Porzio, Aielli et al. 2006, Ehrchen and Stander 2008, Rayner, Baharani et al. 2012). A controlled trial demonstrated a significant antipruritic effect of pregabalin in patients on haemodialysis within 1 month (Aperis, Paliouras et al. 2010). In another study on uremic itch, treatment with 75 mg of pregabalin given orally twice weekly in dialysis-dependent patients was compared either to ondansetron or placebo. While a significant effect of pregabalin could be documented, the use of ondansetron and placebo did not yield significant results (Yue, Jiao et al. 2015). In an open study 30 patients with CNPG were treated with 75 mg pregabalin per day orally. Treatment improved itch in 76% of patients after a 3-month treatment course (Mazza, Guerriero et al. 2013). Pregabalin 50 mg every other day or 10 mg doxepin given daily for 4 weeks in patients with CKD-associated pruritus led to a significant improvement of pruritus in both groups, but was significantly more effective in patients receiving pregabalin (Foroutan, Etminan et al. 2017).

However, regarding the use of gabapentin or pregabalin. an analysis by the US Renal Data System on a large cohort issued a caveat to the use of these drugs. Their use was associated with much higher hazards of altered mental status, falls and fractures (Ishida, McCulloch et al. 2018).

**Expert recommendation:** We recommend gabapentin and pregabalin in neuropathic CP and in CKD-associated pruritus. We suggest gabapentin and pregabalin for refractory CP and PUO.

#### 6.4.6 Antidepressants

Recent systematic reviews demonstrate evidence that antidepressants are effective particularly in refractory pruritus, pruritus in CKD, cholestasis or neoplasm (Kouwenhoven, van de Kerkhof et al. 2017), as well as in other forms of CP (Brasileiro, Dayanna Patrícia de Carvalho Barreto et al. 2016, Kaur and Sinha 2018). Psycho-emotional factors are known to modulate the "itch threshold"

(Schut, Grossmann et al. 2015). Under certain circumstances, they can trigger or enhance CP (Paus, Schmelz et al. 2006). Itch is a strong stressor and can elicit psychiatric disease and psychological distress. Depressive disorders are present in about 10% of patients with CP (Schneider, Driesch et al. 2006) and have a clear correlation (Wang, Yang et al. 2018). Antidepressants probably also exert an effect on pruritus through their pharmacological action on serotonin and histamine (Kouwenhoven, van de Kerkhof et al. 2017).

The antipruritic action of serotonin reuptake inhibitors (SSRIs) does not start until after 2–3 weeks and the maximum effect is usually seen at 4–6 weeks after initiation of therapy (Szepietowski and Reszke 2016); only escitalopram 10–40 mg/day might have a slightly shorter efficacy period. SSRIs such as paroxetine can have an antipruritic effect on patients with PV, psychogenic or paraneoplastic pruritus and other patients with chronic PUO (Zylicz, Krajnik et al. 2003, Heisig, Salomon et al. 2012). Paroxetine (20 mg/d) has exhibited antipruritic effects in pruritus due to PV (Tefferi and Fonseca 2002), paraneoplastic pruritus (Zylicz, Smits et al. 1998, Weisshaar 2008) and psychiatric disease (Biondi, Arcangeli et al. 2000, Heisig, Salomon et al. 2012). In two patients pruritus was induced by discontinuation of paroxetine treatment for depression (Mazzatenta, Peonia et al. 2004). An RCT in pruritus of non-dermatologic origin confirmed the antipruritic effect of paroxetine (Zylicz, Krajnik et al. 2003). In a two-armed proof-of-concept study with paroxetine and fluvoxamine, patients with CP of dermatological origin reported a significant antipruritic effect (Ständer, Bockenholt et al. 2009). Sertraline proved effective in cholestatic pruritus both in adults (Mayo, Handem et al. 2007) and children (Thébaud, Habes et al. 2016), as well as in CKD-associated pruritus (Shakiba, Sanadgol et al. 2012, Chan, Li et al. 2013). In a recent double-blind RCT among 50 haemodialysis patients, sertraline was shown to be effective in reducing uremic pruritus (Pakfetrat, Malekmakan et al. 2018), while Doxepin also showed positive effects in seven patients (Foroutan, Etminan et al. 2017). Doxepin may be administered in a dose from 25–50 mg/day.

Tricyclic antidepressants like doxepin (Shohrati, Tajik et al. 2007) have been effective in urticaria, AD, cutaneous T-cell lymphoma, carcinoma en cuirasse and HIV-related pruritus. It shows almost identical effects compared with hydroxyzine (Shohrati, Tajik et al. 2007). Amitriptyline 25 mg/day has shown a reduction in pruritus in patients with brachioradial pruritus. Trimeprazine and trimipramine are

older antidepressants that exhibit some antipruritic effects in AD (Savin, Paterson et al. 1979).

Mirtazapine 15–45 mg/ day is an atypical antidepressant, both noradrenergic and serotonergic, and has been shown to be effective in the treatment of CP (Davis, Frandsen et al. 2003, Demierre and Taverna 2006, Lee, Girouard et al. 2016). In brachioradial pruritus antidepressants showed moderate effects to decrease pruritus (Wachholz, Masuda et al. 2017).

Side effects of antidepressants are common and include drowsiness, fatigue and headache, mostly initially, but also cardiovascular and gastrointestinal symptoms occur; therefore, caution should be shown in elderly patients (Kouwenhoven, van de Kerkhof et al. 2017). Recommended treatment doses for pruritus in malignant diseases are paroxetine 20–40 mg/day or mirtazapine 15–30 mg/day; for patients with cholestasis or CKD amitriptyline 25–50 mg/day or doxepin 25–20 mg/day.

**Expert recommendation:** We recommend selected antidepressants (e.g. paroxetine, mirtazapine, doxepin, amitriptyline) for psychogenic CP and for refractory CP, especially in malignant, cholestatic and chronic kidney disease.

#### 6.4.7 Serotonin receptor antagonists

Due to the pathophysiological significance of serotonin in various diseases, e.g. kidney and liver diseases, serotonin receptor antagonists (of the 5-HT<sub>3</sub> type) such as ondansetron (8 mg 1–3x/day), topisetron (5 mg/day) and granisetron (1 mg/day) have been used anecdotally to treat pruritus (Schworer and Ramadori 1993, Schworer and Ramadori 1993, Raderer, Muller et al. 1994, Andrews, Quan et al. 1995, Schworer, Hartmann et al. 1995, Jones 1999, Albares, Betlloch et al. 2003). Contradictory or negative results have been reported in partly controlled studies using ondansetron for cholestatic pruritus (Schworer, Hartmann et al. 1995, O'Donohue, Haigh et al. 1997, Muller, Pongratz et al. 1998) and opioid-induced pruritus (Larijani, Goldberg et al. 1996, Borgeat and Stirnemann 1999, Kjellberg and Tramer 2001). An antipruritic effect was reported for ondansetron in CKD-associated pruritus (Balaskas, Bamihas et al. 1998). However, this could not be confirmed in subsequent controlled studies (Ashmore, Jones et al. 2000, Murphy, Reaich et al. 2003, Weisshaar, Dunker et al. 2004).

**Expert recommendation:** We recommend against serotonin receptor antagonists in the treatment of CP.

#### 6.4.8 Thalidomide

A number of mechanisms for the antipruritic action of thalidomide have been proposed, including a central depressant effect (Daly and Shuster 2000), a local effect on proliferated neural tissue in PN (van den Broek 1980) and antagonism of tumour necrosis factor- $\alpha$  (TNF $\alpha$ ) (Arrese, Dominguez-Soto et al. 2001).

The best results with thalidomide in CP have been achieved in PN. Several studies have shown a rapid decrease in pruritus on thalidomide (50–300 mg/day) (Winkelmann, Connolly et al. 1984, Johnke and Zachariae 1993). In a very recent review the authors refer to how patients were started on higher doses of 200 mg or more daily in earlier studies (Lim, Maranda et al. 2016). In the majority of studies since then, however, patients received an initial dose ranging from 50 to 200 mg/day, following which the dosage was tailored according to response or the development of side effects. A prospective open trial of thalidomide 100 mg/day, followed by NB-UVB (TL-01) showed a high response with minimal side effects (Ferrandiz, Carrascosa et al. 1997). Likewise, good results have been seen in HIV-positive patients with PN (Maurer, Poncelet et al. 2004). There is one randomised, double-blind cross-over trial of the successful treatment of CKD-associated pruritus with thalidomide (Silva, Viana et al. 1994). Thalidomide is teratogenic and there is a dose-related risk of neuropathy, especially in high daily doses (> 100 mg/day) (Gaspari 2002). In most cases the peripheral neuropathy is reversible (Lim, Maranda et al. 2016). Thalidomide could be considered particularly in a palliative setting (Lowney, McAleer et al. 2014)

The scarce information on lenalidomide, a more potent analogue of thalidomide, seems promising (Kanavy, Bahner et al. 2012). More studies are needed to evaluate the effectiveness and tolerability of this analogue of thalidomide.

**Expert recommendation:** We suggest thalidomide for selected cases of refractory CP after informing the patient about teratogenicity and dose-related risk of neuropathy.

#### 6.4.9 Leukotriene receptor antagonists and TNF $\alpha$ antagonists

Leukotriene receptor antagonists (e. g. montelukast) and TNF $\alpha$  antagonists influence the pathogenesis of AD. They have been used in combination with antihistamines as antipruritic therapy. Montelukast has also been used in several types of urticaria as well as in combination with antihistamines. A combination of

H1-antihistamine with a leukotriene antagonist has been reported to alleviate pruritus in chronic urticaria (Daly and Shuster 2000).

**Expert recommendation:** We suggest against leukotriene receptor antagonists in the treatment of CP.

#### 6.4.10 Cyclosporine, methotrexate, azathioprine and tacrolimus

Controlled clinical studies investigating the efficacy of systemic anti-inflammatory drugs on CP are scarce. Cyclosporine is the only drug that has been approved for the treatment of pruritus in AD (Simon and Bieber 2014). The effect of methotrexate and azathioprine on pruritus is mainly documented in retrospective case reports. All these therapies are associated with significant systemic toxicity and require careful patient monitoring. The choice of systemic therapy for CP depends on comorbidities (existing or prior neoplasms or cardiovascular disease), blood tests (haematology, liver and kidney function), age and history of alcohol abuse.

Pruritus in AD responds to treatment with cyclosporine as demonstrated in several double-blind controlled studies (van Joost, Stolz et al. 1987, Wahlgren, Scheynius et al. 1990, Simon and Bieber 2014). Cyclosporine has also proved effective in pruritus associated with refractory chronic urticaria (Viegas, Ferreira et al. 2014). Cyclosporine has been administered in PN for 24–36 weeks, using doses of 3.0–4.5 mg/kg per day. Improvement was observed in both pruritus and skin lesions after 2 weeks of treatment (Berth-Jones, Smith et al. 1995, Siepmann, Luger et al. 2008). It seems likely that, in these diseases, cyclosporine acts on pruritus through its immunological effects. However, direct effects on nerve endings are also possible (Wallengren 2004). Successful use of cyclosporine in non-immunological disease was reported in several studies, e. g. 10 patients with pruritus of senescence were treated with cyclosporine 5 mg/kg per day for 8 weeks (Teofoli, De Pita et al. 1998). All patients in this uncontrolled, open study responded. Case reports describe antipruritic effects in dystrophic epidermolysis bullosa-associated CP (Calikoglu and Anadolu 2002).

Methotrexate, licensed for psoriasis, has proved effective for psoriasis-associated pruritus (Dawn and Yosipovitch 2006). Patients with severe AD refractory to topical therapy may respond to methotrexate with greatly reduced pruritus (Simon 2011, Simon and Bieber 2014). In a retrospective report on 13 patients with CNPG, 10 markedly improved on methotrexate at doses of 7.5–20 mg once



weekly for a minimum of 6 months (Spring, Gschwind et al. 2014). In a recent multicenter study, a 90% overall response rate was reported in 39 patients with difficult-to-treat prurigo using methotrexate with a median weekly dose of 15 mg (Klejtman, Beylot-Barry et al. 2018).

Azathioprine, licensed as a corticosteroid-sparing drug for blistering diseases, has proved effective in pruritus associated with bullous pemphigoid in doses of 50–200 mg/day (Kibsgaard, Bay et al. 2015). Patients with severe AD refractory to topical therapy may respond to azathioprine with greatly reduced pruritus (Simon 2011, Simon and Bieber 2014). In a retrospective review 96 patients with life-altering CP who had previously responded to systemic steroids were reported. A daily azathioprine dose ranging from 25 to 275 mg resulted in relief of pruritus with a reduction in VAS from 9.2 prior to treatment to 1.6 post treatment. The mean duration of therapy in this study was 53 months and 33% of the patients were forced to discontinue treatment due to adverse drug effects (Maley and Swerlick 2015).

Data on systemic treatment with tacrolimus in CP are sparse. Besides case reports (Halvorsen and Aasebø 2015), one open-label study on a sequential treatment with oral (6 weeks) and topical tacrolimus (11 weeks) in 12 patients with severe AD resulted in a substantial reduction in pruritus (Keaney, Bhutani et al. 2012). In contrast to these results, a case series in four patients with AD treated with 5 mg tacrolimus twice daily for 14 months showed poor results in three of the patients (Lee, Frankum et al. 2012).

**Expert recommendation:** We suggest cyclosporine, methotrexate and azathioprine for refractory CP associated with inflammatory dermatoses and CPG.

#### 6.4.11 Neurokinin receptor 1 antagonist

Substance P (SP) plays a dominant role in pruritus induction after release from cutaneous sensory neurons. Via binding to the neurokinin 1 receptor (NK1R) on keratinocytes, blood vessels and mast cells, SP promotes inflammation and mast cell degranulation. Cutaneous SP levels are increased in conditions with hyperplasia of skin nerves (AD, PN). Accordingly, inhibition of the pruritogenic effects of SP by blocking the corresponding receptor may have antipruritic effects. Several case series and case reports suggest a positive role of the NK1R antagonist aprepitant in CP, e.g. cutaneous T-cell lymphoma, solid tumours, drug-induced pruritus, CP with atopic predisposition and CNPG (Ständer, Siepmann et

al. 2010, Vincenzi, Fratto et al. 2010, Vincenzi, Tonini et al. 2010, Booken, Heck et al. 2011, Torres, Fernandes et al. 2012, Ständer and Luger 2015). However, recent controlled trials including a randomized double-blind, placebo-controlled phase-II study using topical or systemic Aprepitant failed to show a benefit compared to placebo (Lönndahl, Holst et al. 2018, Ohanyan, Schoepke et al. 2018, Tsianakas, Zeidler et al. 2018). Serlopitant is a novel NK1R antagonist that can be administered for long-term therapy. RCTs demonstrated a significant effect on pruritus of CPG and was well tolerated (Ständer, Kwon et al. 2018, Yosipovitch, Ständer et al. 2018).

**Expert recommendation:** We suggest NK1 antagonists such as serlopitant in refractory CP and CPG.

#### 6.4.12 Biologics

Biologic therapies have burst onto the armamentarium to treat CP in certain cutaneous diseases. In addition, some biologic approaches have been developed to control CP alone. This is the case with omalizumab for CSU. This humanized recombinant monoclonal antibody binds specifically to the Cε3 domain of the immunoglobulin E (IgE) heavy chain. Omalizumab reduces the levels of free IgE and the density of the high-affinity IgE receptor, both of which are essential in mast cell and basophil activation and consequently degranulation (McCormack 2014). Omalizumab was approved in 2014 in Europe (300 mg) and the US (150 and 300 mg), administered subcutaneously every 4 weeks for recalcitrant chronic spontaneous urticaria refractory to H1-antihistamines in adults and children (aged 12 years and above). The itch severity score was the primary endpoint assessed in the phase III clinical trials. Omalizumab showed effective and rapid reduction of itch in a dose-dependent manner that was maintained over the treatment period. An improvement in the number of hives, need for emergency medication and quality of life of patients with chronic spontaneous urticaria, as well as good tolerance and safety profiles, were also reported (Kaplan, Ledford et al. 2013, Maurer, Rosén et al. 2013, Saini, Bindslev-Jensen et al. 2015). A clinically relevant response is seen within a few weeks of initial administration. Side effects are usually mild or moderate and include mainly headache, nasopharyngitis, myalgia and local symptoms at the injection site.

With regard to AD, monoclonal antibodies that block signalling of both IL-4 and IL-13, key T helper cell 2 (Th2) cytokines, are in development. Dupilumab, a fully

human monoclonal antibody directed against the IL-4 receptor  $\alpha$  (IL-4R  $\alpha$ ), has been shown to be efficient in controlling patients' assessment of CP as measured by the pruritus NRS score at week 16, with a significant reduction of pruritus seen as early as week 1 (dupilumab 300 mg once a week) in severe adult AD patients in the phase 2b trial (Thaci, Simpson et al. 2016). A number of trials are currently ongoing with different targets such as IL-31, IL-22, TSLP and CRTM.

Pruritus-reducing effects of biologic treatment on psoriatic pruritus have been reported (Papp, Reich et al. 2015, Paul, Cather et al. 2015, Kimball, Luger et al. 2016, Sobell, Foley et al. 2016, Strober, Sigurgeirsson et al. 2016, Gottlieb, Gordon et al. 2018, Kimball, Luger et al. 2018, Papp, Blauvelt et al. 2018, Thérén�, Brenaut et al. 2018). One single report of cases referred to persistent CP (Shibuya. T, Honma et al. 2018). Secukinumab significantly improved CP in a phase 3 study (Strober, Sigurgeirsson et al. 2016). Ixekizumab showed long-term effects on CP in psoriasis in a phase 3 clinical trial and maintenance therapy sustained improvements in psoriasis severity over more than 1 year (Kimball, Luger et al. 2016, Kimball, Luger et al. 2018). According to a systematic review anti-IL 17, JAK inhibitors, adalimumab, and apremilast are effective in reducing CP in psoriasis, with anti-IL-17 showing the largest effect in reducing psoriasis (Th����, Brenaut et al. 2018).

According to the different pathogenic mechanisms involved in pruritus, potential new monoclonal antibodies will be developed that, e.g. target Na V1.7, a voltage sensor for pain and itch relief (Lee, Park et al. 2014). However, these developments lie in the future.

**Expert recommendation:** We suggest omalizumab for refractory CP in CSU and dupilumab for refractory CP in AD. We cannot make a recommendation with respect to the use of monoclonal antibodies in CP of other origin.

#### 6.4.13 Physical treatment modalities

Physical treatments such as transcutaneous electrical (field) stimulation and acupuncture have been described for the treatment of CP (Hettrick, O'Brien et al. 2004, Mohammad Ali, Hegab et al. 2015). Acupuncture is the oldest and best studied alternative option with evidence-based effect on pain, but much less evidence of its antipruritic effects. A few placebo-controlled experimental studies have shown that local treatment with acupuncture needling reduces histaminergic itch in healthy volunteers and allergen-induced itch in patients with AD (Belgrade,

Solomon et al. 1984, Lundeberg, Bondesson et al. 1987, Pfab, Huss-Marp et al. 2010). The effect of acupuncture on sensory innervation in the skin was investigated in 10 subjects that were treated with 10 acupuncture needles subcutaneously during twice-weekly 25-min sessions over 5 weeks and skin biopsies revealed reduced density of sensory nerve fibres (Carlsson and Wallengren 2010). In a retrospective study, symptomatic relief of neuropathic pruritus (brachioradial CP, notalgia paresthetica, meralgia paresthetica) in 12 of 16 patients treated with acupuncture was reported (Stellon 2002). Relapse occurred in 37% of patients within 1–12 months following treatment. In a placebo-controlled study of six patients with intractable pruritus in CKD, electrical needle stimulation at the point of the elbow reduced severity, frequency and distribution of itch both day and night (Stellon 2002), while control treatment with superficial electrical stimulation was ineffective. Che-Yi et al. randomised 40 patients with refractory uremic pruritus into two groups: acupuncture needling was applied either unilaterally at the acupoint of the elbow or at a non-acupoint (control). The patients were treated three times weekly for 1 month. At the end of the treatment period and at 3 months follow-up, only the acupoint group showed a 50% reduction in pruritus (Che-Yi, Wen et al. 2005). The rationale for the use of acupuncture in the treatment of itch, as well as its effects in uremic pruritus and allergic diseases has been reviewed (Carlsson and Wallengren 2010, Pfab, Schalock et al. 2014, Badiie Aval, Ravanshad et al. 2018).

A double-blind randomised placebo-controlled study in 30 patients with AD revealed that acupuncture achieved a significant reduction of itch (Pfab, Huss-Marp et al. 2010). In another study in 40 patients with refractory UP, an acupuncture needle was inserted at the Quchi acupoint and then removed after 1 h. Patients undergoing this treatment showed a substantial improvement in itch compared to controls (Che-Yi, Wen et al. 2005).

Transcutaneous electrical nerve stimulation (TENS), which activates electrically myelinated nerve fibres ( $\alpha$  and  $\delta$ ), is widely used for the treatment of chronic pain (Gibson, Wand et al. 2017). Fjellner et al. studied the effect of TENS on CP of various origin in 41 patients for 5–47 days. Initially, TENS ameliorated pruritus in 63% of patients, but the effect declined over the course of therapy and was regarded as placebo (Fjellner and Hägermark 1978).

Another technique, cutaneous field stimulation (CFS), was developed to electrically stimulate unmyelinated C-fibres at the dermo-epidermal junction in order to treat pruritus (Nilsson, Levinsson et al. 1997). In an experimental study on 21 subjects, the pruritus induced by histamine iontophoresis was completely abolished by CFS (Nilsson, Levinsson et al. 1997). In a controlled study, 27 atopic patients with CP were treated with CFS and TENS (Nilsson, Psouni et al. 2004), CP was significantly suppressed for 7 h after cessation of CFS, but not after TENS. In an open trial on 19 patients (16 patients with neuropathic pruritus and three patients with generalized pruritus) using CFS once daily for 25 min for 5 weeks, pruritus was reduced by 49% at the end of treatment (Wallengren and Sundler 2001). Skin biopsies revealed a significant reduction in epidermal nerve fibres following the treatment (Wallengren and Sundler 2001). In this study, pruritus relapsed gradually after discontinuation of CFS, indicating nerve fibre regeneration in the epidermis.

**Expert recommendation:** We cannot make a recommendation with respect to physical treatment for the treatment of CP.

## 6.5 Ultraviolet phototherapy

UV-based therapy is well established for treating pruritus and utilizes UVB (290–320 nm) and UVA (320–400 nm). The light sources include broadband UVB (BB-UVB, 290–320 nm, peaks at 313 nm), narrowband UVB (NB-UVB, 311 nm), broadband UVA (320–400 nm, peaks at 355 nm) and UVA1 (340–400 nm, peaks at 365 nm) (Rivard and Lim 2005). Immunomodulatory effects due mostly to the release of anti-inflammatory neuropeptides, or the inhibition of pro-inflammatory mediators (e.g. IL-1, TNF $\alpha$ ), make these different UV treatments particularly useful for treating pruritus associated with inflammatory dermatoses (Steinhoff, Cevikbas et al. 2011).

For the treatment of AD, phototherapy is a common and valid treatment, inhibiting pruritus by reducing numbers of nerve fibres in the epidermis and normalising the expression of axonal guidance molecules (e.g. nerve growth factor, semaphorin 3A) in atopic skin (Tominaga, Tenggara et al. 2009, Kamata, Tominaga et al. 2016). Treatment with phototherapy can improve, or even resolve, AD with remission of up to 6 months and no reported serious adverse effects in the short-term (Wollenberg, Oranje et al. 2016). Preference is given to UVA-1 and NB-UVB as

modalities, since both have been found to be equally effective in improving pruritus of AD, although it is noted that NB-UVB has the dual advantage of less heat load and shorter duration of phototherapy (Majoie, Oldhoff et al. 2009, Garritsen, Brouwer et al. 2014). Systemic PUVA has also been shown to effectively treat the itch of AD, but with side effects including burning, pain, nausea, headache, erythema and lentigenes (Hong, Buddenkotte et al. 2011). A study comparing bath-PUVA with NB-UVB found both to be very effective measures, reporting that relief from pruritus was usually achieved in the first 2 weeks, and consistently preceded the resolution of skin lesions (Der-Petrossian, Seeber et al. 2000).

UVB laser may be still more effective than NB-UVB, with localised AD and associated pruritus being successfully treated with 308-nm xenon chloride excimer laser (Baltas, Csoma et al. 2006).

Both AD and lichen amyloidosis have been successfully treated by combinations of NV-UVB with steroids or cyclosporine A (Steinhoff, Cevikbas et al. 2011).

For the treatment of CPG, PUVA, UVA1 and NB-UVB proved to be effective in a RCT, with PUVA and UVA1 superior to NB-UVB (Gambichler, Hyun et al. 2006).

For many other skin diseases, a number of studies have demonstrated the efficacy of UV treatment, e.g. psoriasis, lichen planus, T-cell lymphoma, solar, chronic and idiopathic urticaria, as well as urticaria pigmentosa and folliculitis of pregnancy (Rombold, Lobisch et al. 2008, Steinhoff, Cevikbas et al. 2011). UVB mainly affects epidermal keratinocytes and Langerhans cells, due to its limited penetration into the skin. UVA1, in contrast, reaches to the dermis and therefore can affect T lymphocytes, mast cells and dermal dendritic cells, e.g. induces apoptosis of these cells (Rivard and Lim 2005). However, UVB-induced apoptosis of mast cells has been postulated to explain relief of pruritus (Szepletowski, Morita et al. 2002). Furthermore, phototherapy leads to a reduction in CGRP-immunoreactive nerve fibres in the skin (Wallengren and Sundler 2004). No further benefit has been found by adding UVA in combination with NB-UVB phototherapy for the treatment of pruritic inflammatory skin disease (Su, Xu et al. 2016). A novel treatment that has proven beneficial in pilot studies is a topical cream that filters solar UVB (Zanardelli, Kovacevic et al. 2016). This has the advantage of saving time, inconvenience and expense associated with traditional UV therapy.

Pruritus associated with mastocytosis can be treated with oral PUVA, although alleviation is only short-term, or with NB-UVB if PUVA is not tolerated (Grattan and Radia 2016).

UV phototherapy has been used with some success in conditions with pruritus on primarily non-inflamed or normal appearing skin. It has been particularly effective in many cases of CKD-associated pruritus (Saltzer and Grove 1975, Gilchrest, Rowe et al. 1977, Mettang 2016). In an open pilot study using NB-UVB 14/20, CKD-associated pruritus patients responded well to treatment (Ada, Seckin et al. 2005). Also in a recent study NB-UVB appeared to be effective in the reduction of CKD-associated pruritus (Seckin, Demircay et al. 2007). However, a later RCT failed to demonstrate a significant difference in the reduction of pruritus intensity in patients receiving NB-UVB compared with a control group (Ko, Yang et al. 2011). In another case NB-UVB treatment was unsuccessful, but BB-UVB helped (Hsu and Yang 2003). For end-stage renal disease BB-UVB is recommended at a frequency of three times per week, tapering to one or two maintenance sessions per week to achieve control of pruritus (Berger and Steinhoff 2011).

UV therapy has also been reported to be effective in a number of cases of pruritus associated with other systemic diseases, including hepatic and metabolic disorders, as well as malignancy (Leslie 2013). BB-UVB was found to reduce cholestatic-induced pruritus in 10/13 patients (Decock, Roelandts et al. 2012). In polycythemia vera, 8/10 patients responded to NB-UVB in an open study (Baldo, Sammarco et al. 2002). In a single case report a patient with Hodgkin's disease responded well to BB-UVB (Kaptanoglu and Oskay 2003).

Aquagenic pruritus showed response to bath-PUVA therapy (Jahn, von Kobyletzki et al. 1997) and systemic PUVA (Martinez-Escribano, Quecedo et al. 1997, Holme and Anstey 2001) for the duration of therapy. To treat aquagenic pruritus, PUVA was found to be superior to BB-UVB in five patients (Menage, Norris et al. 1993). Recently, two patients with aquagenic pruritus were reported to show a good, but transient response to NB-UVB (Xifra, Carrascosa et al. 2005). In HIV patients with pruritus, UVB produced significant relief of pruritus in an open study with 21 patients (33% primary pruritus, 66% eosinophilic folliculitis) (Lim, Vallurupalli et al. 1997). Phototherapy has been useful in treating idiopathic pruritus in some HIV patients, as well as HIV-associated dermatoses (Singh and Rudikoff 2003).

Common adverse effects of UVB phototherapy are tanning and erythema. Both UVA and UVB have been associated with skin ageing. The potential carcinogenic effect of phototherapy is of concern. In general, the use of UVB has shown no or little association with skin cancer and is considered a very safe treatment option (Lee, Koo et al. 2005, Hearn, Kerr et al. 2008). However, studies of PUVA-treated patients and associated cancer risk have reported increased incidence of melanoma (particularly squamous cell carcinoma) and recommend careful selection of patients with rigorous follow-up (Lindelof, Sigurgeirsson et al. 1999, Stern and Study 2001).

**Expert recommendation:** We suggest UVA and UVB (NB-UVB/BB-UVB) phototherapy for refractory CP in inflammatory skin diseases, cutaneous lymphoma CPG and selected cases of systemic pruritus (e.g. CKD-associated pruritus, cholestatic pruritus, aquagenic pruritus). We suggest UV phototherapy in combination with topical and/or systemic treatment, with the exception of calcineurin inhibitors and immunosuppressant drugs.

## 6.6 Treatment in special populations

### 6.6.1 *Treatment of chronic pruritus in the elderly*

Elderly patients with CP require special attention, even though the general principles of treatment apply. The older patient with CP characteristically presents a mixed clinical picture of comorbidities and polypharmacy, including physical and cognitive limitations; some degree of xerosis cutis is omnipresent in most cases (Berger, Shive et al. 2013, Valdes-Rodriguez, Stull et al. 2015, Leslie 2016). Any underlying condition such as CKD, hepatobiliary disease or malignancies should be addressed primarily (Valdes-Rodriguez, Stull et al. 2015). Treatment is therefore challenging and needs to be tailored to each case.

The application of topical soothing agents and, if required, anti-inflammatory treatment are recommended for the management of xerosis. Fingernails should be kept short and soap should be avoided or restricted to the axilla, groin, scalp and soles, preferably using acidic pH soap. Furthermore, less frequent bathing, preferably in tepid water, and the avoidance of astringents and lactic acid (>5%) are also recommended. The application of petroleum-containing moisturisers immediately after bathing is helpful. More aggressive hydration might be necessary: after a 20-min soak, an effective moisturiser is applied on patted-dry



skin, which is then covered with kitchen clingfilm (plastic wrap) or a moist garment. This technique is called the “soak and smear” method (Gutman, Kligman et al. 2005, Berger, Shive et al. 2013). Oatmeal baths can also be useful, likely due to the anti-inflammatory properties of oatmeal (Pazyar, Yaghoobi et al. 2012). Other topical treatments with urea solutions, menthol, pramoxine, pimecrolimus, tacrolimus and topical amitriptyline-ketamine with lidocaine can be beneficial; however, topical corticosteroids should be avoided on elderly skin due to skin thinness.

Systemic treatment of CP in an elderly patient demands special caution. Second-generation non-sedating antihistamines may be useful, but first-generation sedating antihistamines should be avoided, as well as tricyclic antidepressants such as doxepin due to anticholinergic effects. Long-term systemic steroids should also be avoided, since impaired immunity and comorbidities are often present in the elderly patient (Valdes-Rodriguez, Stull et al. 2015). The antiepileptic drugs gabapentin and pregabalin are useful, but dizziness and sedation may occur with increasing dose. In elderly patients, lower dosages of gabapentin and pregabalin are usually sufficient to control CP. The tetracyclic antidepressant mirtazapine can be effective against nocturnal itch (Lavery, Stull et al. 2016). SSRIs such as paroxetine and fluvoxamine are also effective in the elderly, but can exacerbate sexual dysfunction and insomnia (Valdes-Rodriguez, Stull et al. 2015). Sertraline is a good option for the treatment of cholestatic itch. The use of  $\mu$ -opioid receptor antagonists and  $\kappa$ -opioid receptor agonists should be approached with caution as a result of hepatotoxicity, gastrointestinal symptoms and dizziness. Thalidomide might be a good option for the elderly patient with chronic itch (Valdes-Rodriguez, Stull et al. 2015). Successful use of cyclosporine was reported in several studies, e. g. 10 patients with pruritus of senescence were treated with cyclosporine 5 mg/kg per day for 8 weeks (Teofoli, De Pita et al. 1998).

UV phototherapy is an option in the elderly; however, caution must be taken in case of increased photosensitivity or phototoxicity caused by multiple drug ingestion (Leslie 2016). Overall, phototherapy such as NB-UVB (TL01) is a good treatment option, since it can avoid further polypharmacy; however, skin cancer needs to be borne in mind. Phototherapy in the elderly depends on the patient's mobility. In summary, treatment of pruritus in the elderly is primarily focused on

efficient hydration of the skin. Caution should be shown with systemic therapy due to polypharmacy, interactions and adverse effects.

#### 6.6.2 Treatment of chronic pruritus in pregnancy

Due to potential effects on the foetus, the treatment of pruritus in pregnancy requires prudent consideration of whether the severity of the underlying disease warrants treatment and careful selection of the safest treatments available. Topical corticosteroids are the most frequently used drugs for treating skin conditions and are prescribed to more than 6% of pregnant women (Chi, Wang et al. 2013). However, little is known about the effects of local corticosteroids on the foetus.

According to a very recent Cochrane review update, there are no causal associations between maternal exposure to topical corticosteroids of all potencies and pregnancy outcomes, including mode of delivery, congenital abnormalities, preterm delivery, fetal death and low Apgar score (Chi, Wang et al. 2015). A recent study showed a significantly increased risk of low birth weight in cases where more than 300 g of potent or very potent topical corticosteroids were applied over the course of the entire pregnancy (Chi, Wang et al. 2013). Systemic treatments such as systemic glucocorticosteroids, a limited number of antihistamines and UV phototherapy, e.g. UVA, may be necessary in severe and generalised forms of CP in pregnancy. UV phototherapy is a useful alternative therapy for pruritus during pregnancy that is refractory to steroids or antihistamines (Steinhoff, Cevikbas et al. 2011).

There is a lack of knowledge concerning the pharmacokinetics of the use of antihistamines during pregnancy. The use of first-generation antihistamines is to be avoided in pregnant women (Gonzalez-Estrada and Geraci 2016); on the other hand, they are also considered safe on the basis that they have already been prescribed for a very long time. Of the second-generation antihistamines, loratadine and cetirizine are the best studied (Treudler 2010). They can be prescribed after the first trimester in the case of well-considered indications. Administration immediately prior to or after birth must be avoided. NB as well as BB UVB phototherapy is safe; however, since folic acid levels may decrease with both (Murase, Heller et al. 2014), follow-up of folic acid levels is indicated. In summary, the treatment of pruritus in pregnancy is primarily focused on topical treatment in order to relieve CP, possibly complemented by UV phototherapy.

Caution should be shown with systemic therapy due to possible effects on the foetus.

### 6.6.3 Treatment of chronic pruritus in children

The management of CP in children is based on the diagnosed systemic or skin condition. Nevertheless, some general considerations must be taken into account once topical or systemic drugs are used, such as the body volume/body surface area ratio and the total weight. In addition, the licensed age for any drug must be taken into account. Individualised management is recommended.

Topical treatments for pruritus should be focussed on the cause if possible. Avoidance of the specific and non-specific provocation factors is necessary. Such factors include, e.g.: inhalants, microbial agents, foods, textiles, chemicals and emotional stress. The use of emollients in an attempt to preserve barrier function is always required. Low- (class 1, 2) to medium-strength (class 3) glucocorticosteroids may be administered in children. Topical immunomodulators are used for AD and pruritus in children aged 2 years and older, but in some European countries pimecrolimus, for instance, is licensed for use in children older than 3 months. Topical capsaicin is not used in children <10 years. New topical active principles are in development for CP in children, such as a 4% cutaneous emulsion of sodium cromoglicate (Berth-Jones, Pollock et al. 2015) or a 2% topical ointment of crisaborole (phosphodiesterase-4 inhibitor) (Draeos, Stein Gold et al. 2016).

The dosages of systemic drugs need to be adjusted in children. The most common drugs used to control pruritus in AD and CSU in children is an H1-receptor inverse agonist. The common use of first-generation antihistamines (e.g. hydroxyzine dichlorhydrate) to avoid scratching during the night in AD has long been discussed based on the controversial role of histamine in dermatitis and on the defined adverse events, e.g. drowsiness and impaired attention. There is no mechanistic rationale for treating non-histaminergic pruritus-related AD with antihistamines (Metz, Wahn et al. 2013). The treatment of CSU in infants and children is based on the use of second-generation H1-antihistamines according to the same algorithm recommended for adults (Church, Weller et al. 2011, Zuberbier, Aberer et al. 2014). Cetirizine, desloratadine, fexofenadine, levocetirizine and loratadine have been studied in children and their long-term safety has been well established

in the paediatric population. Rupatadine has been recently approved for the treatment of CSU in children aged 2–11 years old based on a double-blind trial showing safe efficacy with respect to placebo at 1 mg/ml (Potter, Mitha et al. 2016). Certain antihistamines (e.g. loratadine, ceterizine) are thought to be safer for use in children, and thus may be preferred in these patients (Leslie, Greaves et al. 2015). In children aged under 6 years the effective dose of hydroxyzine is up to 50 mg/day in divided doses, and 50–100 mg/day in children aged 6–12 years (Leslie 2015). In summary, for the paediatric management of pruritus, long-term use of first-generation antihistamines is not recommended (Zuberbier, Aberer et al. 2014, Wollenberg, Oranje et al. 2016). The associated psychomotor impairment may impact the education and safety of children and persists even after the child has become accustomed to the sedating effects (Powell, Leech et al. 2015). Second-generation antihistamines with appropriate dose adjustment are first-line therapy for CP in children such as urticaria (Belloni Fortina and Fontana 2014).

Other therapies could also be considered, such as UV phototherapy, but the indication and protocol should be carefully considered together with the family due to possible long-term photo damage to the skin. A retrospective analysis of children up to the age of 18 years suffering from AD and psoriasis suggests NB-UVB treatment (Pavlovsky, Baum et al. 2011). In children, longer follow-up is essential to determine the true carcinogenic risk of UV therapy. An adjuvant psychological intervention as well as an educational approach can also be highly useful in children (Metz, Wahn et al. 2013).

Other systemic treatments such as cyclosporine are not licensed in children younger than 16 years due to a lack of clinical studies. They may be used in treatment-refractory cases (Weisshaar, Diepgen et al. 2005).

In summary, the treatment of pruritus in children is primarily focused on treatment of the skin disease, especially AD. Topical corticosteroids, topical immunomodulators and some antihistamines can be administered in children, but national regulations must be considered. UV phototherapy may be initiated depending on the child's skin type and age. Caution should be shown with systemic therapy due to the lack of data and off-label use in children.

## **6.7 Psychosomatic therapy (relaxation techniques and psychotherapy)**

The vicious itch–scratch cycle needs to be considered when a patient is treated for CP. The psychosomatic approach recognises the pruritus patient with regard to coping behaviour and possible stress attempts as cause or provocation factors in CP. Essentially, psychosomatic treatment could complement topical and systemic therapy and should be differentiated into unimodal psychological treatment and multimodal psychological treatment for CP (Evers, Schut et al. 2016). Depending on the factors involved, a unimodal (progressive muscular relaxation, autogenic training) or multimodal psychological approach is recommended (Evers, Schut et al. 2016). In addition to causal and symptomatic therapy, behavioural therapy to avoid scratching should be considered, e. g. conscious suppression of the reflex by intense concentration, distraction or alternative scratching techniques such as habit reversal (Rosenbaum and Ayllon 1981). This is very important in patients with CPG who might show unconscious automatic scratching behaviour.

Adjuvant psychosocial programmes focused on CP are most effective in AD (Gieler, Kupfer et al. 2000, Staab, von Rueden et al. 2002, Stangier, Ehlers et al. 2004, Weisshaar, Diepgen et al. 2008). Such programmes include strategies for breaking the vicious circle of itching and scratching, relaxation and stress management techniques, as well as strategies for dealing with relapses. There are more than 10 RCTs showing slightly beneficial effects; these were recommended for treatment by a Cochrane review on psychological interventions (Ersser, Cowdell et al. 2007). A similar educational programme was developed for patients with CP (Bathe, Mattered et al. 2009, Evers, Duller et al. 2009). It is currently established for in-patient hospital treatment of patients with pruritic dermatoses using behavioural therapy in the context of an integrated psychosomatic treatment (Hoegl, Fichter et al. 1998, Lange, Zschocke et al. 1999). In patients with coexisting depression, psychotherapy in combination with psychotropic medication can be helpful even to treat CP of different aetiology (Gupta 1995). Most publications on psychotherapeutic/ psychopharmacologic interventions, however, refer to small groups or single case reports. In neurotic excoriations, combined psychopharmacotherapy is also often indicated (Phillips and Robson 1988, Gupta 1995, Arnold, Auchenbach et al. 2001, Phillips 2002). Internet-delivered (eHealth) self-management was investigated in recent years, mostly with cognitive behavioural interventions. Results demonstrate effects similar to face-to-face

psychotherapy (Van Beugen, Ferwerda et al. 2014). Studies specifically for dermatologic patients are promising (Bundy, Morawski et al. 2014)

**Expert recommendation:** We recommend educational programs. We suggest relaxation and habit reversal techniques as a complementary treatment for managing CP.

## 7 Key summary of discussion

- Chronic pruritus is frequent in medicine and needs a precise diagnostic work-up. Its management comprises treatment of the underlying disease, topical treatment modalities including symptomatic antipruritic treatment, UV phototherapy and systemic treatments.
- Sedative or non-sedating H1 antihistamines are suggested as an initial symptomatic therapy in severe CP and sleep loss. Studies on the systemic administration of higher doses of non-sedating antihistamines seem to be promising, but RCTs need to be conducted.
- Systemic glucocorticosteroids are not recommended for first-line treatment of CP, with the exception of extremely severe and acute cases of inflammatory dermatoses and as a short-term treatment in selected cases of refractory CP, especially in paraneoplastic pruritus and palliative care.
- UV phototherapy is recommended for refractory CP in inflammatory skin diseases, cutaneous lymphoma, CPG and selected cases of systemic pruritus (e.g. CKD-associated pruritus, cholestatic pruritus, aquagenic pruritus), especially in elderly pruritus patients or in case of contraindications for systemic therapy. We suggest UV phototherapy in combination with topical and/or systemic treatment, with the exception of calcineurin inhibitors and immunosuppressant drugs.
- Gabapentinoids (gabapentin, pregabalin) are recommended in neuropathic CP and in CKD-associated pruritus and suggested for the treatment of refractory CP and PUO.
- We suggest  $\mu$ -opioid receptor antagonists in refractory CP, especially in cholestatic pruritus.
- Selected antidepressants are recommended for psychogenic CP and for refractory CP, especially in malignant, cholestatic and chronic kidney disease.

- Neurokinin receptor 1 antagonists like e.g. serlopitant can be recommended in refractory CP and CPG.
- Serotonin receptor antagonists are not recommended for the treatment of CP and CPG.

**Table 1. Systemic diseases that can induce pruritus (examples)**

|  |  |
|--|--|
| <b>Metabolic and endocrine diseases</b>      | <ul style="list-style-type: none"> <li>○ Chronic kidney disease (CKD)</li> <li>○ Hepatobiliary diseases with or without cholestasis</li> <li>○ Hyperparathyroidism</li> <li>○ Hyper- and hypothyroidism</li> <li>○ Iron deficiency</li> <li>○ Diabetes mellitus</li> </ul> |
| <b>Infective diseases</b>                    | <ul style="list-style-type: none"> <li>○ HIV and AIDS</li> <li>○ Parasitoses including helminthosis</li> <li>○ Viral hepatitis</li> </ul>  |
| <b>Haematological disorders</b>              | <ul style="list-style-type: none"> <li>○ Polycythemia vera, myeloproliferative diseases</li> <li>○ Lymphoma, e.g. Hodgkin lymphoma</li> </ul>  |
| <b>Neurological diseases</b>                 | <ul style="list-style-type: none"> <li>○ Multiple sclerosis</li> <li>○ Brain tumours</li> <li>○ Notalgia paraesthetica</li> <li>○ Brachioradial pruritus</li> <li>○ Postherpetic neuralgia</li> <li>○ Small-fibre neuropathies</li> </ul>                                  |
| <b>Psychiatric or psychosomatic diseases</b> | <ul style="list-style-type: none"> <li>○ Depression</li> <li>○ Anxiety</li> <li>○ Delusional disorders</li> <li>○ Eating disorders</li> </ul>  |



**Table 2. Drugs that may induce or maintain chronic pruritus (without a rash)**

| <b>Class of drug</b>                                     | <b>Substance (examples)</b>   |
|--|---|
| ACE inhibitors   | Captopril, enalapril, lisinopril  |
| Anti-arrhythmic agents                                   | Amiodarone, disopyramide, flecainide  |
| Antibiotics  | Amoxicillin, ampicillin, cefotaxime, ceftriaxone, chloramphenicol, ciprofloxacin, clarithromycin, clindamycin, cotrimoxazole, erythromycin, gentamycin, metronidazole, minocycline, ofloxacin, penicillin, tetracycline |
| Antidepressants  | Amitriptyline, citalopram, clomipramin, desipramine, doxepin, fluoxetine, fluvoxamine, imipramine, lithium, maprotiline, mirtazapine, nortriptyline, paroxetine, sertraline   |
| Antidiabetic drugs                                       | Glimepiride, metformin, tolbutamide   |
| Antihypertensive drugs                                   | Clonidine, doxazosin, hydralazine, methyldopa, minoxidil, prazosin, reserpine   |
| Anticonvulsants  | Carbamazepine, clonazepam, gabapentin, lamotrigine, phenobarbital, phenytoin, topiramate, valproic acid   |
| Anti-inflammatory drugs                                  | Acetylsalicylic acid, celecoxib, diclofenac, ibuprofen, indometacin, ketoprofen, naproxen, piroxicam  |
| Angiotensin II antagonists                               | Irbesartan, telmisartan, valsartan  |
| Betablockers   | Acebutolol, atenolol, bisoprolol, metoprolol, nadolol, pindolol, propranolol  |
| Bronchodilators, mucolytic agents, respiratory stimulans | Aminophylline, doxapram, ipratropium bromide, salmeterol, terbutaline   |
| Calcium antagonists                                      | Amlodipine, diltiazem, felodipine, isradipine, nifedipine, nimodipine, nisoldipine, verapamil   |
| Diuretics  | Amiloride, furosemide, hydrochlorothiazide, spironolactone, triamterene   |
| Hormones   | Clomifene, danazol, oral contraceptives, estrogens, progesterone, steroids, testosterone and derivatives, tamoxifen   |
| Immunosuppressive drugs                                  | Cyclophosphamide, cyclosporin, methotrexate, mycophenolatmofetil, tacrolimus, thalidomide   |
| Antilipids   | Clofibrate, fenofibrate, fluvastatin, lovastatin, pravastatin, simvastatin  |
| Neuroleptics   | For instance, chlorpromazine, haloperidol, risperidone  |
| Plasmaexpanders, blood supplying drugs                   | Hydroxyethyl starch, pentoxifylline   |
| Tranquilizers  | Alprazolam, chlordiazepoxid, lorazepam, oxazepam, prazepam  |
| Uricostatics   | Allopurinol, colchicine, probenecid, tiopronin  |

**Table 3. Diagnostics: laboratory screening, diverse approaches and investigations**

|   |  |
|---|--|
| <b>Chronic pruritus: first-step lab screening</b> | <ul style="list-style-type: none"> <li>• Differential blood cell count, erythrocyte sedimentation rate (ESR)</li> <li>• Creatinine, urea</li> <li>• Transaminases (ASAT,ALAT), alkaline phosphatase, gamma-glutamyltransferase (γ-GT)</li> <li>• Lactate dehydrogenase (LDH)</li> <li>• TSH</li> <li>• Glucose</li> <li>• Ferritin, C-reactive protein (CRP)</li> <li>• Age &gt; 40 y: stool occult blood</li> </ul> |
| <b>Chronic pruritus: further investigations</b>   | <ul style="list-style-type: none"> <li>• Immuno-electrophoresis</li> <li>• Hepatitis serology, cholesterol, triglycerides</li> <li>• Calcium, parathormone</li> <li>• Biopsy with DIF (mastocytosis, pemphigoid, etc.)</li> <li>• Swab for candida (mucocutaneous pruritus)</li> <li>• Urine: mast cell metabolites</li> <li>• Further imaging studies and bone marrow investigation for mastocytosis</li> </ul>     |
| <b>Chronic pruritus: approach I</b>               | <ul style="list-style-type: none"> <li>• Detailed history: preceding skin changes?</li> <li>• Weight loss, fever, night sweats, fatigue?</li> <li>• Emotional stress?</li> <li>• Medication? Drug abuse?</li> <li>• Physical examination</li> <li>• Subtle primary skin disorders: xerosis, scabies</li> <li>• Bath oil, emollient/education</li> <li>• Follow-up appointment after 2 weeks</li> </ul>               |
| <b>Chronic pruritus: approach II</b>              | <ul style="list-style-type: none"> <li>• Detailed history renewed</li> <li>• Lab screening (see above)</li> <li>• Detailed general physical examination: LN, rectal</li> <li>• Stool for parasites</li> <li>• Chest X-ray</li> <li>• Biopsy</li> <li>• Complete internist work-up, further imaging</li> <li>• Follow-up</li> </ul>   |

**Table 4. Laboratory and technical investigations in chronic pruritus (CP) due to systemic diseases**

|   |  |
|---|--|
| <b>Laboratory and technical screening-basic</b>   | Complete blood count, creatinine, urea, ASAT, ALAT, alkaline phosphatase, $\gamma$ -GT, TSH, TSH, glucose, chest X-ray, (stool test for parasites in genito-anal pruritus)   |
| <b>Metabolic and endocrine diseases</b>           |  |
| <b>Renal insufficiency</b>                        | Lab I: Creatinine (and urea for elderly)<br>Lab II: Calcium, phosphate, parathormone, $\text{HCO}_3$ , urinalysis with urine protein concentration. ANA, anti-ds-DNA-Ab, ANCA, anti-GBM-Ab, etc.<br>Tech: Sonography of the kidneys, CT or MRI   |
| <b>Liver diseases with or without cholestasis</b> | Lab I: ALAT, ASAT, $\gamma$ -GT, alkaline phosphatase, HBV-, HCV-serology<br>Lab II: Bilirubin, LDH, antimitochondrial antibodies (AMA), anti-smooth muscle Ab (SMA), antiactin Ab, ANA, ANCA<br>Tech: sonography of the liver, CT or MRT, [magnetic resonance cholangiogram (MRC) or endoscopic retrograde cholangiogram (ERC) to rule out primary sclerosing cholangitis]            |
| <b>Hyperparathyroidism</b>                        | Lab II: Only serum-calcium is elevated<br>Calcium, parathormone phosphate, vitamin D (1,25-Vit D, 25-Vit D)<br>Tech: sonography of the parathyroid glands, scintigraphy, MRI   |
| <b>Hyper- and hypothyroidism</b>                  | Lab I: TSH<br>Lab II: fT3, fT4, thyroid peroxidase antibody; thyroglobulin antibody; thyroid stimulating hormone receptor antibody.Tech: Sonography of thyroid gland   |
| <b>Anaemia</b>                                    | Lab I: Complete blood count including MCV and MCHC, LDH, ferritin<br>Lab II: Reticulocytes, haptoglobin, vitamin B12, folic acid.<br>Lab II: Bone marrow aspiration  |
| <b>Iron deficiency</b>                            | Lab I: Ferritin<br>Lab II: Serum iron, transferrin, transferrin saturation (TSAT). stool occult blood.   |
| <b>Malabsorption</b>                              | Lab tests only in case of typical history (known pancreatic disease, history of intestinal surgery) or symptoms such as chronic diarrhoea or steatorrhoea and weight loss.<br>Lab II: Serum protein and serum albumin, gliadin antibody<br>Vitamin A (hyperkeratosis due to vitamin A deficiency), vitamin B12 (neuropathy due to vitamin B deficiency)<br>Tech: endoscopy with biopsy |

|  |  |
|--|--|
| <b>Other diseases</b>                        |  |
| <b>Pruritus of the elderly</b>               | Lab I: Differential blood count, creatinine, urea, estimated glomerular filtration rate (eGFR), ALAT, ASAT, alkaline phosphatase, TSH  |
| <b>Infectious diseases</b>                   | In the case of clinical suspicion due to history:<br>HIV antibodies,<br>In the case of clinical suspicion due to history and/or when eosinophilia was found in differentiated blood count:<br>Stool culture and microscopic examination for parasites  |
| <b>Haematological disorders</b>              | <p><b>Polycythemia vera</b><br/>Lab I: Blood count (elevated haematocrit and haemoglobin, increase of red blood cells, leukocytosis, thrombocytosis), ESR<br/>Lab II: To rule out secondary erythrocytosis: erythropoietin (EPO), JAK2 V617F<br/>Lab III: Bone marrow<br/>Tech: Abdominal sonography, CT or MRI</p> <p><b>Lymphoma</b><br/>Lab I: Blood count, ESR<br/>Lab II: Bone marrow, flow cytometry<br/>Tech: Sonography, thoracoabdominal CT or MRI</p>      |
| <b>Neurological diseases</b>                 | <p>In the case of suspected neurological disorder: Lumbar puncture and MRI</p> <p><b>Multiple sclerosis</b><br/>Lab : Cerebrospinal fluid analysis (oligoclonal bands?)<br/>Tech: MRI (CT) of brain</p> <p><b>Brain tumours</b><br/>Lab: Cerebrospinal fluid analysis with histopathology<br/>Tech: MRI (CT) of brain</p> <p><b>Notalgia paraesthetica</b><br/>MRI of thoracic spine</p> <p><b>Brachioradial pruritus</b><br/>MRI of thoracic and cervical spine</p> |
| <b>Psychiatric or psychosomatic diseases</b> | Psychiatric assessment, with short questionnaire for depressive and anxiety disorders  |
| <b>Pregnancy with or without cholestasis</b> | <p>Lab I: ASAT, ALAT, AP, <math>\gamma</math>-GT<br/>Lab II: Bile acids, bilirubin, serology for HAV, HBV, HCV, EBV and CMV, autoimmune screen for chronic active hepatitis and primary biliary cirrhosis (anti-smooth muscle and antimitochondrial antibodies) (Girling 2006)<br/>Tech: liver ultrasound</p>  |
| <b>Drug induced pruritus</b>                 | Lab I: $\gamma$ -GT, AP, bilirubin, AST; ALT, LDH. Skin biopsy in the case of HES exposure (electron microscopy)   |

Fig. 1. Diagnostic algorithm



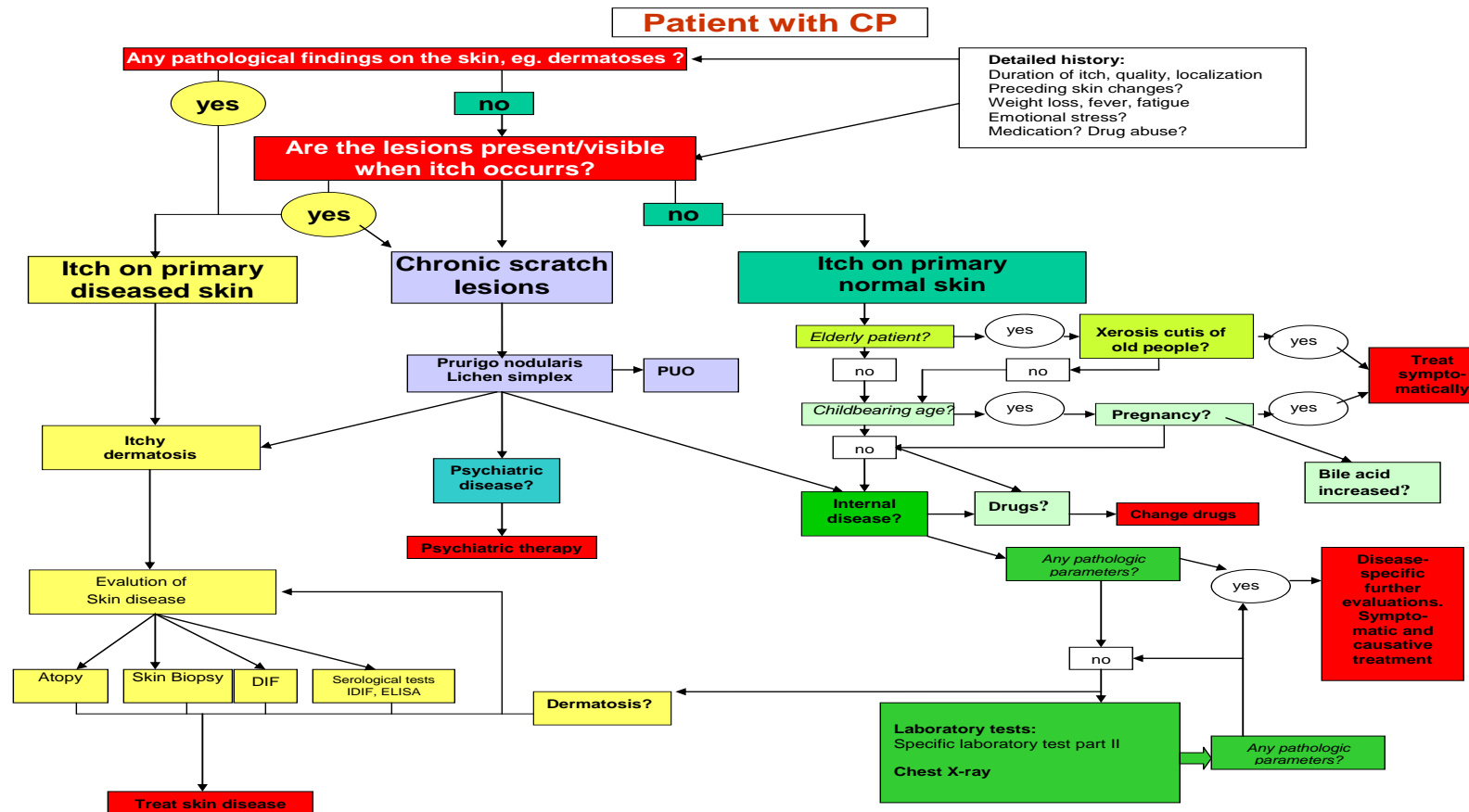

**Table 5. General measures for treating chronic pruritus (CP)**

|                       |  |
|-----------------------|--|
| Application of:       | Soft clothing permeable to air, e.g. cotton. Dress in layers to avoid sweating   |
|                       | Low room temperature at night  |
|                       | Mild, non-alkaline, perfume-free soaps, moisturizing syndets and shower/bath oils  |
|                       | Skin moisturizer on a daily basis, especially after showering and bathing. Emollients, especially creams/lotions/gels with, e.g. urea (5%–10%), glycerol (20%), camphor (2%), menthol (1%), pramoxine (1%), polidocanol (2%–10%) |
|                       | Luke-warm water, bath (max 20 min), possibly adding oatmeal or potassium permanganate<br>skin dry after bathing  |
| Avoidance of          | Cooling wet or fat-moist wraps   |
|                       | Factors that can contribute to dry skin, such as dry climate, sauna, alcoholic compresses, frequent washing and bathing  |
|                       | Excitement, strain, negative stress  |
|                       | Very hot and spicy foods, large amounts of hot drinks and alcohol  |
| Relaxation techniques | Contact with allergenic and irritant substances (e.g. fragrances, preservatives and surfactants)   |
|                       |  |
| Education             | Autogenic training, relaxation therapy, psychosocial education   |
|                       | Educational training programs for coping with the vicious itch-scratch-itch cycle (Staab, D 2006, Weisshaar, Diepgen et al. 2008, Bathe, Mattered et al. 2009)   |

**Table 6. Therapeutic options in CKD-associated pruritus**

| <b>Therapeutic options in renal pruritus</b>      |  |
|---|--|
| <i>Antipruritic effects in controlled studies</i> | <ul style="list-style-type: none"> <li>- Activated charcoal 6g/day (Bernhard 1994)</li> <li>- Gabapentin 300 mg 3x/week postdialysis (Gunal, Ozalp et al. 2004), pregabalin 50 mg/every other day (Foroutan, Etminan et al. 2017)</li> <li>- Gamma-linolenic acid cream 3x/day (Chen, Chiu et al. 2006)</li> <li>- Capsaicin 3-5x/day (Breneman, Cardone et al. 1992, Tarng, Cho et al. 1996)</li> <li>- UVB phototherapy (Gilchrest, Rowe et al. 1979)</li> <li>- Acupuncture at the Quchi (LI11) acupoint (Che-Yi, Wen et al. 2005)</li> <li>- Nalfurafine intravenously postdialysis (Wikstrom, Gellert et al. 2005)</li> <li>- Thalidomide 100 mg/day (Silva, Viana et al. 1994)</li> <li>- Montelukast 10 mg/day (Mahmudpour, Roozbeh et al. 2017)</li> </ul> |
| <i>Equivocal effects in controlled studies</i>    | <ul style="list-style-type: none"> <li>- Naltrexone 50 mg/day (Peer, Kivity et al. 1996, Pauli-Magnus, Mikus et al. 2000)</li> <li>- Ondansetron 8 mg orally or i.v. (Ashmore, Jones et al. 2000, Murphy, Reaich et al. 2003)</li> </ul>   |
| <i>Antipruritic effects in case reports</i>       | <ul style="list-style-type: none"> <li>- Cholestyramine (Bernhard 1994)</li> <li>- Tacrolimus ointment 2x/d (Pauli-Magnus, Klumpp et al. 2000, Kuypers, Claes et al. 2004)</li> <li>- Cream containing structured physiological lipids with endocannabinoids (Szepietowski, Szepietowski et al. 2005)</li> <li>- Mirtazapine (Davis, Frandsen et al. 2003)</li> <li>- Cromolyn sodium (Rosner 2006)</li> <li>- Erythropoetin 36 IU/kg body weight 3x/week (De Marchi, Cecchin et al. 1992)</li> <li>- Lidocaine 200 mg i.v./d (Bernhard 1994)</li> <li>- Ketotifen 1-2 mg/d (Francos, Kauh et al. 1991)</li> </ul>   |

**Table 7. Therapeutic options in hepatic and cholestatic pruritus**

| <b>Therapeutic options in hepatic and cholestatic pruritus</b> |   |
|--|---|
| <i>Antipruritic effects in controlled studies</i>              | <ul style="list-style-type: none"> <li>• Cholestyramine 4-16 g/day (not in primarily biliary cirrhosis!) (Bergasa, Mehlman et al. 2000)</li> <li>• Ursodesoxycholic acid 13-15 mg/kg/day (Goulis, Leandro et al. 1999, Kong, Kong et al. 2016)</li> <li>• Rifampicin 300-600 mg/day (Ghent and Carruthers 1988); Kremer, van Dijk 2012)</li> <li>• Naltrexone 50 mg/d (Wolfhagen, Sternieri et al. 1997, Terg, Coronel et al. 2002)</li> <li>• Naloxone 0,2 µg/kg KG/min (Bergasa, Alling et al. 1995)</li> <li>• Nalmefene 20 mg 2x/day (Bergasa, Alling et al. 1999)</li> <li>• Sertraline 75-100 mg/day (Mayo, Handem et al. 2007)</li> <li>• Thalidomide 100 mg/day (McCormick, Scott et al. 1994)</li> </ul>   |
| <i>Equivocal effects in controlled studies</i>                 | <ul style="list-style-type: none"> <li>• Ondansetron 4 mg or 8 mg i.v. or 8 mg orally (Schworer and Ramadori 1993, O'Donohue, Haigh et al. 1997, Muller, Pongratz et al. 1998)</li> <li>• In PBC: bezafibrate 400 mg/day in combination with ursodesoxycholic acid (Yin, Li et al. 2015, Corpechot, Chazouillères et al. 2018)</li> </ul>   |
| <i>Antipruritic effects in case reports</i>                    | <ul style="list-style-type: none"> <li>• PBC: Nalfurafine (Yagi, Tanaka et al. 2018)</li> <li>• Phenobarbital 2-5 mg/kg KG/day (Raiford 1995)</li> <li>• Stanazolol 5 mg/day (Walt, Daneshmend et al. 1988)</li> <li>• Paroxetine (Kraut 2017)</li> <li>• Phototherapy: UVA, UVB (Fleischer 2000)</li> <li>• Bright light therapy (10.000 Lux) reflected toward the eyes up to 60 min twice/day (Bergasa, Link et al. 2001)</li> <li>• Etanercept 25 mg sc. 2x/week (Epstein and Kaplan 2004)</li> <li>• Nasobiliary drainage (Appleby, Hutchinson et al. 2015)</li> <li>• Plasma perfusion (Fleischer 2000)</li> <li>• Extracorporeal albumin dialysis with Molecular Adsorbent Recirculating System (MARS) (Doria, Mandala et al. 2003, Mullhaupt,</li> </ul> |



|  |  |
|--|--|
|  | <p>Kullak-Ublick et al. 2003, Bellmann, Feistritzer et al. 2004, Bellmann, Graziadei et al. 2004, Acevedo Ribo, Moreno Planas et al. 2005, Montero, Pozo et al. 2006)</p> <ul style="list-style-type: none"> <li>• Liver transplantation (Neuberger 2003)</li> </ul> |
|--|--|

**Table 8.** Antipruritic therapy of atopic dermatitis (AD)

| Antipruritic therapy of atopic dermatitis (Wollenberg, Oranje et al. 2016) and Weollenberg 2018, part I and part II |   |
|---|---|
| <i>Antipruritic effects confirmed in controlled studies:</i>  | <ul style="list-style-type: none"> <li>• Glucocorticosteroids (topical and oral)</li> <li>• Cyclosporin A</li> <li>• Mycophenolate mofetil (MMF 2 g/day or EC-MPS 1440 mg/day) *</li> <li>• Dupilimab (Simpson, Bieber et al. 2016) (300 mg /weekly or /2 weeks)</li> <li>• Tacrolimus ointment (2x/d)</li> <li>• Pimecrolimus cream (2x/d)</li> <li>• Proactive therapy with steroids and tacrolimus ointments (2x/week)</li> <li>• Naltrexone 50 mg/d (Brune, Metze et al. 2004, Malekzad, Arbabi et al. 2009)</li> </ul> |
| <i>Equivocal results:</i>   | <ul style="list-style-type: none"> <li>• Antihistamines (topical and systemic)</li> <li>• Allergen-specific immunotherapy (ASIT)</li> <li>• Azathioprine (2–5 mg/kg/day, starting dose 50 mg/day)</li> <li>• Methotrexate (5–25 mg 1x/week)</li> <li>• Apremilast (20–30 mg 2x/day; dosage from BNF)</li> <li>• Interferon gamma, i.c.</li> </ul>   |
| <i>Antipruritic effects shown in case reports:</i>  | <ul style="list-style-type: none"> <li>• Intravenous immunoglobulins (IVIG)</li> <li>• UVA1-/UVB 311 nm / PUVA therapy</li> <li>• Leukotriene antagonists (e.g. zafirlukast/montelukast)</li> <li>• Capsaicin (3-5x/d)</li> <li>• Immunoabsorption</li> <li>• Anti-TNF<math>\alpha</math> therapy (infliximab 10 mg/kg for 7 cycles)</li> <li>• Omalizumab (150 mg for 10 cycles)</li> <li>• Combination omalizumab with IVIG or rituximab</li> </ul>   |

**Table 9. Therapeutic options in polycythaemia vera**

| <b>Therapeutic options in polycythaemia vera</b> |   |
|--|---|
| <i>Effects shown in case reports</i>             | <ul style="list-style-type: none"> <li>• Paroxetine 20mg/d (Diehn and Tefferi 2001, Tefferi and Fonseca 2002)</li> <li>• Hydroxyzine (Diehn and Tefferi 2001)</li> <li>• Fluoxetine 10mg/d (Tefferi and Fonseca 2002)</li> <li>• Aspirin (Fjellner and Hagermark 1979)</li> <li>• Cimetidine 900mg/d (Easton and Galbraith 1978, Weick, Donovan et al. 1982)</li> <li>• Pizotifen 0.5mg 3x/d (Fitzsimons, Dagg et al. 1981)</li> <li>• Cholestyramine (Chanarin and Szur 1975)</li> <li>• Ultraviolet B phototherapy (Baldo, Sammarco et al. 2002)</li> <li>• Photochemotherapy (PUVA) (Swierlick 1985, Jeanmougin, Rain et al. 1996)</li> <li>• Transcutaneous electrical nerve stimulation (Tinegate and McLelland 2002)</li> <li>• Interferon-alpha (de Wolf, Hendriks et al. 1991, Finelli, Gugliotta et al. 1993, Muller, de Wolf et al. 1995, Taylor, Dolan et al. 1996)</li> </ul> |

**Table 10: Therapeutic options in Aquagenic Pruritus**

|  |   |  |  |  |  |
|--|---|--|--|--|--|
|  | <table border="1"> <tr> <td data-bbox="295 235 810 1960"> <p><i>Effects confirmed in case reports</i><br/>(Steinman and Greaves 1985,<br/>Wolf and Krakowski 1988,<br/>Shelley and Shelley 1998)</p> </td><td data-bbox="810 235 1358 1960"> <ul style="list-style-type: none"> <li>• Topical capsaicin 0,025%-1% thrice/d for 4 weeks</li> <li>• Glycerol trinitrate topically 2%</li> <li>• Transdermal application of scopulamin, topically 3% or 9%</li> <li>• Baths with sodium bicarbonate (0.5-1 kg/bath)</li> <li>• Bath and systemic PUVA, UVB, UVA + NB-UVB (Menage, Norris et al. 1993, Jahn, von Kobyletzki et al. 1997, Martinez-Escribano, Quecedo et al. 1997, Xifra, Carrascosa et al. 2005, Koh and Chong 2009)</li> <li>• Propranolol 10 to 80 mg/d (Nosbaum, Pecquet et al. 2011)</li> <li>• Atenolol 25mg/d (Cao, Yong et al. 2015)</li> <li>• Clonidine 0.1 mg twice/d</li> <li>• Astemizol 10 mg/d</li> <li>• Ibuprofen (prior to bathing)</li> <li>• Pregabalin 150-300 mg/day</li> <li>• Antihistamines, e. g. hydroxyzine 25 mg/d, chlorpheniramin 8 mg/d, cetirizine, loratadine, fexofenadine, terfinadine</li> <li>• H2-blockers: cimetidine 900 mg/d</li> <li>• Opioid receptor antagonists, e. g. naltrexone 25–50 mg/d (Phan, Bernhard et al. 2010)</li> <li>• Selective serotonin reuptake inhibitors, e. g. paroxetine 20 mg/d, fluoxetine 10 mg/d</li> <li>• Interferon-alpha 2b 5x 3 mil IE 1st week, 3x3 mil IE 2nd – 4th week</li> </ul> </td></tr> <tr> <td data-bbox="295 1960 810 2029"> <p><i>Effects confirmed in RCT</i></p> </td><td data-bbox="810 1960 1358 2029"> <ul style="list-style-type: none"> <li>• Acetylic salicylic acid 300–500 mg/day</li> </ul> </td></tr> </table> | <p><i>Effects confirmed in case reports</i><br/>(Steinman and Greaves 1985,<br/>Wolf and Krakowski 1988,<br/>Shelley and Shelley 1998)</p> | <ul style="list-style-type: none"> <li>• Topical capsaicin 0,025%-1% thrice/d for 4 weeks</li> <li>• Glycerol trinitrate topically 2%</li> <li>• Transdermal application of scopulamin, topically 3% or 9%</li> <li>• Baths with sodium bicarbonate (0.5-1 kg/bath)</li> <li>• Bath and systemic PUVA, UVB, UVA + NB-UVB (Menage, Norris et al. 1993, Jahn, von Kobyletzki et al. 1997, Martinez-Escribano, Quecedo et al. 1997, Xifra, Carrascosa et al. 2005, Koh and Chong 2009)</li> <li>• Propranolol 10 to 80 mg/d (Nosbaum, Pecquet et al. 2011)</li> <li>• Atenolol 25mg/d (Cao, Yong et al. 2015)</li> <li>• Clonidine 0.1 mg twice/d</li> <li>• Astemizol 10 mg/d</li> <li>• Ibuprofen (prior to bathing)</li> <li>• Pregabalin 150-300 mg/day</li> <li>• Antihistamines, e. g. hydroxyzine 25 mg/d, chlorpheniramin 8 mg/d, cetirizine, loratadine, fexofenadine, terfinadine</li> <li>• H2-blockers: cimetidine 900 mg/d</li> <li>• Opioid receptor antagonists, e. g. naltrexone 25–50 mg/d (Phan, Bernhard et al. 2010)</li> <li>• Selective serotonin reuptake inhibitors, e. g. paroxetine 20 mg/d, fluoxetine 10 mg/d</li> <li>• Interferon-alpha 2b 5x 3 mil IE 1st week, 3x3 mil IE 2nd – 4th week</li> </ul> | <p><i>Effects confirmed in RCT</i></p> | <ul style="list-style-type: none"> <li>• Acetylic salicylic acid 300–500 mg/day</li> </ul> |
| <p><i>Effects confirmed in case reports</i><br/>(Steinman and Greaves 1985,<br/>Wolf and Krakowski 1988,<br/>Shelley and Shelley 1998)</p> | <ul style="list-style-type: none"> <li>• Topical capsaicin 0,025%-1% thrice/d for 4 weeks</li> <li>• Glycerol trinitrate topically 2%</li> <li>• Transdermal application of scopulamin, topically 3% or 9%</li> <li>• Baths with sodium bicarbonate (0.5-1 kg/bath)</li> <li>• Bath and systemic PUVA, UVB, UVA + NB-UVB (Menage, Norris et al. 1993, Jahn, von Kobyletzki et al. 1997, Martinez-Escribano, Quecedo et al. 1997, Xifra, Carrascosa et al. 2005, Koh and Chong 2009)</li> <li>• Propranolol 10 to 80 mg/d (Nosbaum, Pecquet et al. 2011)</li> <li>• Atenolol 25mg/d (Cao, Yong et al. 2015)</li> <li>• Clonidine 0.1 mg twice/d</li> <li>• Astemizol 10 mg/d</li> <li>• Ibuprofen (prior to bathing)</li> <li>• Pregabalin 150-300 mg/day</li> <li>• Antihistamines, e. g. hydroxyzine 25 mg/d, chlorpheniramin 8 mg/d, cetirizine, loratadine, fexofenadine, terfinadine</li> <li>• H2-blockers: cimetidine 900 mg/d</li> <li>• Opioid receptor antagonists, e. g. naltrexone 25–50 mg/d (Phan, Bernhard et al. 2010)</li> <li>• Selective serotonin reuptake inhibitors, e. g. paroxetine 20 mg/d, fluoxetine 10 mg/d</li> <li>• Interferon-alpha 2b 5x 3 mil IE 1st week, 3x3 mil IE 2nd – 4th week</li> </ul>  |  |  |  |  |
| <p><i>Effects confirmed in RCT</i></p>   | <ul style="list-style-type: none"> <li>• Acetylic salicylic acid 300–500 mg/day</li> </ul>  |  |  |  |  |

**Table 11. Stepwise symptomatic-therapeutic approach in chronic pruritus (> 6 weeks)**

|  | Therapy  |
|--|--|
| <b>Step 1</b>                              | <ul style="list-style-type: none"> <li>• General therapeutic measures <b>(Table 5)</b>, especially basic therapy with moisturisers</li> <li>• Initial symptomatic therapy: systemic H1 antihistaminics*, topical corticosteroids</li> </ul>  |
| <b>Step 2</b>                              | <ul style="list-style-type: none"> <li>• Symptomatic causative-adapted therapy <b>(Tables 6–10)</b> if origin is unknown</li> </ul>  |
| <b>Step 3</b>                              | <ul style="list-style-type: none"> <li>• <u>In pruritus of unknown origin or therapy refractory cases in step 2:</u><br/>symptomatic topical therapy, especially in localised forms with, e. g. calcineurin inhibitors, cannabinoid agonists, capsaicin<br/>and/or systemic therapy with gabapentin or pregabalin, antidepressants (doxepin, mirtazapine, paroxetine), UV phototherapy, naltrexone, immunosuppressants (cyclosporine)</li> </ul>                           |
| <b>Concomitant treatment in every step</b> | <ul style="list-style-type: none"> <li>• Diagnostics and treatment of underlying disease</li> <li>• General therapeutic measures <b>(Table 5)</b></li> <li>• <b><u>In sleep disorders:</u> sedative H1-antihistaminics, tranquilisers, tricyclic antidepressants or neuroleptics</b></li> <li>• <u>Psychosomatic care</u>, behavioural therapy for scratch behaviour</li> <li>• <u>In erosive scratch lesions:</u> topical antiseptics, topical corticosteroids</li> </ul> |

\*There is no evidence for the following diagnoses: cholestatic pruritus, nephrogenic pruritus.

## 8 References

- Acevedo Ribo, M., J. M. Moreno Planas, C. Sanz Moreno, E. E. Rubio Gonzalez, E. Rubio Gonzalez, E. Boullosa Grana, V. Sanchez-Turron, D. Sanz Guajardo and V. Cuervas-Mons (2005). "Therapy of intractable pruritus with MARS." Transplant Proc 37(3): 1480-1481.
- Ada, S., D. Seckin, I. Budakoglu and F. N. Ozdemir (2005). "Treatment of uremic pruritus with narrowband ultraviolet B phototherapy: an open pilot study." J Am Acad Dermatol 53(1): 149-151.
- Adams, S. (1989). "Iron deficiency, serum ferritin, generalized pruritus and systemic disease: a case control study." Br J Dermatol 121(s34): 15.
- Adreev, V. C. and I. Petkov (1975). "Skin manifestations associated with tumours of the brain." Br J Dermatol 92(6): 675-678.
- Afifi, Y., F. Aubin, E. Puzenat, A. Degouy, D. Aubrion, B. Hassam and P. Humbert (2004). "[Pruritus sine materia: a prospective study of 95 patients]." Rev Med Interne 25(7): 490-493.
- Aguilar-Bernier, M., J. Bassas-Vila, C. Sanz-Munoz and A. Miranda-Romero (2005). "Successful treatment of pruritus with topical tacrolimus in a patient with primary biliary cirrhosis." Br J Dermatol 152(4): 808-809.
- Albares, M. P., I. Betlloch, J. Guijarro, G. Vergara, J. C. Pascual and R. Botella (2003). "Severe pruritus in a haemodialysed patient: dramatic improvement with granisetron." Br J Dermatol 148(2): 376-377.
- Ambros-Rudolph, C. M., R. R. Mullegger, S. A. Vaughan-Jones, H. Kerl and M. M. Black (2006). "The specific dermatoses of pregnancy revisited and reclassified: results of a retrospective two-center study on 505 pregnant patients." J Am Acad Dermatol 54(3): 395-404.
- Amirkhanlou, S., A. Rashedi, J. Taherian, A. A. Hafezi and S. Parsaei (2016). "Comparison of Gabapentin and Ketotifen in Treatment of Uremic Pruritus in Hemodialysis Patients." Pak J Med Sci 32(1): 22-26.
- Andrews, P. A., V. Quan and C. S. Ogg (1995). "Ondansetron for symptomatic relief in terminal uraemia." Nephrol Dial Transplant 10(1): 140.
- Ang-Tiu, C. U., C. F. Meghrajani and C. C. Maano (2012). "Pimecrolimus 1% cream for the treatment of seborrheic dermatitis: a systematic review of randomized controlled trials." Expert Rev Clin Pharmacol 5(1): 91-97.
- Aperis, G., C. Paliouras, A. Zervos, A. Arvanitis and P. Alivanis (2010). "The use of pregabalin in the treatment of uraemic pruritus in haemodialysis patients." J Ren Care 36(4): 180-185.
- Apfelbacher, C. J., E. J. van Zuuren, Z. Fedorowicz, A. Jupiter, U. Matterne and E. Weissshaar (2013). "Oral H1 antihistamines as monotherapy for eczema." Cochrane Database Syst Rev 2: CD007770.
- Appleby, V. J., J. M. Hutchinson and M. H. Davies (2015). "Safety and efficacy of long-term nasobiliary drainage to treat intractable pruritus in cholestatic liver disease." Frontline Gastroenterol 6(4): 252-254.
- Argoff, C. E., N. Katz and M. Backonja (2004). "Treatment of postherpetic neuralgia: a review of therapeutic options." J Pain Symptom Manage 28(4): 396-411.
- Arnold, L. M., M. B. Auchenbach and S. L. McElroy (2001). "Psychogenic excoriation. Clinical features, proposed diagnostic criteria, epidemiology and approaches to treatment." CNS Drugs 15(5): 351-359.
- Arrese, J. E., L. Dominguez-Soto, M. T. Hojyo-Tomoka, E. Vega-Memije, R. Cortes-Franco, E. Guevara and G. E. Pierard (2001). "Effectors of inflammation in actinic prurigo." J Am Acad Dermatol 44(6): 957-961.
- Ashmore, S. D., C. H. Jones, C. G. Newstead, M. J. Daly and H. Chrystyn (2000). "Ondansetron therapy for uremic pruritus in hemodialysis patients." Am J Kidney Dis 35(5): 827-831.
- Avgerinou, G., D.-K. Papafragkaki, A. Nasiopoulou, A. Arapaki, A. Katsambas and P. G. Stavropoulos (2012). "Effectiveness of topical calcineurin inhibitors as monotherapy or in combination with hydroxychloroquine in cutaneous lupus erythematosus." J Eur Acad Dermatol Venereol 26: 762-767.
- Badiee Aval, S., Y. Ravanshad, A. Azarfar, H. Mehrad-Majd, S. Torabi and S. Ravanshad (2018). "A Systematic Review and Meta-analysis of Using Acupuncture and Acupressure for Uremic Pruritus." Iran J Kidney Dis 12(2): 78-83.
- Balaskas, E. V., G. I. Bamihas, M. Karamouzis, G. Voyiatzis and A. Tourkantonis (1998). "Histamine and serotonin in uremic pruritus: effect of ondansetron in CAPD-pruritic patients." Nephron 78(4): 395-402.

Baldo, A., E. Sammarco, R. Plaitano, V. Martinelli and Monfrecola (2002). "Narrowband (TL-01) ultraviolet B phototherapy for pruritus in polycythaemia vera." Br J Dermatol 147(5): 979-981.

Baltas, E., Z. Csoma, L. Bodai, F. Ignacz, A. Dobozy and L. Kemeny (2006). "Treatment of atopic dermatitis with the xenon chloride excimer laser." J Eur Acad Dermatol Venereol 20(6): 657-660.

Banerji, D., R. Fox, M. Seleznick and R. Lockey (1988). "Controlled antipruritic trial of nalmefene in chronic urticaria and atopic dermatitis." J Allergy Clin Immunol 81: 252 (Abstr.).

Bathe, A., U. Matterne, M. Dewald, T. Grande and E. Weisshaar (2009). "Educational multidisciplinary training programme for patients with chronic pruritus." Acta Derm Venereol 89(5): 498-501.

Bauer, M., R. Schwameis, T. Scherzer, I. Lang-Zwosta, K. Nishino and M. Zeitlinger (2015). "A double-blind, randomized clinical study to determine the efficacy of benzocaine 10% on histamine-induced pruritus and UVB-light induced slight sunburn pain." J Dermatolog Treat 26(4): 367-372.

Beauregard, S. and B. A. Gilchrest (1987). "A survey of skin problems and skin care regimens in the elderly." Arch Dermatol 123(12): 1638-1643.

Belgrade, M. J., L. M. Solomon and E. A. Lichter (1984). "Effect of acupuncture on experimentally induced itch." Acta Derm Venereol 64: 129-133.

Bellmann, R., C. Feistritzer, H. Zoller, I. W. Graziadei, H. Schwaighofer, A. Propst, C. J. Wiedermann and M. Joannidis (2004). "Treatment of intractable pruritus in drug induced cholestasis with albumin dialysis: a report of two cases." ASAIO J 50(4): 387-391.

Bellmann, R., I. W. Graziadei, C. Feistritzer, H. Schwaighofer, F. Stellaard, E. Sturm, C. J. Wiedermann and M. Joannidis (2004). "Treatment of refractory cholestatic pruritus after liver transplantation with albumin dialysis." Liver Transpl 10(1): 107-114.

Belloni Fortina, A. and E. Fontana (2014). "Update on antihistamine treatment for chronic urticaria in children." Curr Treat Options Allergy 1: 287.

Bergasa, N. V. (2005). "The pruritus of cholestasis." J Hepatol 43(6): 1078-1088.

Bergasa, N. V., D. W. Alling, T. L. Talbot, M. G. Swain, C. Yurdaydin, M. L. Turner, J. M. Schmitt, E. C. Walker and E. A. Jones (1995). "Effects of naloxone infusions in patients with the pruritus of cholestasis. A double-blind, randomized, controlled trial." Ann Intern Med 123(3): 161-167.

Bergasa, N. V., D. W. Alling, T. L. Talbot, M. C. Wells and E. A. Jones (1999). "Oral nalmefene therapy reduces scratching activity due to the pruritus of cholestasis: a controlled study." J Am Acad Dermatol 41(3 Pt 1): 431-434.

Bergasa, N. V., M. J. Link, M. Keogh, G. Yaroslavsky, R. N. Rosenthal and M. McGee (2001). "Pilot study of bright-light therapy reflected toward the eyes for the pruritus of chronic liver disease." Am J Gastroenterol 96(5): 1563-1570.

Bergasa, N. V., M. McGee, I. H. Ginsburg and D. Engler (2006). "Gabapentin in patients with the pruritus of cholestasis: a double-blind, randomized, placebo-controlled trial." Hepatology 44(5): 1317-1323.

Bergasa, N. V., J. K. Mehlman and E. A. Jones (2000). "Pruritus and fatigue in primary biliary cirrhosis." Baillieres Best Pract Res Clin Gastroenterol 14(4): 643-655.

Bergasa, N. V., J. M. Schmitt, T. L. Talbot, D. W. Alling, M. G. Swain, M. L. Turner, J. B. Jenkins and E. A. Jones (1998). "Open-label trial of oral nalmefene therapy for the pruritus of cholestasis." Hepatology 27(3): 679-684.

Bergasa, N. V., T. L. Talbot, D. W. Alling, J. M. Schmitt, E. C. Walker, B. L. Baker, J. C. Korenman, Y. Park, J. H. Hoofnagle and E. A. Jones (1992). "A controlled trial of naloxone infusions for the pruritus of chronic cholestasis." Gastroenterology 102(2): 544-549.

Berger, T. G., M. Shive and G. M. Harper (2013). "Pruritus in the older patient: a clinical review." Jama 310: 2443-2450.

Berger, T. G. and M. Steinhoff (2011). "Pruritus and renal failure." Semin Cutan Med Surg 30(2): 99-100.

Bernhard, J. D. (1994). Itch: Mechanisms and management of pruritus. New York, McGraw-Hill.

Bernstein, J. E., L. C. Parish, M. Rapaport, M. M. Rosenbaum and H. H. Roenigk, Jr. (1986). "Effects of topically applied capsaicin on moderate and severe psoriasis vulgaris." J Am Acad Dermatol 15(3): 504-507.

Berth-Jones, J., I. Pollock, R. M. Heran, S. Lewis-Jones, M. Goodfield, C. E. Griiffiths, R. Gulati, P. McHenry, A. Abdullah, J. Ott, A. Wright, B. Walker, M. T. Stevens and A. M.

Edwards (2015). "A randomised, controlled trial of a 4% cutaneous emulsion of sodium cromoglicate in treatment of atopic dermatitis in children." J Dermatol Treat 26: 291-296.

Berth-Jones, J., S. G. Smith and R. A. Graham-Brown (1995). "Nodular prurigo responds to cyclosporin." Br J Dermatol 132(5): 795-799.

Beuers, U., A. E. Kremer, R. Bolier and R. P. Elferink (2014). "Pruritus in cholestasis: facts and fiction." Hepatology 60(1): 399-407.

Biondi, M., T. Arcangeli and R. M. Petrucci (2000). "Paroxetine in a case of psychogenic pruritus and neurotic excoriations." Psychother Psychosom 69(3): 165-166.

Blachley, J. D., D. M. Blankenship, A. Menter, T. F. Parker, 3rd and J. P. Knochel (1985). "Uremic pruritus: skin divalent ion content and response to ultraviolet phototherapy." Am J Kidney Dis 5(5): 237-241.

Bonnel, R. A., L. La Grenade, C. B. Karwoski and J. G. Beitz (2003). "Allergic contact dermatitis from topical doxepin: Food and Drug Administration's postmarketing surveillance experience." J Am Acad Dermatol 48(2): 294-296.

Booken, N., M. Heck, J. P. Nicolay, C. D. Klemke, S. Goerdts and J. Utikal (2011). "Oral aprepitant in the therapy of refractory pruritus in erythrodermic cutaneous T-cell lymphoma." Br J Dermatol 164(3): 665-667.

Borgeat, A. and H. R. Stirnemann (1999). "Ondansetron is effective to treat spinal or epidural morphine-induced pruritus." Anesthesiology 90(2): 432-436.

Bornhövd, E., W. H. C. Burgdorf and A. Wallenberg (2001). "Macrolactam immunomodulators for topical treatment of inflammatory skin diseases." J Am Acad Dermatol 45(5): 736-743.

Brasileiro, L. E. E., D. P. Dayanna Patrícia de Carvalho Barreto and E. A. Nunes (2016). "Psychotropics in different causes of itch: systematic review with controlled studies." An Bras Dermatol 9(6): 791-798.

Brenaut, E., P. Marcorelles, S. Genestet, D. Ménard and L. Misery (2015). "Pruritus: an underrecognized symptom of small-fiber neuropathies." J Am Acad Dermatol 72(2): 328-332.

Breneman, D. L., J. S. Cardone, R. F. Blumsack, R. M. Lather, E. A. Searle and V. E. Pollack (1992). "Topical capsaicin for treatment of hemodialysis-related pruritus." J Am Acad Dermatol 26(1): 91-94.

Breternitz, M., D. Kowatzki, M. Langenauer, P. Elsner and J. W. Fluhr (2008). "Placebo-controlled, double-blind, randomized, prospective study of a glycerol-based emollient on eczematous skin in atopic dermatitis: biophysical and clinical evaluation." Skin Pharmacol Physiol 21(1): 39-45.

Britt, H., Y. Pan, G. C. Miller, L. Valenti, J. Charles, S. Knox, J. Henderson, C. Bayram and C. Harrison (2004). "Presentations of 'itch' in Australian general practice." Aust Fam Physician 33(7): 488.

Brune, A., D. Metze, T. A. Luger and S. Stander (2004). "[Antipruritic therapy with the oral opioid receptor antagonist naltrexone. Open, non-placebo controlled administration in 133 patients]." Hautarzt 55(12): 1130-1136.

Brunner, W. (1995). "[Pruritus--also a challenge in internal medicine]." Schweiz Med Wochenschr 125(46): 2244-2250.

Bundy, D. G., L. F. Morawski, S. Lazorick, S. Bradbury, K. Karnachi and G. K. Suresh (2014). "Education in Quality Improvement for Pediatric Practice: an online program to teach clinicians." Acad Pediatr 14(5): 517-525.

Cacoub, P., T. Poynard, P. Ghillani, F. Charlotte, M. Olivi, J. C. Piette and P. Opolon (1999). "Extrahepatic manifestations of chronic hepatitis C. MULTIVIRC Group. Multidepartment Virus C." Arthritis Rheum 42(10): 2204-2212.

Calikoglu, E. and R. Anadolu (2002). "Management of generalized pruritus in dominant dystrophic epidermolysis bullosa using low-dose oral cyclosporin." Acta Derm Venereol 82(5): 380-382.

Canavero, S., V. Bonicalzi and B. Massa-Micon (1997). "Central neurogenic pruritus: a literature review." Acta Neurol Belg 97(4): 244-247.

Cao, T., A. A. Yong, K. B. Tan and H. L. Tey (2015). "Idiopathic aquagenic pruritus: pathogenesis and effective treatment with atenolol." Dermatol Ther 28(3): 118-121.

Caravati, C. M., Jr., D. R. Richardson, B. T. Wood and E. P. Cawley (1969). "Cutaneous manifestations of hyperthyroidism." South Med J 62(9): 1127-1130.

Carlsson, C. P. and J. Wallengren (2010). "Therapeutic and experimental therapeutic studies on acupuncture and itch: review of the literature." J Eur Acad Dermatol Venereol 24(9): 1013-1016



Cedeno-Laurent, F., E. M. Singer, M. Wysocka, B. M. Benoit, C. C. Vittorio, E. J. Kim, G. Yosipovitch and A. H. Rook (2015). "Improved pruritus correlates with lower levels of IL-31 in CTCL patients under different therapeutic modalities." Clin Immunol 158(1): 1-7.

Chan, K. Y., C. W. Li, H. Wong, T. Yip, M. L. Chan, H. W. Cheng and M. K. Sham (2013). "Use of sertraline for antihistamine-refractory uremic pruritus in renal palliative care patients." J Palliat Med 16(8): 966-970.

Chanarin, I. and L. Szur (1975). "Letter: Relief of intractable pruritus in polycythaemia rubra vera with cholestyramine." Br J Haematol 29(4): 669-670.

Che-Yi, C., C. Y. Wen, K. Min-Tsung and H. Chiu-Ching (2005). "Acupuncture in haemodialysis patients at the Quchi (LI11) acupoint for refractory uraemic pruritus." Nephrol Dial Transplant 20(9): 1912-1915.

Chen, Y. C., W. T. Chiu and M. S. Wu (2006). "Therapeutic effect of topical gamma-linolenic acid on refractory uremic pruritus." Am J Kidney Dis 48(1): 69-76.

Chi, C. C., G. Kirtschig, W. Aberer, J. P. Gabbud, J. Lipozenčić, S. Kárpáti, U. F. Haustein, F. Wojnarowska and T. Zuberbier (2017). "Updated evidence-based (S2e) European Dermatology Forum guideline on topical corticosteroids in pregnancy." J Eur Acad Dermatol Venereol 31(5): 761-773.

Chi, C. C., G. Kirtschig, M. Baldo, F. Brackenbury, F. Lewis and F. Wojnarowska (2011). "Topical interventions for genital lichen sclerosis." Cochrane Database Syst Rev(2): CD008240.

Chi, C. C., S. H. Wang, R. Mayon-White and F. Wojnarowska (2013). "Pregnancy outcomes after material exposure to topical corticosteroids. A UK population-based cohort study." JAMA Dermatol 149: 1274-1280.

Chi, C. C., W. H. Wang, F. Wojnarowska, G. Kirtschig, E. Davies and C. Bennett (2015). "Safety of topical corticosteroids in pregnancy." Cochrane Database Syst Rev (10): CD007346.

Church, M. K., K. Weller, P. Stock and M. Maurer (2011). "Chronic spontaneous urticaria in children: itching for insight." Pediatr Allergy Immunol 22: 1-8.

Clark, T. J., L. Dwarakanath and J. B. Weaver (1999). "Pruritus in pregnancy and obstetric cholestasis." Hosp Med 60(4): 254-260.

Cohen, A. D., I. D. Andrews, E. Medvedovsky, R. Peleg and D. A. Vardy (2014). "Similarities between neuropathic pruritus sites and lichen simplex chronicus sites." Isr Med Assoc J 16(2): 88-90.

Cohen, A. D., R. Masalha, E. Medvedovsky and D. A. Vardy (2003). "Brachioradial pruritus: a symptom of neuropathy." J Am Acad Dermatol 48(6): 825-828.

Corpechot, C., O. Chazouillères, A. Rousseau, A. Le Gruyer, F. Habersetzer, P. Mathurin, O. Goria, P. Potier, A. Minello, C. Silvain, A. Abergel, M. Debette-Gratien, D. Larrey, O. Roux, J. P. Bronowicki, J. Boursier, V. de Ledinghen, A. Heurgue-Berlot, E. Nguyen-Khac, F. Zoulim, I. Ollivier-Hourmand, J. P. Zarski, G. Nkontchou, S. Lemoine, L. Humbert, D. Rainteau, G. Lefèvre, L. de Chaisemartin, S. Chollet-Martin, F. Gaouar, F. H. Admane, T. Simon and R. Poupon (2018). "A Placebo-Controlled Trial of Bezafibrate in Primary Biliary Cholangitis." N Engl J Med 378(23): 2171-2181.

Craig-Muller, S. A. and J. S. Reichenberg (2015). "The Other Itch That Rashes: a Clinical and Therapeutic Approach to Pruritus and Skin Picking Disorders." Curr Allergy Asthma Rep 15(6): 31.

Curto, L., L. Carnero, D. López-Aventin, G. Traveria, G. Roura and A. M. Giménez-Arnau (2014). "Fast itch relief in an experimental model for methylprednisolone aceponate topical corticosteroid activity, based on allergic contact eczema to nickel sulphate." J Eur Acad Dermatol Venereol 28(10): 1356-1362.

Cury Martins, J., C. Martins, V. Aoki, A. F. T. Gois, H. A. Ishii and E. M. K. da Silva (2015). "Topical tacrolimus for atopic dermatitis." Cochrane Database Syst Rev(7): CD009864.

Dalgard, F., A. G. Dawn and G. Yosipovitch (2007). "Are itch and chronic pain associated in adults? Results of a large population survey in Norway." Dermatology 214(4): 305-309.

Dalgard, F., L. Lien and I. Dalen (2007). "Itch in the community: associations with psychosocial factors among adults." J Eur Acad Dermatol Venereol 21(9): 1215-1219.

Dalgard, F., A. Svensson, J. O. Holm and J. Sundby (2004). "Self-reported skin morbidity in Oslo. Associations with sociodemographic factors among adults in a cross-sectional study." Br J Dermatol 151(2): 452-457.

Daly, B. M. and S. Shuster (2000). "Antipruritic action of thalidomide." Acta Derm Venereol 80(1): 24-25.

Darsow, U., A. Wollenberg, D. Simon, A. Taieb, T. Werfel, A. Oranje, C. Gelmetti, A. Svensson, M. Deleuran, A. M. Calza, F. Giusti, J. Lubbe, S. Seidenari and J. Ring (2010).

"ETFAD/EADV eczema task force 2009 position paper on diagnosis and treatment of atopic dermatitis." J Eur Acad Dermatol Venereol 24(3): 317-328.

Davis, M. P., J. L. Frandsen, D. Walsh, S. Andresen and S. Taylor (2003). "Mirtazapine for pruritus." J Pain Symptom Manage 25(3): 288-291.

Dawn, A. and G. Yosipovitch (2006). "Treating itch in psoriasis." Dermatol Nurs 18(3): 227-233.

De Marchi, S., E. Cecchin, D. Villalta, G. Sepiacci, G. Santini and E. Bartoli (1992). "Relief of pruritus and decreases in plasma histamine concentrations during erythropoietin therapy in patients with uremia." N Engl J Med 326(15): 969-974.

de Wolf, J. T., D. W. Hendriks, R. C. Egger, M. T. Esselink, M. R. Halie and E. Vellenga (1991). "Alpha-interferon for intractable pruritus in polycythaemia vera." Lancet 337(8735): 241.

Decock, S., R. Roelandts, W. V. Steenbergen, W. Laleman, D. Cassiman, C. Verslype, J. Fevery, J. V. Pelt and F. Nevens (2012). "Cholestasis-induced pruritus treated with ultraviolet B phototherapy: an observational case series study." J Hepatol 57(3): 637-641.

Demierre, M. F. and J. Taverna (2006). "Mirtazapine and gabapentin for reducing pruritus in cutaneous T-cell lymphoma." J Am Acad Dermatol 55(3): 543-544.

Der-Petrossian, M., A. Seeber, H. Honigsmann and A. Tanew (2000). "Half-side comparison study on the efficacy of 8-methoxypsoralen bath-PUVA versus narrow-band ultraviolet B phototherapy in patients with severe chronic atopic dermatitis." Br J Dermatol 142(1): 39-43.

Derry, S., A. Sven-Rice, P. Cole, T. Tan and R. Moore (2013). "Topical capsaicin (high concentration) for chronic neuropathic pain in adults." Cochrane Database Syst Rev 28(2): CD007393.

Desai, N. S., G. B. Poindexter, Y. M. Monthrope, S. E. Bendeck, R. A. Swerlick and S. C. Chen (2008). "A pilot quality-of-life instrument for pruritus." J Am Acad Dermatol 59: 234-244.

Dhand, A. and M. J. Aminoff (2014). "The neurology of itch." Brain 137(Pt 2): 313-322.

Diehn, F. and A. Tefferi (2001). "Pruritus in polycythaemia vera: prevalence, laboratory correlates and management." Br J Haematol 115(3): 619-621.

Domagala, A., J. Szepietowski and A. Reich (2017). "Antihistamines in the treatment of pruritus in psoriasis." Adv Dermatol Allergol 34(5): 457-463.

Doria, C., L. Mandala, J. Smith, C. H. Vitale, A. Lauro, S. Gruttadauria, I. R. Marino, C. S. Foglieni, M. Magnone and V. L. Scott (2003). "Effect of molecular adsorbent recirculating system in hepatitis C virus-related intractable pruritus." Liver Transpl 9(4): 437-443.

Draeos, Z. D., L. F. Stein Gold, D. F. Murrell, M. H. Hughes and L. T. Zane (2016). "Post Hoc analysis of the effect of crisaborole topical ointment 2% on atopic dermatitis: Associated pruritus from phase 1 and 2 clinical studies." J Drugs Dermatol 15(2): 172-176.

Drake, L. A., J. D. Fallon and A. Sober (1994). "Relief of pruritus in patients with atopic dermatitis after treatment with topical doxepin cream. The Doxepin Study Group." J Am Acad Dermatol 31(4): 613-616.

Drake, L. A. and L. E. Millikan (1995). "The antipruritic effect of 5% doxepin cream in patients with eczematous dermatitis. Doxepin Study Group." Arch Dermatol 131(12): 1403-1408.

Dugas-Breit, S., P. Schopf, M. Dugas, H. Schiffli, F. Rueff and B. Przybilla (2005). "Baseline serum levels of mast cell tryptase are raised in hemodialysis patients and associated with severity of pruritus." J Dtsch Dermatol Ges 3(5): 343-347.

Duque, M. I., S. Thevarajah, Y. H. Chan, A. B. Tuttle, B. I. Freedman and G. Yosipovitch (2006). "Uremic pruritus is associated with higher kt/V and serum calcium concentration." Clin Nephrol 66(3): 184-191.

Duque, M. I., G. Yosipovitch, A. B. Fleischer, Jr., J. Willard and B. I. Freedman (2005). "Lack of efficacy of tacrolimus ointment 0.1% for treatment of hemodialysis-related pruritus: a randomized, double-blind, vehicle-controlled study." J Am Acad Dermatol 52(3 Pt 1): 519-521.

Dvorak, M., A. Watkinson, F. McGlone and R. Rukwied (2003). "Histamine induced responses are attenuated by a cannabinoid receptor agonist in human skin." Inflamm Res 52(6): 238-245.

EASL (2009). "Clinical Practice Guideline: Management of cholestatic liver disease." J Hepatol 51(2): 237-267.

Easton, P. and P. R. Galbraith (1978). "Cimetidine treatment of pruritus in polycythemia vera." N Engl J Med 299(20): 1134.

Ebata, T. (2016). "Drug-Induced Itch Management." Curr Probl Dermatol 50: 155-163.

Eberlein, B., C. Eicke, H. W. Reinhardt and J. Ring (2008). "Adjuvant treatment of atopic eczema: assessment of an emollient containing N-palmitoylethanolamine (ATOPA study)." J Eur Acad Dermatol Venereol 22(1): 73-82.

Egli, F., A. Wiecek, M. Niemöller and K. Rhyner (1988). "[Polycythemia vera: clinical aspects and course in 86 patients]." Schweiz Med Wochenschr 118(52): 1969-1975.

Ehrchen, J. and S. Stander (2008). "Pregabalin in the treatment of chronic pruritus." J Am Acad Dermatol 58(2 Suppl): S36-37.

Ellis, C. N., B. Berberian, V. I. Sulica, W. A. Dodd, M. T. Jarratt, H. I. Katz, S. Prawer, G. Krueger, I. H. Rex, Jr. and J. E. Wolf (1993). "A double-blind evaluation of topical capsaicin in pruritic psoriasis." J Am Acad Dermatol 29(3): 438-442.

Elmariah, S. B. and E. A. Lerner (2011). "Topical therapies for pruritus." Semin Cutan Med Surg 30(2): 118-126.

Engelhardt, H., R. A. Smits, R. Leurs, E. Haaksma and I. J. de Esch (2009). "A new generation of anti-histamines: Histamine H4 receptor antagonists on their way to the clinic." Curr Opin Drug Discov Devel 12: 628-643.

Epstein, M. P. and M. M. Kaplan (2004). "A pilot study of etanercept in the treatment of primary sclerosing cholangitis." Dig Dis Sci 49(1): 1-4.

Ersser, S. J., F. Cowdell, S. Latter, E. Gardiner, C. Flohr, A. R. Thompson, K. Jackson, H. Farasat, F. Ware and A. Drury (2007). "Psychological and educational interventions for atopic eczema in children." Cochrane Database Syst Rev.

Evers, A. W., P. Duller, E. M. de Jong, M. E. Otero, C. M. Verhaak, P. G. van der Valk, P. C. van de Kerkhof and F. W. Kraaijaak (2009). "Effectiveness of a multidisciplinary itch-coping training programme in adults with atopic dermatitis." Acta Derm Venereol 89(1): 57-63.

Evers, A. W. M., C. Schut, U. Gieler, S. Spillekom-van-Koulik and S. van Beugen (2016). Psychological itch management. Itch – Management in Clinical Practice. J. C. Szepietowski and E. Weisshaar. Basel, Karger. 50: 64-70.

Ferm, I., M. Sterner and J. Wallengren (2010). "Somatic and psychiatric comorbidity in patients with chronic pruritus." Acta Derm Venereol 90(4): 395-400.

Ferrandiz, C., J. M. Carrascosa, M. Just, I. Bielsa and M. Ribera (1997). "Sequential combined therapy with thalidomide and narrow-band (TL01) UVB in the treatment of prurigo nodularis." Dermatology 195(4): 359-361.

Fett, N., K. Haynes, K. J. Robert and D. J. Margolis (2014). "Five-year malignancy incidence in patients with chronic pruritus: a population-based cohort study aimed at limiting unnecessary screening practices." J Am Acad Dermatol 70: 651-658.

Finelli, C., L. Gugliotta, B. Gamberi, N. Vianelli, G. Visani and S. Tura (1993). "Relief of intractable pruritus in polycythemia vera with recombinant interferon alfa." Am J Hematol 43(4): 316-318.

Fitzsimons, E. J., J. H. Dagg and E. J. McAllister (1981). "Pruritus of polycythaemia vera: a place for pizotifen?" Br Med J (Clin Res Ed) 283(6286): 277.

Fjellner, B. and O. Hagermark (1979). "Pruritus in polycythemia vera: treatment with aspirin and possibility of platelet involvement." Acta Derm Venereol 59(6): 505-512.

Fjellner, B. and O. Hagermark (1982). "Potentiation of histamine-induced itch and flare responses in human skin by the enkephalin analogue FK-33-824, beta-endorphin and morphine." Arch Dermatol Res 274(1-2): 29-37.

Fjellner, B. and O. Hägermark (1978). "Transcutaneous nerve stimulation and itching." Acta Derm Venereol 58(2): 131-134.

Fleischer, A. B., Jr. (2000). The clinical management of itching. New York, London, Parthenon Publishing.

Fleischer, A. B., Jr. and M. Boguniewicz (2010). "An approach to pruritus in atopic dermatitis: a critical systematic review of the tacrolimus ointment literature." J Drugs Dermatol 9(5): 488-498.

Foroutan, N., A. Etminan, N. Nikvarz and M. Shojai Shahrokh Abadi (2017). "Comparison of pregabalin with doxepin in the management of uremic pruritus: a randomized single blind clinical trial." Hemodial Int 21(1): 63-71.

Francos, G. C., Y. C. Kauh, S. D. Gittlen, E. S. Schulman, A. Besarab, S. Goyal and J. F. Burke, Jr. (1991). "Elevated plasma histamine in chronic uremia. Effects of ketotifen on pruritus." Int J Dermatol 30(12): 884-889.

Frese, T., K. Herrmann and H. Sandholzer (2011). "Pruritus as reason for encounter in general practice." J Clin Med Res 3(5): 223-229.

Gaig, P., M. Olona, D. Muñoz Lejarazu, M. T. Caballero, F. J. Dominguez, S. Echechipia, J. L. Garcia Abujeta, M. A. Gonzalo, R. Lleónart, C. Martínez Cócera, A. Rodríguez and M. Ferrer (2004). "Epidemiology of urticaria in Spain." J Investig Allergol Clin Immunol 14: 214-220.

Gal-Oz, A., O. Rogowski, M. Swartzon and S. Kivity (2010). "Ethyl chloride as an antipruritic agent: a double-blind placebo-controlled prospective study." Dermatology 221(4): 373-377.

Gambichler, T., J. Hyun, A. Sommer, M. Stucker, P. Altmeyer and A. Kreuter (2006). "A randomised controlled trial on photo(chemo)therapy of subacute prurigo." Clin Exp Dermatol 31(3): 348-353.

Garritsen, F. M., M. W. Brouwer, J. Limpens and P. I. Spuls (2014). "Photo(chemo)therapy in the management of atopic dermatitis: an updated systematic review with implications for practice and research." Br J Dermatol 170(3): 501-513.

Gaspari, A. (2002). "Thalidomide neurotoxicity in dermatological patients: the next "STEP". " J Invest Dermatol 119(5): 987-988.

Ghent, C. N. and S. G. Carruthers (1988). "Treatment of pruritus in primary biliary cirrhosis with rifampin. Results of a double-blind, crossover, randomized trial." Gastroenterology 94(2): 488-493.

Ghorbani, A. R., A. Feily, A. Khalili and B. Dormanesh (2011). "Lack of efficacy of topical calcineurin inhibitor pimecrolimus 1% on pruritus of severely uremic patients: a randomized double-blind study in 60 patients." Dermatitis 22(3): 167-168.

Ghura, H. S., A. D. Patterson and A. J. Carmichael (1998). "Naltrexone in the treatment of renal itch." Br J Dermatol 139 (suppl 51): 139.

Gibson, W., B. M. Wand and N. E. O'Connell (2017). "Transcutaneous electrical nerve stimulation (TENS) for neuropathic pain in adults." Cochrane Database Syst Rev 14(9): CD011976.

Gieler, U., J. Kupfer, V. Niemeier, B. Brosig and U. Stangier (2000). "Atopic eczema prevention programs - a new therapeutic concept for secondary prevention." Dermatol Psychosom 1: 138-147.

Gilbert, H. S., R. R. Warner and L. R. Wasserman (1966). "A study of histamine in myeloproliferative disease." Blood 28(6): 795-806.

Gilchrest, B. A., J. W. Rowe, R. S. Brown, T. I. Steinman and K. A. Arndt (1977). "Relief of uremic pruritus with ultraviolet phototherapy." N Engl J Med 297(3): 136-138.

Gilchrest, B. A., J. W. Rowe, R. S. Brown, T. I. Steinman and K. A. Arndt (1979). "Ultraviolet phototherapy of uremic pruritus. Long-term results and possible mechanism of action." Ann Intern Med 91(1): 17-21.

Girling, J. C. (2006). Obstetric cholestasis. Guideline no. 43. London, Royal College of Obstetricians and Gynaecologists (RCOG).

Gokdemir, G. and T. Doruk (2011). "Treatment of generalized pruritus: comparison of narrowband ultraviolet-B with oral cetirizine." J Eur Acad Dermatol Venereol 25: 1484-1485.

Gonzalez-Estrada, A. and S. A. Geraci (2016). "Allergy medications during pregnancy." Am J Med Sci 352(3): 326-331.

Gottlieb, A. B., K. Gordon, S. Hsu, B. Elewski, L. F. Eichenfield, L. Kircik, S. Rastogi, R. Pillai and R. Israel (2018). "Improvement in itch and other psoriasis symptoms with brodalumab in phase 3 randomized controlled trials." J Eur Acad Dermatol Venereol.

Goulis, J., G. Leandro and A. K. Burroughs (1999). "Randomised controlled trials of ursodeoxycholic-acid therapy for primary biliary cirrhosis: a meta-analysis." Lancet 354(9184): 1053-1060.

Goutos, I. (2013). "Neuropathic mechanisms in the pathophysiology of burns pruritus: redefining directions for therapy and research." J Burn Care Res 34(1): 82-93.

Grattan, C. E. H. and D. H. Radia (2016). Mastocytosis. Rook's textbook of dermatology. J. B. C. Griffiths, T. Bleiker, R. Chalmers, & D. Creamer. Chichester, West Sussex; Hoboken, NJ, John Wiley & Sons Inc.

Gray, S. L., M. L. Anderson and S. e. a. Dublin (2015). "Cumulative use of strong anticholinergics and incident dementia: a prospective cohort study." JAMA Intern Med 175: 401-407.

Green, B. G. and K. L. Schoen (2007). "Thermal and nociceptive sensations from menthol and their suppression by dynamic contact." Behav Brain Res 176(2): 284-291.

Greenberg, J. H. (1995). "Allergic contact dermatitis from topical doxepin." Contact Dermatitis 33(4): 281.

Gunal, A. I., G. Ozalp, T. K. Yoldas, S. Y. Gunal, E. Kirciman and H. Celiker (2004). "Gabapentin therapy for pruritus in haemodialysis patients: a randomized, placebo-controlled, double-blind trial." Nephrol Dial Transplant 19(12): 3137-3139.

Gupta, M. A. (1995). "Evaluation and treatment of "psychogenic" pruritus and self-excoriation." J Am Acad Dermatol 32(3): 532-533.

Gutman, A. B., A. M. Kligman, J. Sciaccia and W. D. James (2005). "Soak and smear: a standard technique revisited." Arch Dermatol 141: 1556-1559.

Haider, S. A. (1977). "Treatment of atopic eczema in children: clinical trial of 10% sodium cromoglycate ointment." Br Med J 1(6076): 1570-1572.

Halvorsen, J. A. and W. Aasebø (2015). "Oral tacrolimus treatment of pruritus in prurigo nodularis." Acta Derm Venereol 95(7): 866-867.

Halvorsen, J. A., F. Dalgard, M. Thoresen, M. Thoresen, E. Bjertness and L. Lien (2009). "Itch and mental distress: a cross-sectional study among late adolescents." Acta Derm Venereol 89(1): 39-44.

Hamilton, D. V. and D. J. Gould (1985). "Generalized pruritus as a presentation of idiopathic haemochromatosis." Br J Dermatol 112(5): 629.

Hawro, T., J. W. Fluhr, V. Mengeaud, D. Redoulès, M. K. Church, M. Maurer and M. Metz (2014). "Polidocanol inhibits cowhage - but not histamine-induced itch in humans." Exp Dermatol 23(12): 922-923.

Hayani, K., M. Weiss and E. Weisshaar (2016). "Clinical Findings and Provision of Care in Haemodialysis Patients with Chronic Itch: New Results from the German Epidemiological Haemodialysis Itch Study." Acta Derm Venereol 96(3): 361-366.

He, A., S. R. Feldman and A. B. Fleischer (2018). "An assessment of the use of antihistamines in atopic dermatitis." J Amer Acad Dermatol 79(1): 92-96.

Hearn, R. M., A. C. Kerr, K. F. Rahim, J. Ferguson and R. S. Dawe (2008). "Incidence of skin cancers in 3867 patients treated with narrow-band ultraviolet B phototherapy." Br J Dermatol 159(4): 931-935.

Heisig, M., J. Salomon and J. C. Szepietowski (2012). "Chronic pruritus in an elderly patient with dementia successfully treated with paroxetine." Przegl Dermatol 99: 620-624.

Hettrick, H. H., K. O'Brien, H. Laznick, J. Sanchez, D. Gorga, W. Nagler and R. Yurt (2004). "Effect of transcutaneous electrical nerve stimulation for the management of burn pruritus: a pilot study." J Burn Care Rehabil 25(3): 236-240.

Hoare, C., A. Li Wan Po and H. Williams (2000). "Systematic review of treatments for atopic eczema." Health Technol Assess 4(37): 1-191.

Hoegl, L., M. Fichter and G. Plewig (1998). "[Inpatient behavioral medicine in chronic skin diseases]." Hautarzt 49(4): 270-275.

Holme, S. A. and A. V. Anstey (2001). "Aquagenic pruritus responding to intermittent photochemotherapy." Clin Exp Dermatol 26(1): 40-41.

Holmes, R. C. (1988). "Polymorphic eruption in pregnancy." Semin Dermatol 8: 18-22.

Hong, J., J. Buddenkotte, T. G. Berger and M. Steinhoff (2011). "Management of itch in atopic dermatitis." Semin Cutan Med Surg 30(2): 71-86.

Hoogenberg, K., R. A. Tupker, L. H. van Essen, A. J. Smit and C. G. Kallenberg (1992). "Successful treatment of ulcerating livedo reticularis with infusions of prostacyclin." Br J Dermatol 127(1): 64-66.

Hsu, M. M. and C. C. Yang (2003). "Uraemic pruritus responsive to broadband ultraviolet (UV) B therapy does not readily respond to narrowband UVB therapy." Br J Dermatol 149(4): 888-889.

Ishida, J. H., C. E. McCulloch, M. A. Steinman, B. A. Grimes and K. L. Johansen (2018). "Gabapentin and Pregabalin Use and Association with Adverse Outcomes among Hemodialysis Patients." J Am Soc Nephrol 29(7): 1970-1979.

Jabbour, S. A. (2003). "Cutaneous manifestations of endocrine disorders: a guide for dermatologists." Am J Clin Dermatol 4(5): 315-331.

Jahn, S., G. von Kobyletzki, S. Behrens, A. Röchling, P. Altmeyer and M. Kerscher (1997). "Erfolgreiche Behandlung des aquagenen Pruritus mit PUVA-Bad-Photochemotherapie." Z Hautkr 72: 821-824.

Jeanmougin, M., J. D. Rain and Y. Najean (1996). "Efficacy of photochemotherapy on severe pruritus in polycythemia vera." Ann Hematol 73(2): 91-93.

Johannesdottir, S. A., B. K. Farkas, G. R. Vinding, L. Pedersen, A. Lamberg, H. T. Sorensen and A. B. Olesen (2014). "Cancer incidence among patients with a hospital diagnosis of pruritus: a nationwide Danish cohort study." Br J Dermatol 171(4): 839-846.

Johnke, H. and H. Zachariae (1993). "Thalidomide treatment of prurigo nodularis." Ugeskr Laeger 155(38): 3028-3030.

Jones, E. A. (1999). "Relief from profound fatigue associated with chronic liver disease by long-term ondansetron therapy." Lancet 354(9176): 397.

Kalb, R. E., J. Bagel, N. J. Korman, M. G. Lebwohl, M. Young, E. J. Horn, A. S. Van Vorhees and N. P. Foundation (2009). "Treatment of intertriginous psoriasis: From the Medical Board of the National Psoriasis Foundation." J Am Acad Derm 60(1): 120-124.

Kamata, Y., M. Tominaga and K. Takamori (2016). "Itch in Atopic Dermatitis Management." Curr Probl Dermatol 50: 86-93.

Kanavy, H., J. Bahner and N. J. Korman (2012). "Treatment of refractory prurigo nodularis with lenalidomide." Arch Dermatol 148(7): 794-796.

Kanitakis, J. (2006). "Brachioradial pruritus: report of a new case responding to gabapentin." Eur J Dermatol 16(3): 311-312.

Kaplan, A., D. Ledford, M. Ashby, J. Canvin, J. L. Zazzali, E. Conner, J. Veith, N. Kamath, P. Staubach, T. Jakob, R. G. Stirling, P. Kuna, W. Berger, M. Maurer and K. Rosén (2013). "Omalizumab in patients with symptomatic chronic idiopathic/spontaneous urticaria despite standard combination therapy." J Allergy Clin Immunol 132: 101-109.

Kaplan, A. P. (1984). "Drug-induced skin disease." J Allergy Clin Immunol 74(4 Pt 2): 573-579.

Kaptanoglu, A. F. and T. Oskay (2003). "Ultraviolet B treatment for pruritus in Hodgkin's lymphoma." J Eur Acad Dermatol Venereol 17(4): 489-490.

Karppinen, A., H. Brummer-Korvenkontio, T. Reunala and I. Izquierdo (2012). "Rupatadine 10 mg in the treatment of immediate mosquito-bite allergy." J Eur Acad Dermatol Venereol 26: 919-922.

Katagiri, K. (2016). "Aspirin and loxoprofen relieve refractory pruritus in patients with prurigo nodularis." J Dermatol 43(9): 1104-1105.

Kaur, R. and V. R. Sinha (2018). "Antidepressants as antipruritic agents: A review." Eur Neuropsychopharmacol 28(3): 341-352.

Kaushik, S. B., F. B. Cerci, J. Miracle, A. Pokharel, S. C. Chen, Y. H. Chan, A. Wilkin and G. Yosipovitch (2014). "Chronic pruritus in HIV-positive patients in the southeastern United States: its prevalence and effect on quality of life." J Am Acad Dermatol 70(4): 659-664.

Keaney, T. C., T. Bhutani, P. Sivanesan, G. D. Bandow, S. B. Weinstein, L. C. Cheung, F. Malick and J. Koo (2012). "Open-label, pilot study examining sequential therapy with oral tacrolimus and topical tacrolimus for severe atopic dermatitis." J Am Acad Dermatol 67(4): 636-641.

Kibsgaard, L., B. Bay, M. Deleuran and C. Vestergaard (2015). "A retrospective consecutive case-series study on the effect of systemic treatment, length of admission time, and co-morbidities in 98 bullous pemphigoid patients admitted to a tertiary centre." Acta Derm Venereol 95(3): 307-311.

Kilic, A., U. Gul and S. Soylu (2007). "Skin findings in internal malignant diseases." Int. J Dermatol 46: 1055-1060.

Kimball, A. B., T. Luger, A. Gottlieb, L. Puig, R. Kaufmann, R. Burge, C. Y. Lin and G. Yosipovitch (2018). "Long-term Impact of Ixekizumab on Psoriasis Itch Severity: Results from a Phase III Clinical Trial and Long-term Extension." Acta Derm Venereol 98(98-102).

Kimball, A. B., T. Luger, A. Gottlieb, L. Puig, R. Kaufmann, E. Nikaï, B. Zhu, E. Edson-Heredia, H. Carlier, C. Y. Lin, O. Goldblum and G. Yosipovitch (2016). "Impact of ixekizumab on psoriasis itch severity and other psoriasis symptoms: Results from 3 phase III psoriasis clinical trials." J Am Acad Dermatol 75(6): 1156-1161.

Kimmel, M., D. M. Alscher, R. Dunst, N. Braun, C. Machleidt, T. Kiefer, C. Stulten, H. van der Kuip, C. Pauli-Magnus, U. Raub, U. Kuhlmann and T. Mettang (2006). "The role of micro-inflammation in the pathogenesis of uraemic pruritus in haemodialysis patients." Nephrol Dial Transplant 21(3): 749-755.

Kirby, B. and S. Rogers (1997). "Treatment of PUVA itch with capsaicin." Br J Dermatol 137(1): 152.

Kjellberg, F. and M. R. Tramer (2001). "Pharmacological control of opioid-induced pruritus: a quantitative systematic review of randomized trials." Eur J Anaesthesiol 18(6): 346-357.

Klejtman, T., M. Beylot-Barry, P. Joly, M. A. Richard, S. Debarbieux, L. Misery, P. Wolkenstein, O. Chosidow and S. Ingen-Housz-Oro (2018). "Treatment of prurigo with methotrexate: a multicentre retrospective study of 39 cases." J Eur Acad Dermatol Venereol 32(3): 437-440.

Knolle, E., M. Zadrazil, G. G. Kovacs, S. Medwed, G. Scharbert and M. Schemper (2013). "Comparison of cooling and EMLA to reduce the burning pain during capsaicin 8% patch application: a randomized, double-blind, placebo-controlled study." Pain 154(12): 2729-2736.

Ko, M. J., J. Y. Yang, H. Y. Wu, F. C. Hu, S. I. Chen, P. J. Tsai, S. H. Jee and H. C. Chiu (2011). "Narrowband ultraviolet B phototherapy for patients with refractory uraemic pruritus: a randomized controlled trial." Br J Dermatol 165(3): 633-639.

Koh, M. J. and W. S. Chong (2009). "Aquagenic pruritus responding to combined ultraviolet A/narrowband ultraviolet B therapy." Photodermatol Photoimmunol Photomed 25(3): 169-170.

Kong, X., Y. Kong, F. Zhang, T. Wang and J. Yan (2016). "Evaluating the effectiveness and safety of ursodeoxycholic acid in treatment of intrahepatic cholestasis of pregnancy: A meta-analysis (a prisma-compliant study)." Medicine (Baltimore) 95(40): e494.

Kopecky, E. A., S. Jacobson, M. B. Bch, P. Hubley, L. Palozzi, H. M. Clarke and G. Koren (2001). "Safety and pharmacokinetics of EMLA in the treatment of postburn pruritus in pediatric patients: a pilot study." J Burn Care Rehabil 22(3): 235-242.

Kouwenhoven, T. A., P. C. M. van de Kerkhof and M. Kamsteeg (2017). "Use of oral antidepressants in patients with chronic pruritus: A systematic review." J Am Acad Dermatol 77(6): 1068-1073.e1067.

Krajnik, M. and Z. Zylicz (2001). "Pruritus in advanced internal diseases. Pathogenesis and treatment." Neth J Med 58(1): 27-40.

Krause, K., B. Kessler, K. Weller, J. Veidt, S. C. Chen, P. Martus, M. K. Church, M. Metz and M. Maurer (2013). "German version of ItchyQoL: validation and initial clinical findings." Acta Derm Venereol 93(5): 562-568.

Kraut, R. Y. (2017). "Treatment of pruritus in a palliative care patient with low-dose paroxetine: a case report." J Med Case Rep 11(1): 280.

Kremer, A. E., R. Bolier, R. van Dijk, R. P. Oude Elferink and U. Beuers (2014). "Advances in pathogenesis and management of pruritus in cholestasis." Dig Dis 32(5): 637-645.

Kremer, A. E., R. V. Dijk, P. Leckie, F. G. Schaap, E. M. Kuiper, T. Mettang, K. S. Reiners, U. Raap, H. R. Buuren, K. J. Erpecum, N. A. Davies, C. Rust, A. Engert, R. Jalan, R. P. Elferink and U. Beuers (2012). "Serum autotaxin is increased in pruritus of cholestasis, but not of other origin and responds to therapeutic interventions." Hepatology.

Kremer, A. E., B. Namer, R. Bolier, M. J. Fischer, R. P. Oude Elferink and U. Beuers (2015). "Pathogenesis and management of pruritus in PBC and PSC." Dig Dis 33(Suppl 2): 164-175.

Kuhn, A., K. Gensch, M. Haust, S. W. Schneider, G. Bonsmann, N. Gaebele-Wissing, P. Lehmann, A. Wons, P. Reitmeir, V. Ruland, T. A. Luger and T. Ruzicka (2011). "Efficacy of tacrolimus 0.1% ointment in cutaneous lupus erythematosus: a multicenter, randomized, double-blind, vehicle-controlled trial." J Am Acad Dermatol 65(1): 54-64, 64 e51-52.

Kumada, H., H. Miyakawa, T. Muramatsu, N. Ando, T. Oh, K. Takamori and H. Nakamoto (2016). "Efficacy of nalfurafine hydrochloride in patients with chronic liver disease with refractory pruritus: a randomized, double-blind trial." Hepatol Res.

Kumagai, H., T. Ebata, K. Takamori, K. Miyasato, T. Muramatsu, H. Nakamoto, M. Kurihara, T. Yanagita and H. Suzuki (2012). "Efficacy and safety of a novel kappa-agonist for managing intractable pruritus in dialysis patients." Am J Nephrol 36(2): 175-183.

Kumagai, H., T. Ebata, K. Takamori, T. Muramatsu, H. Nakamoto and H. Suzuki (2010). "Effect of a novel kappa-receptor agonist, nalfurafine hydrochloride, on severe itch in 337 haemodialysis patients: a Phase III, randomized, double-blind, placebo-controlled study." Nephrol Dial Transplant 25(4): 1251-1257.

Kuypers, D. R., K. Claes, P. Evenepoel, B. Maes and Y. Vanrenterghem (2004). "A prospective proof of concept study of the efficacy of tacrolimus ointment on uraemic pruritus (UP) in patients on chronic dialysis therapy." Nephrol Dial Transplant 19(7): 1895-1901.

Kwatra, S. G., S. Stander, J. D. Bernhard, E. Weisshaar and G. Yosipovitch (2013). "Brachioradial pruritus: a trigger for generalization of itch." J Am Acad Dermatol 68(5): 870-873.

Lange, S., I. Zschocke, S. Langhardt, U. Amon and M. Augustin (1999). "[Effects of combined dermatological and behavioural medicine therapy in hospitalized patients with psoriasis and atopic dermatitis]." Hautarzt 50(11): 791-797.

Larijani, G. E., M. E. Goldberg and K. H. Rogers (1996). "Treatment of opioid-induced pruritus with ondansetron: report of four patients." Pharmacotherapy 16(5): 958-960.

Lavery, M. J., C. Stull, M. O. Kinney and G. Yosipovitch (2016). "Nocturnal Pruritus: The Battle for a Peaceful Night's Sleep." Int J Mol Sci 17: 425.

Lawson, V., M. S. Lewis-Jones, A. Y. Finlay, P. Reid and R. G. Owens (1998). "The family impact of childhood atopic dermatitis : the dermatitis family impact questionnaire." Br J Dermatol 138: 107-113.

Layton, A. M. and J. A. Cotterill (1991). "Notalgia paraesthetica--report of three cases and their treatment." Clin Exp Dermatol 16(3): 197-198.

Lee, E., J. Koo and T. G. Berger (2005). "UVB phototherapy and skin cancer risk: a review of the literature." Int J Dermatol 44(5): 355-360.

Lee, F. J., B. S. Frankum and C. H. Katelaris (2012). "Poor efficacy of oral tacrolimus in the treatment of severe generalized atopic eczema in adults: a small retrospective case series." Australas J Dermatol 53(4): 295-297.

Lee, J. H., C. K. Park, G. Chen, Q. Han, R. G. Xie, T. Liu, R. R. Ji and S. Y. Lee (2014). "A monoclonal antibody that targets a Nav1.7 channel voltage sensor for pain and itch relief." Cell 157: 1393-1404.

Lee, J. J., S. D. Girouard, V. M. Carlberg and A. Mostaghimi (2016). "Effective use of mirtazapine for refractory pruritus associated with carcinoma en cuirasse." BMJ Support Palliat Care 2016(1): 119-121.

Lee, S. S., G. Yosipovitch, Y. H. Chan and C. L. Goh (2004). "Pruritus, pain, and small nerve fiber function in keloids: a controlled study." J Am Acad Dermatol 51(6): 1002-1006.

Legroux-Crespel, E., J. Clèdes and L. Misery (2004). "A comparative study on the effects of naltrexone and loratadine on uremic pruritus." Dermatology 208(4): 326-330.

Lepping, P., M. Huber and R. W. Freudemann (2015). "How to approach delusional infestation." BMJ 350: h1328.

Leslie, T. A. (2013). "Itch." Medicine 41(7): 367-371.

Leslie, T. A. (2013). "Itch." Medicine 41: 367-371.

Leslie, T. A. (2015). Antihistamines. Abingdon, Taylor and Francis Group.

Leslie, T. A. (2016). "Itch Management in the Elderly." Curr Probl Dermatol 50: 192-201.

Leslie, T. A. (2016). "Itch management in the elderly." Curr Prob Dermatol 50: 192-201.

Leslie, T. A. and C. H. Grattan (2017). Antihistamines, sodium cromoglicate, and leukotriene receptor antagonists. Handbook of Dermatology Treatment. M. Arden-Jones, P. Hampton and R. A. Vleugels. London, JP Medical Ltd: 64-67 (in press).

Leslie, T. A., M. W. Greaves and G. Yosipovitch (2015). "Current topical and systemic therapies for itch." Handb Exp Pharmacol 226: 337-356.

Lewis-Jones, M. S. and A. Y. Finlay (1995). "The Children's Dermatology Life Quality Index (CDLQI): initial validation and practical use." Br J Dermatol 132: 942-949.

Lewis-Jones, S. (2001). "Atopic dermatitis in childhood." Hosp Med 62: 136-143.

Lim, H. W., S. Vallurupalli, T. Meola and N. A. Soter (1997). "UVB phototherapy is an effective treatment for pruritus in patients infected with HIV." J Am Acad Dermatol 37(3 Pt 1): 414-417.

Lim, V. M., E. L. Maranda, V. Patel, B. J. Simmons and J. J. Jimenez (2016). "A review of the efficacy of Thalidomide and Lenalidomide in the treatment of refractory prurigo nodularis." Dermatol Ther 6: 397-411.

Lim, Y. L., Y. H. Chan, G. Yosipovitch and M. W. Greaves (2008). "Pruritus is a common and significant symptom of acne." J Eur Acad Dermatol Venereol 22(11): 1332-1336.

Lindelof, B., B. Sigurgeirsson, E. Tegner, O. Larko, A. Johannesson, B. Berne, B. Ljunggren, T. Andersson, L. Molin, E. Nylander-Lundqvist and L. Emtestam (1999). "PUVA and cancer risk: the Swedish follow-up study." Br J Dermatol 141(1): 108-112.

Lindh, J. D. and M. Bradley (2015). "Clinical Effectiveness of Moisturizers in Atopic Dermatitis and Related Disorders: A Systematic Review." Am J Clin Dermatol 16(5): 341-359.

Lisante, T. A., C. Nuñez and P. Zhang (2017). "Efficacy and safety of an over-the-counter 1% colloidal oatmeal cream in the management of mild to moderate atopic dermatitis in children: a double-blind, randomized, active-controlled study." J Dermatolog Treat 28(7): 659-667.

Lönndahl, L., M. Holst, M. Bradley, H. Killasli, J. Heilborn, M. A. Hall, E. Theodorsson, J. Holmberg and K. Nordlind (2018). "Substance P antagonist aprepitant shows no additive effect compared with standardized topical treatment alone in patients with atopic dermatitis." Acta Derm Venereol 98(3): 324-328.

Lotti, T., P. Teofoli and D. Tsampau (1994). "Treatment of aquagenic pruritus with topical capsaicin cream." J Am Acad Dermatol 30(2 Pt 1): 232-235.

Lowney, A. C., M. A. McAleer, S. Kelly and R. J. McQuillan (2014). "Thalidomide therapy for pruritus in the palliative setting – a distinct subset of patients in whom the benefit may outweigh the risk." Pain Symptom Manag 48: e3-e5.

Luger, T., M. Boguniewicz, W. Carr, M. Cork, M. Deleuran, L. Eichenfield, P. Eigenmann, R. Fölster-Holst, C. Gelmetti, H. Gollnick, E. Hamelmann, A. A. Hebert, A. Muraro, A. P. Oranje, A. S. Paller, C. Paul, L. Puig, J. Ring, E. Siegfried, J. M. Spergel, G. Stingl, A. Taieb, A. Torrelo, T. Werfel and U. Wahn (2015). "Pimecrolimus in atopic dermatitis: consensus on safety and the need to allow use in infants." Pediatr Allergy Immunol 26(4): 306-315.

Lundeberg, T., L. Bondesson and M. Thomas (1987). "Effect of acupuncture on experimentally induced itch." Br J Dermatol 117: 771-777.

Lysy, J., M. Sistiery-Iltah, Y. Israelit, A. Shmueli, N. Strauss-Liviatan, V. Mindrul, D. Keret and E. Goldin (2003). "Topical capsaicin--a novel and effective treatment for idiopathic intractable pruritus ani: a randomised, placebo controlled, crossover study." Gut 52(9): 1323-1326.

Macpherson, L. J., S. W. Hwang, T. Miyamoto, A. E. Dubin, A. Patapoutian and G. M. Story (2006). "More than cool: promiscuous relationships of menthol and other sensory compounds." Mol Cell Neurosci 32(4): 335-343.



Magerl, M., E. Borzova, A. Gimenez-Arnau, C. E. Grattan, F. Lawlor, P. Mathelier-Fusade, M. Metz, A. Mlynec, M. Maurer and Eaaci/Ga2Len/Edf/Unev (2009). "The definition and diagnostic testing of physical and cholinergic urticarias--EAACI/GA2LEN/EDF/UNEV consensus panel recommendations." Allergy 64(12): 1715-1721.

Mahmudpour, M., J. Roozbeh, G. A. Raiss Jalali, M. Pakfetrat, S. Ezzat Zadegan and M. M. Sagheb (2017). "Therapeutic effect of montelukast for treatment of uremic pruritus in hemodialysis patients." Iran J Kidney Dis 11(1): 50-55.

Majoie, I. M., J. M. Oldhoff, H. van Weelden, M. Laaper-Ertmann, M. T. Bousema, V. Sigurdsson, E. F. Knol, C. A. Bruijnzeel-Koomen and M. S. de Bruin-Weller (2009). "Narrowband ultraviolet B and medium-dose ultraviolet A1 are equally effective in the treatment of moderate to severe atopic dermatitis." J Am Acad Dermatol 60(1): 77-84.

Malekzad, F., M. Arbabi, N. Mohtasham, P. Toosi, M. Jaberian, M. Mohajer, M. R. Mohammadi, M. R. Roodsari and S. Nasiri (2009). "Efficacy of oral naltrexone on pruritus in atopic eczema: a double-blind, placebo-controlled study." J Eur Acad Dermatol Venereol 23(8): 948-950.

Maley, A. and R. A. Swerlick (2015). "Azathioprine treatment of intractable pruritus: A retrospective review." J Am Acad Dermatol 73(3): 439-443.

Martinez-Escribano, J. A., E. Quecedo, J. De la Cuadra, J. Frias, P. Sanchez-Pedreno and A. Aliaga (1997). "Treatment of aquagenic urticaria with PUVA and astemizole." J Am Acad Dermatol 36(1): 118-119.

Maticic, M., M. Poljak, T. Lunder, K. Renner-Sitar and L. Stojanovic (2008). "Lichen planus and other cutaneous manifestations in chronic hepatitis C: pre- and post-interferon-based treatment prevalence vary in a cohort of patients from low hepatitis C virus endemic area." J Eur Acad Dermatol Venereol 22(7): 779-788.

Matsuda, K. M., D. Sharma, A. R. Schonfeld and S. G. Kwatra (2016). "Gabapentin and pregabalin for the treatment of chronic pruritus." J Am Acad Dermatol 75(3): 619-625.

Matsuura, J., A. Kimura, T. Kasai, T. Yoshida, M. Nakagawa and T. Mizuno (2015). "A case of neuromyelitis optica with relapse symptoms from paroxysmal pruritus." Brain Nerve 67(8): 1057-1060.

Matterne, U., C. J. Apfelbacher, A. Loerbroks, T. Schwarzer, M. Buttner, R. Ofenloch, T. L. Diepgen and E. Weisshaar (2011). "Prevalence, correlates and characteristics of chronic pruritus: a population-based cross-sectional study." Acta Derm Venereol 91(6): 674-679.

Matterne, U., C. J. Apfelbacher, L. Vogelgsang, A. Loerbroks and E. Weisshaar (2013). "Incidence and determinants of chronic pruritus: a population-based cohort study." Acta Derm Venereol 93(5): 532-537.

Maurer, M., K. Rosén, H. J. Hsieh, S. Saini, C. Grattan, A. Giménez-Arnau, S. Agarwal, R. Doyle, J. Canvin, A. Kaplan and T. Casaleet (2013). "Omalizumab for the treatment of chronic idiopathic or spontaneous urticaria." N Engl J Med 368: 924-935.

Maurer, T., A. Poncelet and T. Berger (2004). "Thalidomide treatment for prurigo nodularis in human immunodeficiency virus-infected subjects: efficacy and risk of neuropathy." Arch Dermatol 140(7): 845-849.

Mayo, M. J., I. Handem, S. Saldana, H. Jacobe, Y. Getachew and A. J. Rush (2007). "Sertraline as a first-line treatment for cholestatic pruritus." Hepatology 45(3): 666-674.

Mazeh, D., Y. Melamed, A. Cholostoy, V. Aharonovitch, A. Weizman and G. Yosipovitch (2008). "Itching in the psychiatric ward." Acta dermato-venereologica 88(2): 128-131.

Mazza, M., G. Guerriero, G. Marano, L. Janiri, P. Bria and S. Mazza (2013). "Treatment of prurigo nodularis with pregabalin." J Clin Pharm Ther 38(1): 16-18.

Mazzatenta, C., G. Peonia and P. Martini (2004). "Pruritus induced by interruption of paroxetine therapy." Br J Dermatol 150(4): 787.

McCormack, P. L. (2014). "Omalizumab: a review of its use in patients with chronic spontaneous urticaria." Drugs 74: 1693-1699.

McCormick, A., D. Fleming and J. Charlton (1995). Morbidity Statistics from General Practice. Fourth national study 1991-1992. London, Her Majesty's Stationery Office.

McCormick, P. A., F. Scott, O. Epstein, A. K. Burroughs, P. J. Scheuer and N. McIntyre (1994). "Thalidomide as therapy for primary biliary cirrhosis: a double-blind placebo controlled pilot study." J Hepatol 21(4): 496-499.

Menage, H. D., P. G. Norris, J. L. Hawk and M. W. Graves (1993). "The efficacy of psoralen photochemotherapy in the treatment of aquagenic pruritus." Br J Dermatol 129(2): 163-165.

Mendham, J. E. (2004). "Gabapentin for the treatment of itching produced by burns and wound healing in children: a pilot study." Burns 30(8): 851-853.

Mettang, T. (2016). "Uremic itch management." Curr Prob Dermatol 50: 133-141.

Mettang, T., C. Pauli-Magnus and D. M. Alscher (2002). "Uraemic pruritus--new perspectives and insights from recent trials." Nephrol Dial Transplant 17(9): 1558-1563.

Metz, M., U. Wahn, U. Gieler, P. Stock, J. Schmitt and U. Blume-Peytavi (2013). "Chronic pruritus associated with dermatologic disease in infancy and childhood: update from an interdisciplinary group of dermatologists and paediatricians." Pediatr Allergy Immunol 24(6): 527-539.

Metze, D., S. Reimann, Z. Szepefalusi, B. Bohle, D. Kraft and T. A. Luger (1997). "Persistent pruritus after hydroxyethyl starch infusion therapy: a result of long-term storage in cutaneous nerves." Br J Dermatol 136(4): 553-559.

Millington, G. W. M., A. Collins and C. R. e. a. Lovell (2018). "British Association of Dermatologists' guidelines for the investigation and management of generalized pruritus in adults without an underlying dermatosis." BJD 178: 34-60.

Mirzoyev, S. A. and M. D. Davis (2013). "Brachioradial pruritus: Mayo Clinic experience over the past decade." Br J Dermatol 169(5): 1007-1015.

Misery, L. (2005). "Gabapentin in dermatology." Dermatology 211(2): 79-80.

Misery, L. (2016). Neuropathic pruritus secondary to brain and spinal cord tumors" in Misery, L., Ständer S. (eds): Pruritus. 2nd ed. London, Springer-Verlag: 215-218.

Misery, L., S. Alexandre, S. Dutray, M. Chastaing, S. G. Consoli, H. Audra, D. Bauer, S. Bertolus, V. Callot, F. Cardinaud, E. Corrin, N. Feton-Danou, R. Malet, S. Touboul and S. M. Consoli (2007). "Functional itch disorder or psychogenic pruritus: suggested diagnosis criteria from the French psychodermatology group." Acta Derm Venereol 87(4): 341-344.

Misery, L., N. Erfan, E. Castela, E. Brenaut, M. Lantéri-Minet, J. P. Lacour and T. Passeron (2015). "Successful treatment of refractory neuropathic pruritus with capsaicin 8% patch: a bicentric retrospective study with long-term follow-up." Acta Derm Venereol 95(7): 864-865.

Misery, L., A. Santerre, A. Batardière, N. Hornez, A. S. Nedelec, F. Le Caër, P. Bourgeois, F. Huet and G. Neufang (2018). "Real-life study of anti-itching effects of a cream containing menthoxypropanediol, a TRPM8 agonist, in atopic dermatitis patients." J Eur Acad Dermatol Venereol.

Mittal, A., A. Srivastava, M. Balai and A. K. Khare (2016). "A study of postherpetic pruritus." Indian Dermatol Online J 7(4): 343-344.

Mohammad Ali, B. M., D. S. Hegab and H. M. El Saadany (2015). "Use of transcutaneous electrical nerve stimulation for chronic pruritus." Dermatol Ther 28(4): 210-215.

Monroe, E. W. (1989). "Efficacy and safety of nalmefene in patients with severe pruritus caused by chronic urticaria and atopic dermatitis." J Am Acad Dermatol 21(1): 135-136.

Montero, J. L., J. C. Pozo, P. Barrera, E. Fraga, G. Costan, J. L. Dominguez, J. Muntane, A. Rodriguez-Ariza, M. Pleguezuelo, S. Rufian, P. Lopez-Cillero and M. de la Mata (2006). "Treatment of refractory cholestatic pruritus with molecular adsorbent recirculating system (MARS)." Transplant Proc 38(8): 2511-2513.

Muller, C., S. Pongratz, J. Pidlich, E. Penner, A. Kaider, M. Schemper, M. Raderer, W. Scheithauer and P. Ferenci (1998). "Treatment of pruritus in chronic liver disease with the 5-hydroxytryptamine receptor type 3 antagonist ondansetron: a randomized, placebo-controlled, double-blind cross-over trial." Eur J Gastroenterol Hepatol 10(10): 865-870.

Muller, E. W., J. T. de Wolf, R. Egger, P. W. Wijermans, P. C. Huijgens, M. R. Halie and E. Vellenga (1995). "Long-term treatment with interferon-alpha 2b for severe pruritus in patients with polycythaemia vera." Br J Haematol 89(2): 313-318.

Mullhaupt, B., G. A. Kullak-Ublick, P. M. Ambuhl, R. Stocker and E. L. Renner (2003). "Successful use of the Molecular Adsorbent Recirculating System (MARS) in a patient with primary biliary cirrhosis (PBC) and treatment refractory pruritus." Hepatol Res 25(4): 442-446.

Mullol, J., J. Bousquet, C. Bachert, G. W. Canonica, A. Giménez-Arnau, M. L. Kowalski, F. E. R. Simons, M. Maurer, D. Ryan and G. Scadding (2015). "Update on rupatadine in the management of allergic disorders." Allergy 70: 1-24.

Murase, J. E., M. M. Heller and D. C. Butler (2014). "Safety of dermatological medications in pregnancy and lactation: Part I. Pregnancy." J Am Acad Dermatol 70: 401-414.

Murphy, M., D. Reaich, P. Pai, P. Finn and A. J. Carmichael (2003). "A randomized, placebo-controlled, double-blind trial of ondansetron in renal itch." Br J Dermatol 148(2): 314-317.

Naini, A. E., A. A. Harandi, S. Khanbabapour, S. Shadidi, S. Seirafivan and M. Mosheni (2007). "Gabapentin: a promising drug for the treatment of uremic pruritus." Saudi J Kidney Dis Transpl 18(3): 378-381.

Nattkemper, L. A., M. E. Martinez-Escala, A. B. Gelman, E. M. Singer, A. H. Rook, J. Guitart and G. Yosipovitch (2016). "Cutaneous T-Cell Lymphoma and Pruritus: the Expression of IL-31 and its Receptors in the Skin." Acta Derm Venereol.

Neilly, J. B., A. Martin, N. Simpson and A. C. MacCuish (1986). "Pruritus in diabetes mellitus: investigation of prevalence and correlation with diabetes control." Diabetes Care 9(3): 273-275.

Nestler, J. E. (1983). "Hemochromatosis and pruritus." Ann Intern Med 98(6): 1026.

Neuberger, J. (2003). "Liver Transplantation for Cholestatic Liver Disease." Curr Treat Options Gastroenterol 6(2): 113-121.

Nilsson, H. J., A. Levinsson and J. Schouenborg (1997). "Cutaneous field stimulation (CFS): a new powerful method to combat itch." Pain 71(1): 49-55.

Nilsson, H. J., E. Psouni, R. Carstam and J. Schouenborg (2004). "Profound inhibition of chronic itch induced by stimulation of thin cutaneous nerve fibres." J Eur Acad Dermatol Venereol 18(1): 37-43.

Nosbaum, A., C. Pecquet, O. Bayrou, E. Amsler, J. F. Nicolas, F. Bérard and C. Francès (2011). "Treatment with propranolol of 6 patients with idiopathic aquagenic pruritus." J Allergy Clin Immunol 128(5): 1113.

O'Donoghue, M. and M. D. Tharp (2005). "Antihistamines and their role as antipruritics." Dermatol Ther 18(4): 333-340.

O'Donoghue, J. W., C. Haigh and R. Williams (1997). "Ondansetron in the treatment of cholestasis: a randomised controlled trial." Gastroenterology 112: A1349.

Oaklander, A. (2012). "Common neuropathic itch syndromes." Acta Derm Venereol 92(2): 118-125.

Oaklander, A. L. (2011). "Neuropathic itch." Semin Cutan Med Surg 30(2): 87-92.

Ohanyan, T., N. Schoepke, S. Eirefelt, G. Hoey, W. Koopmann, T. Hawro, M. Maurer and M. Metz (2018). "Role of substance P and its receptor neurokinin 1 in chronic prurigo: a randomized, proof-of-concept, controlled trial with topical aprepitant." Acta Derm Venereol 98(1): 26-31.

Ozkan, S., Y. Ceylan, O. V. Ozkan and S. R. Yildirim (2015). "Review of a challenging clinical issue: Intrahepatic cholestasis of pregnancy." World J Gastroenterol 2(237): 7134-7141.

Pakfetrat, M., L. Malekmakan, N. Hashemi and T. Tadayon (2018). "Sertraline can reduce uremic pruritus in hemodialysis patient: A double blind randomized clinical trial from Southern Iran." Hemodial Int 22(1): 103-109.

Papp, K., K. Reich, C. L. Leonardi, L. Kircik, S. Chimenti, R. G. Langley, C. Hu, R. M. Stevens, R. M. Day, K. B. Gordon, N. J. Korman and C. E. Griffiths (2015). "Apremilast, an oral phosphodiesterase 4 (PDE4) inhibitor, in patients with moderate to severe plaque psoriasis: Results of a phase III, randomized, controlled trial (Efficacy and Safety Trial Evaluating the Effects of Apremilast in Psoriasis [ESTEEM] 1)." J Am Acad Dermatol 73(1): 37-49.

Papp, K. A., A. Blauvelt, A. B. Kimball, C. Han, B. Randazzo, Y. Wasfi, Y. K. Shen, S. Li and C. E. M. Griffiths (2018). "Patient-reported symptoms and signs of moderate-to-severe psoriasis treated with guselkumab or adalimumab: results from the randomized VOYAGE 1 trial." J Eur Acad Dermatol Venereol.

Papp, K. A., A. Papp, B. Dahmer and C. S. Clark (2011). "Single-blind, randomized controlled trial evaluating the treatment of facial seborrheic dermatitis with hydrocortisone 1% ointment compared with tacrolimus 0.1% ointment in adults." J Am Acad Dermatol.

Patel, T. and G. Yosipovitch (2010). "The management of chronic pruritus in the elderly." Skin Therapy Lett 15(8): 5-9.

Paul, C., J. Cather, M. Gooderham, Y. Poulin, U. Mrowietz, C. Ferrandiz, J. Crowley, C. Hu, R. M. Stevens, K. Shah, R. M. Day, G. Girolomoni and A. B. Gottlieb (2015). "Efficacy and safety of apremilast, an oral phosphodiesterase 4 inhibitor, in patients with moderate-to-severe plaque psoriasis over 52 weeks: a phase III, randomized controlled trial (ESTEEM 2)." Br J Dermatol 173(6): 1387-1399.

Paul, E. and R. H. Bodeker (1986). "Treatment of chronic urticaria with terfenadine and ranitidine. A randomized double-blind study in 45 patients." Eur J Clin Pharmacol 31(3): 277-280.

Pauli-Magnus, C., S. Klumpp, D. M. Alscher, U. Kuhlmann and T. Mettang (2000). "Short-term efficacy of tacrolimus ointment in severe uremic pruritus." Perit Dial Int 20(6): 802-803.

Pauli-Magnus, C., G. Mikus, D. M. Alscher, T. Kirschner, W. Nagel, N. Gugeler, T. Risler, E. D. Berger, U. Kuhlmann and T. Mettang (2000). "Naltrexone does not relieve uremic pruritus: results of a randomized, double-blind, placebo-controlled crossover study." J Am Soc Nephrol 11(3): 514-519.

Paus, R., M. Schmelz, T. Biro and M. Steinhoff (2006). "Frontiers in pruritus research: scratching the brain for more effective itch therapy." J Clin Invest 116(5): 1174-1186.

Pavlovsky, M., S. Baum, D. Shpiro, L. Pavlovsky and F. Pavlotsky (2011). "Narrow band UVB: is it effective and safe for paediatric psoriasis and atopic dermatitis?" J Eur Acad Dermatol Venereol 25(6): 727-729.

Pazyar, N., R. Yaghoobi, A. Kazerouni and A. Feily (2012). "Oatmeal in dermatology: a brief review." Indian J Dermatol Venereol Leprol 78: 142-145.

Peer, G., S. Kivity, O. Agami, E. Fireman, D. Silverberg, M. Blum and A. Iaina (1996). "Randomised crossover trial of naltrexone in uraemic pruritus." Lancet 348(9041): 1552-1554.

Pereira, M. P., A. E. Kremer, T. Mettang and S. Ständer (2016). "Chronic Pruritus in the Absence of Skin Disease: Pathophysiology, Diagnosis and Treatment." Am J Clin Dermatol 17(4): 337-348.

Pereira, M. P., S. Steinke, C. Zeidler, C. Forner, C. Riepe, M. Augustin, S. Bobko, F. Dalgard, J. Elberling, S. Garcovich, U. Giel, M. Gonçalo, J. A. Halvorsen, T. Leslie, M. Metz, A. Reich, E. Şavk, G. Schneider, E. Serra-Baldrich, H. Ständer, M. Streit, J. Wallengren, K. Weller, A. Wollenberg, P. Bruland, I. Soto-Rey, M. Storck, M. Dugas, E. Weisshaar, J. C. Szepletowski, F. J. Legat, S. Ständer and E. T. F. P. g. members (2018). "European academy of dermatology and venereology European prurigo project: expert consensus on the definition, classification and terminology of chronic prurigo." J Eur Acad Dermatol Venereol 32(7): 1059-1065.

Pfab, F., J. Huss-Marp, A. Gatti, J. Fugin, G. I. Athanasiadis, D. Irnich, U. Raap, W. Schober, H. Behrendt, J. Ring and U. Darsow (2010). "Influence of acupuncture on type I hypersensitivity itch and the wheal and flare response in adults with atopic eczema - a blinded, randomized, placebo-controlled, crossover trial." Allergy 65: 903-910.

Pfab, F., J. Huss-Marp, A. Gatti, J. Fugin, G. I. Athanasiadis, D. Irnich, U. Raap, W. Schober, H. Behrendt, J. Ring and U. Darsow (2010). "Influence of acupuncture on type I hypersensitivity itch and the wheal and flare response in adults with atopic eczema - a blinded, randomized, placebo-controlled, crossover trial." Allergy 65(7): 903-910.

Pfab, F., P. C. Schalock, V. Napadow, G. I. Athanasiadis, J. Huss-Marp and J. Ring (2014). "Acupuncture for allergic disease therapy--the current state of evidence." Expert Rev Clin Immunol 10: 831-841.

Pfab, F., M. Valet, T. Sprenger, J. Huss-Marp, G. I. Athanasiadis, H. J. Baurecht, A. Konstantinow, C. Zimmer, H. Behrendt, J. Ring, T. R. Tolle and U. Darsow (2010). "Temperature modulated histamine-itch in lesional and nonlesional skin in atopic eczema - a combined psychophysical and neuroimaging study." Allergy 65(1): 84-94.

Phan, N. Q., J. D. Bernhard, T. A. Luger and S. Stander (2012). "Systemic kappa opioid receptor (KOR) agonists in the treatment of chronic pruritus: a review." Acta Derm Venereol: in press.

Phan, N. Q., J. D. Bernhard, T. A. Luger and S. Ständer (2010). "Antipruritic treatment with systemic  $\mu$ -opioid receptor antagonists: a review." J Am Acad Dermatol 63(4): 680-688.

Phan, N. Q., T. Lotts, A. Antal, J. D. Bernhard and S. Stander (2012). "Systemic Kappa Opioid Receptor Agonists in the Treatment of Chronic Pruritus: A Literature Review." Acta Derm Venereol.

Phan, N. Q., D. Siepmann, I. Gralow and S. Stander (2010). "Adjuvant topical therapy with a cannabinoid receptor agonist in facial postherpetic neuralgia." J Dtsch Dermatol Ges 8(2): 88-91.

Phillips, K. A. (2002). "Pharmacologic treatment of body dysmorphic disorder: review of the evidence and a recommended treatment approach." CNS Spectr 7(6): 453-460, 463.

Phillips, L. G. and M. C. Robson (1988). "Pruritus in burns. Comments from Detroit Receiving Hospital, Detroit, Michigan." J Burn Care Rehabil 9(3): 308-309.

Polat, M., P. Oztas, M. N. Ilhan, B. Yalçın and N. Ali (2008). "Generalized pruritus: a prospective study concerning etiology." Am J Clin Dermatol 9(1): 39-44.

Ponticelli, C. and P. L. Bencini (1995). "Pruritus in dialysis patients: a neglected problem." Nephrol Dial Transplant 10(12): 2174-2176.

Porzio, G., F. Aielli, L. Verna, C. Porto, M. Tudini, K. Cannita and C. Ficorella (2006). "Efficacy of pregabalin in the management of cetuximab-related itch." J Pain Symptom Manage 32(5): 397-398.

Potter, P., E. Mitha, L. Barkai, G. Mezei, E. Santamaria, I. Izquierdo and M. Maurer (2016). "Rupatadine is effective in the treatment of chronic spontaneous urticaria in children aged 2-11 years." Pediatr Allergy Immunol 27: 55-61.

Powell, R. J., S. C. Leech, S. Till, P. A. J. Huber, S. M. Nasser and A. T. Clark (2015). "BSACI guideline for the management of chronic urticaria and angioedema." Clin Exp Allergy 45: 547-565.

Raderer, M., C. Muller and W. Scheithauer (1994). "Ondansetron for pruritus due to cholestasis." N Engl J Med 330(21): 1540.

Raiford, D. S. (1995). "Pruritus of chronic cholestasis." QJM 88(9): 603-607.

Rayner, H., J. Baharani, S. Smith, V. Suresh and I. Dasgupta (2012). "Uraemic pruritus: relief of itching by gabapentin and pregabalin." Nephron Clin Pract 122(3-4): 75-79.

Razeghi, E., D. Eskandari, M. R. Ganji, A. P. Meysamie, M. Togha and P. Khashayar (2009). "Gabapentin and uremic pruritus in hemodialysis patients." Ren Fail 31(2): 85-90.

Rea, J. N., M. L. Newhouse and T. Halil (1976). "Skin disease in Lambeth. A community study of prevalence and use of medical care." Br J Prev Soc Med 30(2): 107-114.

Reich, A., S. Stander and J. C. Szepietowski (2009). "Drug-induced pruritus: a review." Acta Derm Venereol 89(3): 236-244.

Reich, A., K. Trybucka, A. Tracinska, D. Samotij, B. Jasiuk, M. Srama and J. C. Szepietowski (2008). "Acne itch: do acne patients suffer from itching?" Acta Derm Venereol 88(1): 38-42.

Reimann, S., T. Luger and D. Metze (2000). "[Topical administration of capsaicin in dermatology for treatment of itching and pain]." Hautarzt 51(3): 164-172.

Reyes, H., M. C. Gonzalez, J. Ribalta, H. Aburto, C. Matus, G. Schramm, R. Katz and E. Medina (1978). "Prevalence of intrahepatic cholestasis of pregnancy in Chile." Ann Intern Med 88(4): 487-493.

Reyes, H., G. Taboada and J. Ribalta (1979). "Prevalence of intrahepatic cholestasis of pregnancy in La Paz, Bolivia." J Chronic Dis 32(7): 499-504.

Rivard, J. and H. W. Lim (2005). "Ultraviolet phototherapy for pruritus." Dermatol Ther 18(4): 344-354.

Roger, D., L. Vaillant, A. Fignon, F. Pierre, Y. Dacq, J. F. Bréchet, M. C. Grangeponet and G. Lorette (1994). "Specific pruritic diseases of pregnancy. A prospective study of 3192 pregnant women." Arch Dermatol 130: 7234-7239.

Rombold, S., K. Lobisch, K. Katzer, T. C. Grazziotin, J. Ring and B. Eberlein (2008). "Efficacy of UVA1 phototherapy in 230 patients with various skin diseases." Photodermatol Photoimmunol Photomed 24(1): 19-23.

Rosenbaum, M. S. and T. Ayllon (1981). "The behavioral treatment of neurodermatitis through habit-reversal." Behav Res Ther 19(4): 313-318.

Rosner, M. H. (2006). "Cromolyn sodium: a potential therapy for uremic pruritus?" Hemodial Int 10(2): 189-192.

Rukwied, R., A. Watkinson, F. McGlone and M. Dvorak (2003). "Cannabinoid agonists attenuate capsaicin-induced responses in human skin." Pain 102(3): 283-288.

Saini, S. S., C. Bindslev-Jensen, M. Maurer, J. J. Grob, E. Bülbül Baskan, M. S. Bradley, J. Canvin, A. Rahmaoui, P. Georgiou, O. Alpan, S. Spector and K. Rosén (2015). "Efficacy and safety of omalizumab in patients with chronic idiopathic/spontaneous urticaria who remain symptomatic on H1 antihistamines: a randomized, placebo-controlled study." J Invest Dermatol 135: 67-75.

Salavastru, C. M., O. Chosidow, M. J. Boffa, M. Janier and G. S. Tiplica (2017). "European guideline for the management of scabies." J Eur Acad Dermatol Venereol 31(8): 1248-1253.

Saltzer, E. J. and G. Grove (1975). "Relief from uremic pruritus: a therapeutic approach." Cutis 16: 298-299.

Saraceno, R., A. Chiricozzi, S. P. Nisticò, S. Tiberti and S. Chimenti (2010). "An occlusive dressing containing betamethasone valerate 0.1% for the treatment of prurigo nodularis." J Dermatolog Treat 21(6): 363-366.

Saverall, C., F. L. Sand and S. F. Thomsen (2015). "Dermatological diseases associated with pregnancy: pemphigoid gestationis, polymorphic eruption of pregnancy, intrahepatic cholestasis of pregnancy and atopic eruption of pregnancy." Dermatol Res Pract 2015: 979635.

Savin, J. A., W. D. Paterson, K. Adam and I. Oswald (1979). "Effects of trimeprazine and trimipramine on nocturnal scratching in patients with atopic eczema." Arch Dermatol 115(3): 313-315.

Savk, E. (2016). "Neurologic itch management." Curr Probl Dermatol 50: 116-123.

Savk, E., O. Savk, O. Bolukbasi, N. Culhaci, E. Dikicioglu, G. Karaman and N. Sendur (2000). "Notalgia paresthetica: a study on pathogenesis." Int J Dermatol 39(10): 754-759.

Savk, O. and E. Savk (2005). "Investigation of spinal pathology in notalgia paresthetica." J Am Acad Dermatol 52(6): 1085-1087.

Schneider, G., G. Driesch, G. Heuft, S. Evers, T. A. Luger and S. Stander (2006). "Psychosomatic cofactors and psychiatric comorbidity in patients with chronic itch." Clin Exp Dermatol 31(6): 762-767.

Schulz, S., M. Metz, D. Siepmann, T. A. Luger, M. Maurer and S. Stander (2009). "[Antipruritic efficacy of a high-dosage antihistamine therapy. Results of a retrospectively analysed case series]." Hautarzt 60(7): 564-568.

Schut, C., S. Grossmann, U. Gieler, J. Kupfer and G. Yosipovitch (2015). "Contagious itch: what we know and what we would like to know." Front Hum Neurosci 11(9): 57.

Schworer, H., H. Hartmann and G. Ramadori (1995). "Relief of cholestatic pruritus by a novel class of drugs: 5-hydroxytryptamine type 3 (5-HT<sub>3</sub>) receptor antagonists: effectiveness of ondansetron." Pain 61(1): 33-37.

Schworer, H. and G. Ramadori (1993). "Improvement of cholestatic pruritus by ondansetron." Lancet 341(8855): 1277.

Schworer, H. and G. Ramadori (1993). "Treatment of pruritus: a new indication for serotonin type 3 receptor antagonists." Clin Investig 71(8): 659-662.

Seckin, D., Z. Demircay and O. Akin (2007). "Generalized pruritus treated with narrowband UVB." Int J Dermatol 46(4): 367-370.

Serling, S. L. C., K. Leslie and T. Maurer (2011). "Approach to pruritus in the adult HIV-positive patient." Semin Cutan Med Surg 30(2): 101-106.

Shakiba, M., H. Sanadgol, H. R. Azmoude, M. A. Mashhadi and H. Sharifi (2012). "Effect of sertraline on uremic pruritus improvement in ESRD patients." Int J Nephrol 2012: 363901.

Sharma, M., C. Bennett, S. N. Cohen and B. Carter (2014). "H<sub>1</sub>-antihistamines for chronic spontaneous urticaria." Cochrane Database Syst Rev(11): CD006137.

Shelley, W. B. and E. D. Shelley (1998). "Aquadynia: noradrenergic pain induced by bathing and responsive to clonidine." J Am Acad Dermatol 38(2 Pt 2): 357-358.

Shelley, W. B., E. D. Shelley and N. Y. Talanin (1996). "Self-potentiating allergic contact dermatitis caused by doxepin hydrochloride cream." J Am Acad Dermatol 34(1): 143-144.

Shibuya, T., M. Honma, S. Iinuma, T. Iwasaki and A. Ishida-Yamamoto (2018). "Persistent pruritus in psoriatic patients during administration of biologics." J Dermatol.

Shohrati, M., A. Tajik, A. A. Harandi, S. M. Davoodi and M. Akmasi (2007). "Comparison of hydroxyzine and doxepin in treatment of pruritus due to sulfur mustard." Skinmed 6(2): 70-72.

Siegel, F. P., J. Tauschert and P. E. Petrides (2013). "Aquagenic pruritus in polycythemia vera: characteristics and influence on quality of life in 441 patients." Am J Hematol 88: 665-669.

Siegfried, E. C., J. C. Jaworski and A. A. Hebert (2013). "Topical calcineurin inhibitors and lymphoma risk: evidence update with implications for daily practice." Am J Clin Dermatol 14(3): 163-178.

Siemens, W., C. Xander, J. J. Meerpohl, S. Buroh, G. Antes, G. Schwarzer and G. Becker (2016). "Pharmacological interventions for pruritus in adult palliative care patients." Cochrane Database Syst Rev 16(11): CD008320.

Siepmann, D., T. Lotts, C. Blome, M. Braeutigam, N. Q. Phan, T. Butterfass-Bahloul, M. Augustin, T. A. Luger and S. Ständer (2013). "Evaluation of the antipruritic effects of topical pimecrolimus in non-atopic prurigo nodularis: results of a randomized, hydrocortisone-controlled, double-blind phase II trial." Dermatology 227(4): 353-360.

Siepmann, D., T. A. Luger and S. Stander (2008). "Antipruritic effect of cyclosporine microemulsion in prurigo nodularis: results of a case series." J Dtsch Dermatol Ges 6(11): 941-946.

Silva, S. R., P. C. Viana, N. V. Lugon, M. Hoette, F. Ruzany and J. R. Lugon (1994). "Thalidomide for the treatment of uremic pruritus: a crossover randomized double-blind trial." Nephron 67(3): 270-273.

Simon, D. (2011). "Systemic therapy of atopic dermatitis in children and adults." Curr Probl Dermatol 41: 156-164.

Simon, D. and T. Bieber (2014). "Systemic therapy for atopic dermatitis." Allergy 69(1): 46-55.

Simpson, D. and S. Noble (2005). "Tacrolimus ointment: a review of its use in atopic dermatitis and its clinical potential in other inflammatory skin conditions." Drugs 65(6): 827-858.

Simpson, E. L., T. Bieber, E. Guttman-Yassky, L. A. Beck, A. Blauvelt, M. J. Cork, J. I. Silverberg, M. Deleuran, Y. Kataoka, J.-P. Lacour, K. Kingo, M. Worm, Y. Poulin, A. Wollenberg, Y. Soo, N. M. H. Graham, G. Pirozzi, B. Akinlade, H. Staudinger, V. Mastey, L. Eckert, A. Gadkari, N. Stahl, G. D. Yancopoulos and M. Ardeleanu (2016). "Two Phase 3 Trials of Dupilumab versus Placebo in Atopic Dermatitis." New England Journal of Medicine 0(0): null.

Singer, E. M., D. B. Shin, L. A. Nattkemper, B. M. Benoit, R. S. Klein, C. A. Didigu, A. Q. Loren, T. Dentchev, M. Wysocka, G. Yosipovitch and A. H. Rook (2013). "IL-31 is produced by the malignant T-cell population in cutaneous T-Cell lymphoma and correlates with CTCL pruritus." J Invest Dermatol 133(12): 2783-2785.

Singh, F. and D. Rudikoff (2003). "HIV-associated pruritus: etiology and management." Am J Clin Dermatol 4(3): 177-188.

Sobell, J. M., P. Foley, D. Toth, U. Mrowietz, G. Girolomoni, J. Goncalves, R. M. Day, R. Chen and G. Yosipovitch (2016). "Effects of apremilast on pruritus and skin discomfort/pain correlate with improvements in quality of life in patients with moderate to severe plaque psoriasis." Acta Derm Venereol 96(4): 514-520.

Sommer, F., P. Hensen, B. Bockenholt, D. Metze, T. A. Luger and S. Stander (2007). "Underlying diseases and co-factors in patients with severe chronic pruritus: a 3-year retrospective study." Acta Derm Venereol 87(6): 510-516.

Spring, P., I. Gschwind and M. Gilliet (2014). "Prurigo nodularis: retrospective study of 13 cases managed with methotrexate." Clin Exp Dermatol 39(4): 468-473.

Staab, D., T. L. Diepgen, M. Fartasch, J. Kupfer, T. Lob-Corzilius, J. Ring, S. Scheewe, R. Scheidt, G. Schmid-Ott, C. Schnopp, R. Szczepanski, T. Werfel, M. Wittenmeier, U. Wahn and U. Gieler (2006). "Age related, structured educational programmes for the management of atopic dermatitis in children and adolescents: multicentre, randomised controlled trial." BMJ 332(7547): 933-938.

Staab, D., U. von Rueden, R. Kehrt, M. Erhart, K. Wenninger, P. Kamtsiuris and U. Wahn (2002). "Evaluation of a parental training program for the management of childhood atopic dermatitis." Pediatr Allergy Immunol 13(2): 84-90.

Stahle-Backdahl, M., O. Hagermark, L. E. Lins, O. Topping, M. Hilliges and O. Johansson (1989). "Experimental and immunohistochemical studies on the possible role of parathyroid hormone in uraemic pruritus." J Intern Med 225(6): 411-415.

Stainer, R., S. Matthews, S. H. Arshad, S. McDonald, J. Robinson, C. Schapira, K. D. Foote, M. Baird-Snell, T. Gregory, I. Pollock, M. T. Stevens and A. M. Edwards (2005). "Efficacy and acceptability of a new topical skin lotion of sodium cromoglicate (Altoderm) in atopic dermatitis in children aged 2-12 years: a double-blind, randomized, placebo-controlled trial." Br J Dermatol 152(2): 334-341.

Ständer, S., M. Augustin, D. Roggenkamp, C. Blome, T. Heitkemper, A. C. Worthmann and G. Neufang (2017). "Novel TRPM8 agonist cooling compound against chronic itch: results from a randomized, double-blind, controlled, pilot study in dry skin." J Eur Acad Dermatol Venereol 31(6): 1064-1068.

Ständer, S., B. Bockenholt, F. Schurmeyer-Horst, C. Weishaupt, G. Heuft, T. A. Luger and G. Schneider (2009). "Treatment of chronic pruritus with the selective serotonin re-uptake inhibitors paroxetine and fluvoxamine: results of an open-labelled, two-arm proof-of-concept study." Acta Derm Venereol 89(1): 45-51.

Ständer, S., P. Kwon, J. Hirman, A. J. Perlman, E. Weisshaar, M. Metz and T. A. f. t. T.-S. G. Luger (2018). "Serlopitant reduced pruritus in patients with Prurigo Nodularis in a phase 2, randomized, placebo-controlled trial." Am J Acad Dermatol (submitted).

Ständer, S., T. Luger and D. Metze (2001). "Treatment of prurigo nodularis with topical capsaicin." J Am Acad Dermatol 44(3): 471-478.

Ständer, S. and T. A. Luger (2003). "[Antipruritic effects of pimecrolimus and tacrolimus]." Hautarzt 54(5): 413-417.

Ständer, S. and T. A. Luger (2015). "NK-1 antagonists and itch." Handb Exp Pharmacol 226: 237-255.

Ständer, S., H. W. Reinhardt and T. A. Luger (2006). "[Topical cannabinoid agonists. An effective new possibility for treating chronic pruritus]." Hautarzt 57(9): 801-807.

Ständer, S., I. Schäfer, N. Q. Phan, C. Blome, K. Herberger, H. Heigel and M. Augustin (2010). "Prevalence of chronic pruritus in Germany: results of a cross-sectional study in a sample working population of 11,730." Dermatology 221(3): 229-235.

Ständer, S., F. Schürmeyer-Horst, T. A. Luger and E. Weisshaar (2006). "Treatment of pruritic diseases with topical calcineurin inhibitors." Ther Clin Risk Manag 2(2): 213-218.

Ständer, S., D. Siepmann, I. Herrgott, C. Sunderkötter and T. A. Luger (2010). "Targeting the neurokinin receptor 1 with aprepitant: a novel antipruritic strategy." PLoS One 5(6): e10968.

Ständer, S., E. Weisshaar, T. Mettang, M. Streit, U. Darsow, G. Schneider, D. Metze and M. Schmelz (2006). "[Clinical classification of chronic pruritus. Interdisciplinary consensus proposal for a diagnostic algorithm]." Hautarzt 57(5): 390-394.

Ständer, S., E. Weisshaar, T. Mettang, J. C. Szepietowski, E. Carstens, A. Ikoma, N. V. Bergasa, U. Gieler, L. Misery, J. Wallengren, U. Darsow, M. Streit, D. Metze, T. A. Luger, M.

W. Greaves, M. Schmelz, G. Yosipovitch and J. D. Bernhard (2007). "Clinical classification of itch: a position paper of the International Forum for the Study of Itch." Acta Derm Venereol 87(4): 291-294.

Stangier, U., A. Ehlers and U. Gieler (2004). "Predicting long-term outcome in group treatment of atopic dermatitis." Psychother Psychosom 73(5): 293-301.

Stäubli, M. (1981). "Pruritus—a little known iron-deficiency symptom." Schweiz Med Wochenschr 111(38): 1394-1398.

Steinhoff, M., F. Cevikbas, A. Ikoma and T. G. Berger (2011). "Pruritus: management algorithms and experimental therapies." Semin Cutan Med Surg 30(2): 127-137.

Steinman, H. K. and M. W. Greaves (1985). "Aquagenic pruritus." J Am Acad Dermatol 13(1): 91-96.

Stellon, A. (2002). "Neurogenic pruritus: an unrecognised problem? A retrospective case series of treatment by acupuncture." Acupunct Med 20(4): 186-190.

Stern, R. S. and P. F. u. Study (2001). "The risk of melanoma in association with long-term exposure to PUVA." J Am Acad Dermatol 44(5): 755-761.

Stockenhuber, F., G. Sunder-Plassmann and P. Balcke (1987). "Increased plasma histamine levels in chronic renal failure." N Engl J Med 317(6): 386.

Streit, M., V. Von Felbert and L. R. Braathen (2002). "[Pruritus sine marteria. Pathophysiology, diagnostic assessment and therapy]." Hautarzt 53(12): 830-849.

Strober, B., B. Sigurgeirsson, G. Popp, R. Sinclair, J. Krell, S. Stonkus, M. Septe, B. E. Elewski, A. B. Gottlieb, Y. Zhao, M. H. Tran, A. Karpov, L. D. McLeod, M. Mordin, C. Papavassilis and J. Nyirady, Lebwohl, M. (2016). "Secukinumab improves patient-reported psoriasis symptoms of itching, pain, and scaling: results of two phase 3, randomized, placebo-controlled clinical trials." Int J Dermatol 55(4): 401-407.

Stumpf, A. and S. Ständer (2013). "Neuropathic itch: diagnosis and management." Dermatol Ther 26(2): 104-109.

Su, L. N., X. Xu, L. Tang, N. Yu and Y. F. Ding (2016). "UVA1 phototherapy in the treatment of palmoplantar pustulosis: a pilot prospective study." Lasers Med Sci 31(8): 1641-1643.

Suys, E. (2012). "Randomized study of topical tacrolimus ointment as possible treatment for resistant idiopathic pruritus ani." J Am Acad Dermatol 66(2): 327-328.

Swanbeck, G. and G. Rajka (1970). "Antipruritic effect of urea solutions. An experimental and clinical study." Acta Derm Venereol 50(3): 225-227.

Swerlick, R. A. (1985). "Photochemotherapy treatment of pruritus associated with polycythemia vera." J Am Acad Dermatol 13(4): 675-677.

Symvoulakis, E. K., K. Krasagakis, I. D. Komninos, I. Kastrinakis, I. Lyronis, A. Philalithis and A. D. Tosca (2006). "Primary care and pattern of skin diseases in a Mediterranean island." BMC Fam Pract 7: 6.

Szeimies, R. M., W. Stolz, U. Wlotzke, H. C. Korting and M. Landthaler (1994). "Successful treatment of hydroxyethyl starch-induced pruritus with topical capsaicin." Br J Dermatol 131(3): 380-382.

Szepietowski, J. C., A. Morita and T. Tsuji (2002). "Ultraviolet B induces mast cell apoptosis: a hypothetical mechanism of ultraviolet B treatment for uraemic pruritus." Med Hypotheses 58(2): 167-170.

Szepietowski, J. C., A. Reich and B. Wisnicka (2002). "Itching in patients suffering from psoriasis." Acta Dermatovenerol Croat 10(4): 221-226.

Szepietowski, J. C., A. Reich and B. Wisnicka (2004). "Pruritus and psoriasis." Br J Dermatol 151(6): 1284.

Szepietowski, J. C. and R. Reszke (2016). "Psychogenic Itch Management." Curr Probl Dermatol 50: 124-132.

Szepietowski, J. C. and J. Salomon (2004). "Uremic pruritus: still an important clinical problem." J Am Acad Dermatol 51(5): 842-843.

Szepietowski, J. C., T. Szepietowski and A. Reich (2005). "Efficacy and tolerance of the cream containing structured physiological lipids with endocannabinoids in the treatment of uremic pruritus: a preliminary study." Acta Dermatovenerol Croat 13(2): 97-103.

Szolcsanyi, J. (2004). "Forty years in capsaicin research for sensory pharmacology and physiology." Neuropeptides 38(6): 377-384.

Tarng, D. C., Y. L. Cho, H. N. Liu and T. P. Huang (1996). "Hemodialysis-related pruritus: a double-blind, placebo-controlled, crossover study of capsaicin 0.025% cream." Nephron 72(4): 617-622.

Taylor, P. C., G. Dolan, J. P. Ng, B. Paul, R. Collin and J. T. Reilly (1996). "Efficacy of recombinant interferon-alpha (rIFN-alpha) in polycythaemia vera: a study of 17 patients and an analysis of published data." Br J Haematol 92(1): 55-59.



Tefferi, A. and R. Fonseca (2002). "Selective serotonin reuptake inhibitors are effective in the treatment of polycythemia vera-associated pruritus." Blood 99(7): 2627.

Tefferi, A., A. M. Vannucchi and T. Barbui (2018). "Polycythemia vera treatment algorithm 2018." Blood Cancer Journal 8(1): 3.

Teofoli, P., O. De Pita, A. Frezzolini and T. Lotti (1998). "Antipruritic effect of oral cyclosporin A in essential senile pruritus." Acta Derm Venereol 78(3): 232.

Terg, R., E. Coronel, J. Sorda, A. E. Munoz and J. Findor (2002). "Efficacy and safety of oral naltrexone treatment for pruritus of cholestasis, a crossover, double blind, placebo-controlled study." J Hepatol 37(6): 717-722.

Tey, H. L. and G. Yosipovitch (2011). "Targeted treatment of pruritus - a look into the future." Br J Dermatol 165(1): 5-17.

Thaci, D., E. L. Simpson, T. Bieber, A. Blauvelt, K. Papp, W. Soong, M. Worm, J. C. Scepitowski, H. Safen, M. Kawashima, R. Wu, S. P. Weinstein, N. M. H. Graham, G. Pirazzi, A. Teper, E. R. Sutherland, V. Mastery, N. Stahl, G. D. Yancopoulos and M. Ardeleanau (2016). "Efficacy and safety of dupilumab in adults with moderate-to-severe atopic dermatitis inadequately controlled by topical treatments: a randomised, placebo-controlled, dose ranging phase 2b trial." The Lancet 387: 40-52.

Thaipisuttikul, Y. (1998). "Pruritic skin diseases in the elderly." J Dermatol 25(3): 153-157.

Thébaud, A., D. Habes, F. Gottrand, C. Rivet, J. Cohen, D. Debray, E. Jacquemin and E. Gonzales (2016). "Sertraline as an additional treatment for cholestatic pruritus in children." J Pediatr Gastroenterol Nutr.

Théréné, C., E. Brenaut, T. Barnette and L. Misery (2018). "Efficacy of Systemic Treatments of Psoriasis on Pruritus: A Systemic Literature Review and Meta-Analysis." J Invest Dermatol 138(1): 38-45.

Thomsen, J. S., E. Benfeldt, S. B. Jensen, J. Serup and T. Menne (2002). "Topically applied aspirin decreases histamine-induced wheal and flare reactions in normal and SLS-inflamed skin, but does not decrease itch. A randomized, double-blind and placebo-controlled human study." Acta Derm Venereol 82(1): 30-35.

Thurmond, R. L. (2015). "The histamine H4 receptor: from orphan to the clinic." Front Pharmacol 6: 65.

Thurmond, R. L., K. Kazerouni, S. R. Chaplan and A. J. Greenspan (2015). "Antihistamines and Itch." Handb Exp Pharmacol 226: 257-290.

Tinegate, H. and J. McLelland (2002). "Transcutaneous electrical nerve stimulation may improve pruritus associated with haematological disorders." Clin Lab Haematol 24(6): 389-390.

Tomas-Aragones, L., S. M. Consoli, S. G. Consoli, F. Poot, K. M. Taube, M. D. Linder, G. B. Jemec, J. C. Szepletowski, J. Korte, A. N. Lvov and U. Gieler (2016). "Self-Inflicted Lesions in Dermatology: A Management and Therapeutic Approach - A Position Paper From the European Society for Dermatology and Psychiatry." Acta Derm Venereol.

Tominaga, M., S. Tengara, A. Kamo, H. Ogawa and K. Takamori (2009). "Psoralen-ultraviolet A therapy alters epidermal Sema3A and NGF levels and modulates epidermal innervation in atopic dermatitis." J Dermatol Sci 55(1): 40-46.

Torres, T., I. Fernandes, M. Selores, R. Alves and M. Lima (2012). "Aprepitant: Evidence of its effectiveness in patients with refractory pruritus continues." J Am Acad Dermatol 66(1): e14-15.

Treudler, R. (2010). "Allergische Erkrankungen bei Schwangeren." Hautarzt 61: 1027-1033.

Tsianakas, A., C. Zeidler, C. Riepe, M. Borowski, C. Forner, J. Gerss, M. Metz, P. Staubach, U. Raap, M. Kaatz, M. Urban, T. A. Luger and S. Ständer (2018). "Aprepitant in histamine-refractory chronic nodular prurigo: a multicentre, randomized, double-blind, placebo-controlled, cross-over, phase- II trial (APREPRU)." Acta Derm Venereol.

Tupker, R. A., P. J. Coenraads and J. B. van der Meer (1992). "Treatment of prurigo nodularis, chronic prurigo and neurodermatitis circumscripta with topical capsaicin." Acta Derm Venereol 72(6): 463.

Twycross, R., M. W. Greaves, H. Handwerker, E. A. Jones, S. E. Libretto, J. C. Szepletowski and Z. Zylicz (2003). "Itch: scratching more than the surface." QJM 96(1): 7-26.

Valdes-Rodriguez, R., C. Stull and G. Yosipovitch (2015). "Chronic pruritus in the elderly: pathophysiology, diagnosis and management." Drugs Aging 32: 201-215.

Van Beugen, S., M. Ferwerda, D. Hoeve, M. M. Rovers, S. Spillekom-van Koulil, H. van Middendorp and A. W. Evers (2014). "Internet-based cognitive behavioral therapy for patients with chronic somatic conditions: a meta-analytic review." J Med Internet Res 16(3): e88.

van den Broek, H. (1980). "Treatment of prurigo nodularis with thalidomide." Arch Dermatol 116(5): 571-572.

van Joost, T., E. Stolz and F. Heule (1987). "Efficacy of low-dose cyclosporine in severe atopic skin disease." Arch Dermatol 123(2): 166-167.

Veien, N. K. and G. Laurberg (2011). "Brachioradial pruritus: a follow-up of 76 patients." Acta Derm Venereol 91(2): 183-185.

Vessal, G., M. M. Sagheb, S. Shilian, P. Jafari and S. M. Samani (2010). "Effect of oral cromolyn sodium on CKD-associated pruritus and serum tryptase level: a double-blind placebo-controlled study." Nephrol Dial Transplant 25(5): 1541-1547.

Viegas, L. P., M. B. Ferreira and A. P. Kaplan (2014). "The maddening itch: an approach to chronic urticaria." J Investig Allergol Clin Immunol 24(1): 1-5.

Vieira Dos Santos, R., M. Magerl, P. Martus, T. Zuberbier, M. K. Church, L. Escribano and M. Maurer (2010). "Topical sodium cromoglicate relieves allergen- and histamine-induced dermal pruritus." Br J Dermatol 162(3): 674-676.

Vila, T., J. Gommer and A. C. Scates (2008). "Role of gabapentin in the treatment of uremic pruritus." Ann Pharmacother 42(7): 1080-1084.

Vincenzi, B., M. E. Fratto, D. Santini and G. Tonini (2010). "Aprepitant against pruritus in patients with solid tumours." Support Care Cancer 18(9): 1229-1230.

Vincenzi, B., G. Tonini and D. Santini (2010). "Aprepitant for erlotinib-induced pruritus." N Engl J Med 363(4): 397-398.

Wachholz, P. A., P. Y. Masuda, A. C. V. D. Pinto and A. C. C. Martelli (2017). "Impact of drug therapy on brachioradial pruritus." An Bras Dermatol 92(2): 281-282.

Wagner, T., A. Roth-Daniek, A. Sell, J. England and K. U. Kern (2012). "Capsaicin 8% patch for peripheral neuropathic pain: review of treatment best practice from 'real-world' clinical experience." Pain Manag 2(3): 239-250.

Wahid, Z. and A. Kanjee (1998). "Cutaneous manifestations of diabetes mellitus." J Pak Med Assoc 48(10): 304-305.

Wahlgren, C. F. (2005). "Children's rating of itch: an experimental study." Pediatr Dermatol 22(2): 97-101.

Wahlgren, C. F., A. Scheynius and O. Hagermark (1990). "Antipruritic effect of oral cyclosporin A in atopic dermatitis." Acta Derm Venereol 70(4): 323-329.

Wallengren, J. (1998). "Brachioradial pruritus: a recurrent solar dermatopathy." J Am Acad Dermatol 39(5 Pt 1): 803-806.

Wallengren, J. (2004). "Prurigo: diagnosis and management." Am J Clin Dermatol 5(2): 85-95.

Wallengren, J. (2011). "Tea tree oil attenuates experimental contact dermatitis." Arch Dermatol Res 303(5): 333-338.

Wallengren, J. and R. Hakanson (1992). "Effects of capsaicin, bradykinin and prostaglandin E2 in the human skin." Br J Dermatol 126(2): 111-117.

Wallengren, J. and M. Klinker (1995). "Successful treatment of notalgia paresthetica with topical capsaicin: vehicle-controlled, double-blind, crossover study." J Am Acad Dermatol 32(2 Pt 1): 287-289.

Wallengren, J. and F. Sundler (2001). "Cutaneous field stimulation in the treatment of severe itch." Arch Dermatol 137(10): 1323-1325.

Wallengren, J. and F. Sundler (2004). "Phototherapy reduces the number of epidermal and CGRP-positive dermal nerve fibres." Acta Derm Venereol 84(2): 111-115.

Walt, R. P., T. K. Daneshmend, I. W. Fellows and P. J. Toghill (1988). "Effect of stanozolol on itching in primary biliary cirrhosis." Br Med J (Clin Res Ed) 296(6622): 607.

Wang, C. P., Y. C. Lu, I. T. Tsai, W. H. Tang, C. C. Hsu, W. C. Hung, T. H. Yu, S. C. Chen, F. M. Chung, Y. J. Lee and J. Y. Hwang (2016). "Increased Levels of Total p-Cresylsulfate Are Associated with Pruritus in Patients with Chronic Kidney Disease." Dermatology 232(3): 363-370.

Wang, H. and G. Yosipovitch (2010). "New insights into the pathophysiology and treatment of chronic itch in patients with end-stage renal disease, chronic liver disease, and lymphoma." Int J Dermatol 49(1): 1-11.

Wang, X. D., G. Yang, Y. Bai, Y. P. Feng and H. Li (2018). "The behavioral study on the interactive aggravation between pruritus and depression." Brain Behav 8(6): e00964.

Wang, X. Y., M. Lim-Jurado, N. Prepageran, P. Tantilipikorn and W. d. Y. (2016). "Treatment of allergic rhinitis and urticaria: a review of the newest antihistamine drug bilastine." Ther Clin Risk Manag 12: 585-597.

Weick, J. K., P. B. Donovan, Y. Najean, C. Dresch, A. V. Pisciotto, A. A. Cooperberg and J. D. Goldberg (1982). "The use of cimetidine for the treatment of pruritus in polycythemia vera." Arch Intern Med 142(2): 241-242.

Weiss, M., T. Mettang, U. Tschulena and E. Weisshaar (2016). "Health-related quality of life in haemodialysis patients suffering from chronic itch: results from GEHIS (German Epidemiology Haemodialysis Itch Study)." Qual Life Res 25(12): 3097-3106.

Weisshaar, E. (2008). "Intractable chronic pruritus in a 67-year-old man." Acta Derm Venereol 88(5): 488-490.

Weisshaar, E., C. Apfelbacher, G. Jager, E. Zimmermann, T. Bruckner, T. L. Diepgen and H. Gollnick (2006). "Pruritus as a leading symptom: clinical characteristics and quality of life in German and Ugandan patients." Br J Dermatol 155(5): 957-964.

Weisshaar, E. and F. Dalgard (2009). "Epidemiology of itch: adding to the burden of skin morbidity." Acta Derm Venereol 89(4): 339-350.

Weisshaar, E., T. L. Diepgen, T. Bruckner, M. Fartasch, J. Kupfer, T. Lob-Corzilius, J. Ring, S. Scheewe, R. Scheidt, G. Schmid-Ott, C. Schnopp, D. Staab, R. Szecepanski, T. Werfel, M. Wittenmeier, U. Wahn and U. Gieler (2008). "Itch intensity evaluated in the German Atopic Dermatitis Intervention Study (GADIS): correlations with quality of life, coping behaviour and SCORAD severity in 823 children." Acta Derm Venereol 88(3): 234-239.

Weisshaar, E., T. L. Diepgen, T. A. Luger, S. Seeliger, R. Witteler and S. Stander (2005). "Pruritus in pregnancy and childhood--do we really consider all relevant differential diagnoses?" Eur J Dermatol 15(5): 320-331.

Weisshaar, E., N. Dunker, F. W. Rohl and H. Gollnick (2004). "Antipruritic effects of two different 5-HT<sub>3</sub> receptor antagonists and an antihistamine in haemodialysis patients." Exp Dermatol 13(5): 298-304.

Weisshaar, E., C. Forster, M. Dotzer and G. Heyer (1997). "Experimentally induced pruritus and cutaneous reactions with topical antihistamine and local analgesics in atopic eczema." Skin Pharmacol 10(4): 183-190.

Weisshaar, E., G. Heyer, C. Forster, O. P. Hornstein and H. O. Handwerker (1996). "[Antipruritic effect of antihistaminic and local anesthetic topical agents after iontophoretic histamine stimulation]." Hautarzt 47(5): 355-360.

Weisshaar, E., M. Weiss, T. Mettang, G. Yosipovitch and Z. Zylicz (2015). "Paraneoplastic itch: An expert position statement from the Special Interest Group (SIG) of the International Forum on the Study of Itch (IFSI)." Acta Derm Ven 95: 261-165.

Welsh, A. L. (1955). Dermatologist's handbook. Springfield, Illinois, Charls C Thomas. Publisher.

Wikstrom, B., R. Gellert, S. D. Ladefoged, Y. Danda, M. Akai, K. Ide, M. Ogasawara, Y. Kawashima, K. Ueno, A. Mori and Y. Ueno (2005). "Kappa-opioid system in uremic pruritus: multicenter, randomized, double-blind, placebo-controlled clinical studies." J Am Soc Nephrol 16(12): 3742-3747.

Winkelmann, R. K., S. M. Connolly, J. A. Doyle and A. Padilha-Goncalves (1984). "Thalidomide treatment of prurigo nodularis." Acta Derm Venereol 64(5): 412-417.

Wojtowicz-Prus, E., K. Kilis-Pstrusinska, A. Reich, K. Zachwieja, M. Miklaszewska and M. Szczepanska (2016). "Chronic Kidney Disease-associated pruritus in children." Acta derm Venereol.

Wolf, R. and A. Krakowski (1988). "Variations in aquagenic pruritus and treatment alternatives." J Am Acad Dermatol 18(5 Pt 1): 1081-1083.

Wolfhagen, F. H., E. Sternieri, W. C. Hop, G. Vitale, M. Bertolotti and H. R. Van Buuren (1997). "Oral naltrexone treatment for cholestatic pruritus: a double-blind, placebo-controlled study." Gastroenterology 113(4): 1264-1269.

Wolking, S., H. Lerche and M. Dihné (2013). "Episodic itch in a case of spinal glioma." BMC Neurol(13): 124.

Wollenberg, A., S. Barbarot, T. Bieber, S. Christen-Zaech, M. Deleuran, A. Fink-Wagner, U. Gieler, G. Girolomoni, S. Lau, A. Muraro, M. Czarnecka-Operacz, T. Schäfer, P. Schmid-Grendelmeier, D. Simon, Z. Szalai, J. C. Szepietowski, A. Taïeb, A. Torrelo, T. Werfel, J. Ring, E. D. F. (EDF), t. E. A. o. D. a. V. (EADV), t. E. A. o. A. a. C. I. (EAACI), t. E. T. F. o. A. D. (ETFAD), E. F. o. A. a. A. D. P. A. (EFA), t. E. S. f. D. a. P. (ESDaP), t. E. S. o. P. D. (ESPD), G. A. a. A. E. N. (GA2LEN) and t. E. U. o. M. S. (UEMS) (2018). "Consensus-based European guidelines for treatment of atopic eczema (atopic dermatitis) in adults and children: part II." J Eur Acad Dermatol Venereol 32(6): 850-878.

Wollenberg, A., S. Barbarot, T. Bieber, S. Christen-Zaech, M. Deleuran, A. Fink-Wagner, U. Gieler, G. Girolomoni, S. Lau, A. Muraro, M. Czarnecka-Operacz, T. Schäfer, P. Schmid-Grendelmeier, D. Simon, Z. Szalai, J. C. Szepietowski, A. Taïeb, A. Torrelo, T. Werfel, J. Ring,

t. E. D. F. (EDF), t. E. A. o. D. a. V. (EADV), t. E. A. o. A. a. C. I. (EAACI), t. E. T. F. o. A. D. (ETFAD), E. F. o. A. a. A. D. P. A. (EFA), t. E. S. f. D. a. P. (ESDaP), t. E. S. o. P. D. (ESPD), G. A. a. A. E. N. (GA2LEN) and t. E. U. o. M. S. (UEMS) (2018). "Consensus-based European guidelines for treatment of atopic eczema (atopic dermatitis) in adults and children: part I." J Eur Acad Dermatol Venereol 32(5): 657-682.

Wollenberg, A., A. Oranje, M. Deleuran, D. Simon, Z. Szalai, B. Kunz, A. Svensson, S. Barbarot, L. von Kobyletzki, A. Taieb, M. de Bruin-Weller, T. Werfel, M. Trzeciak, C. Vestergard, J. Ring and U. Darsow (2016). "European Task Force on Atopic Dermatitis/EADV Eczema Task Force. ETFAD/EADV Eczema task force 2015 position paper on diagnosis and treatment of atopic dermatitis in adult and paediatric patients." J Eur Acad Dermatol Venereol 30(5): 729-747.

Wollenberg, A., A. Oranje, M. Deleuran, D. Simon, Z. Szalai, B. Kunz, A. Svensson, S. Barbarot, L. von Kobyletzki, A. Taieb, M. de Bruin-Weller, T. Werfel, M. Trzeciak, C. Vestergard, J. Ring, U. Darsow and E. E. T. F. European Task Force on Atopic Dermatitis (2016). "ETFAD/EADV Eczema task force 2015 position paper on diagnosis and treatment of atopic dermatitis in adult and paediatric patients." J Eur Acad Dermatol Venereol 30(5): 729-747.

Wollenberg, A., A. Oranje, M. Deleuran, D. Simon, Z. Szalai, B. Kunz, A. Svensson, S. Barbarot, L. von Kobyletzki, A. Taieb, M. de Bruin-Weller, T. Werfel, M. Trzeciak, C. Vestergard, J. Ring, U. Darsow and E. T. F. o. A. D. E. E. T. Force (2016). "ETFAD/EADV Eczema task force 2015 position paper on diagnosis and treatment of atopic dermatitis in adult and paediatric patients." J Eur Acad Dermatol Venereol 30(5): 729-747.

Wollina, U., G. Hansel, A. Koch and M. B. Abdel-Naser (2006). "Topical pimecrolimus for skin disease other than atopic dermatitis." Expert Opin Pharmacother 7(14): 1967-1975.

Xifra, A., J. M. Carrascosa and C. Ferrandiz (2005). "Narrow-band ultraviolet B in aquagenic pruritus." Br J Dermatol 153(6): 1233-1234.

Yagi, M., A. Tanaka, T. Namisaki, A. Takahashi, M. Abe, A. Honda, Y. Matsuzaki, H. Ohira, H. Yoshiji, H. Takikawa and J. P. S. G. (JPBCSG) (2018). "Is patient-reported outcome improved by nalfurafine hydrochloride in patients with primary biliary cholangitis and refractory pruritus? A post-marketing, single-arm, prospective study." J Gastroenterol.

Yalcin, B., E. Tamer, G. G. Toy, P. Oztas, M. Hayran and N. Alli (2006). "The prevalence of skin diseases in the elderly: analysis of 4099 geriatric patients." Int J Dermatol 45(6): 672-676.

Yin, Q., J. Li, Y. Xia, R. Zhang, J. Wang, W. Lu, Y. Zhou, Y. Zheng, H. Abudumijiti, R. Chen, K. Chen, S. Li, T. Liu, F. Wang, J. Lu, Y. Zhou and C. Guo (2015). "Systematic review and meta-analysis: bezafibrate in patients with primary biliary cirrhosis." Drug Des Devel Ther 9: 5407-5419.

Yosipovitch, G., M. I. Duque, K. Fast, A. G. Dawn and R. C. Coghill (2007). "Scratching and noxious heat stimuli inhibit itch in humans: a psychophysical study." Br J Dermatol 156(4): 629-634.

Yosipovitch, G., A. Goon, J. Wee, Y. H. Chan and C. L. Goh (2000). "The prevalence and clinical characteristics of pruritus among patients with extensive psoriasis." Br J Dermatol 143: 969-973.

Yosipovitch, G., A. T. Goon, J. Wee, Y. H. Chan, I. Zucker and C. L. Goh (2002). "Itch characteristics in Chinese patients with atopic dermatitis using a new questionnaire for the assessment of pruritus." Int J Dermatol 41(4): 212-216.

Yosipovitch, G., S. Ständer, M. B. Kerby, J. W. Larrick, A. J. Perlman, E. F. Schnipper, X. Zhang, J. Y. Tang, T. Luger and M. Steinhoff (2018). "Serlopitant for the treatment of chronic pruritus: Results of a randomized, multicenter, placebo-controlled phase 2 clinical trial." J Am Acad Dermatol 78(5): 882-891.e810.

Yosipovitch, G., M. W. Sugeng, Y. H. Chan, A. Goon, S. Ngim and C. L. Goh (2001). "The effect of topically applied aspirin on localized circumscribed neurodermatitis." J Am Acad Dermatol 45(6): 910-913.

Yosipovitch, G., C. Szolar, X. Y. Hui and H. Maibach (1996). "Effect of topically applied menthol on thermal, pain and itch sensations and biophysical properties of the skin." Arch Dermatol Res 288(5-6): 245-248.

Young, T. A., T. S. Patel, F. Camacho, A. Clark, B. I. Freedman, M. Kaur, J. Fountain, L. L. Williams, G. Yosipovitch and A. B. J. Fleischer (2009). "A pramoxine-based anti-itch lotion is more effective than a control lotion for the treatment of uremic pruritus in adult hemodialysis patients." J Dermatolog Treat 20(2): 76-81.

Yuan, C., X. M. Wang, A. Guichard, Y. M. Tan, C. Y. Qian, L. J. Yang and P. Humbert (2014). "N-palmitoylethanolamine and N-acetylethanolamine are effective in asteatotic eczema:

results of a randomized, double-blind, controlled study in 60 patients." Clin Interv Aging 17(9): 1163-1169.

Yue, J., S. Jiao, Y. Xiao, W. Ren, T. Zhao and J. Meng (2015). "Comparison of pregabalin with ondansetron in treatment of uremic pruritus in dialysis patients: a prospective, randomized, double-blind study." Int Urol Nephrol 47(1): 161–167.

Zanardelli, M., M. Kovacevic, J. McCoy, X. Wang, A. Goren and T. Lotti (2016). "Management of chronic pruritus with a UV filtering topical cream." Dermatol Ther 29(2): 101-103.

Zeidler, C., H. Lüling, A. Dieckhöfer, N. Osada, F. Schedel, S. Steinke, M. Augustin and S. Ständer (2015). "Capsaicin 8% cutaneous patch: a promising treatment for brachioradial pruritus?" Br J Dermatol 172(6): 1669-1671.

Zeidler, C. and S. Ständer (2014). "Secondary generalized brachioradial pruritus. An uncommon but easy-to-use differential diagnostic approach to generalized pruritus." Hautarzt 65(1): 56-58.

Zhai, H., S. Frisch, A. Pelosi, S. Neibart and H. I. Maibach (2000). "Antipruritic and thermal sensation effects of hydrocortisone creams in human skin." Skin Pharmacol Appl Skin Physiol 13(6): 352-357.

Zhao, Z. Q., F. Q. Huo, J. Jeffry, L. Hampton, S. Demehri, S. Kim, X. Y. Liu, D. M. Barry, L. Wan, Z. C. Liu, H. Li, A. Turkoz, K. Ma, L. A. Cornelius, R. Kopan, J. F. J. Battey, J. Zhong and Z. F. Chen (2013). "Chronic itch development in sensory neurons requires BRAF signaling pathways." J Clin Invest 123(11): 4769-4780.

Zuberbier, T., W. Aberer, R. Asero, A. H. Abdul Latiff, D. Baker, B. Ballmer-Weber, J. A. Bernstein, C. Bindslev-Jensen, Z. Brzoza, R. Buense Bedrikow, G. W. Canonica, M. K. Church, T. Craig, I. V. Danilycheva, C. Dressler, L. F. Ensina, A. Giménez-Arnau, K. Godse, M. Gonçalo, C. Grattan, J. Hebert, M. Hide, A. Kaplan, A. Kapp, C. H. Katelaris, E. Kocatürk, K. Kulthanan, D. Larenas-Linnemann, T. A. Leslie, M. Magerl, P. Mathelier-Fusade, R. Y. Meshkova, M. Metz, A. Nast, E. Nettis, H. Oude-Elberink, S. Rosumeck, S. S. Saini, M. Sánchez-Borges, P. Schmid-Grendelmeier, P. Staubach, G. Sussman, E. Toubi, G. A. Vena, C. Vestergaard, B. Wedi, R. N. Werner, Z. Zhao and M. Maurer (2018). "The EAACI/GA<sup>2</sup>LEN/EDF/WAO Guideline for the Definition, Classification, Diagnosis and Management of Urticaria. The 2017 Revision and Update." Allergy.

Zuberbier, T., W. Aberer, R. Asero, C. Bindslev-Jensen, Z. Brzoza, G. W. Canonica, M. K. Church, L. F. Ensina, A. Gimenez-Arnau, K. Godse, M. Gonçalo, C. Grattan, J. Hebert, M. Hide, A. Kaplan, A. Kapp, A. H. Abdul Latiff, P. Mathelier-Fusade, M. Metz, Nast, A., Saini, S. S., M. Sanchez-Borges, P. Schmid-Grendelmeier, F. E. R. Simons, P. Staubach, G. Sussman, E. Toubi, G. A. Vena, B. Wedi, X. J. Zhu and M. Maurer (2014). "The EAACI/GA(2) LEN/EDF/WAO Guideline for the definition, classification, diagnosis, and management of urticaria: the 2013 revision and update." Allergy 69: 868-887.

Zuberbier, T., C. Bindslev-Jensen, W. Canonica, C. E. Grattan, M. W. Greaves, B. M. Henz, A. Kapp, M. M. Kozel, M. Maurer, H. F. Merk, T. Schafer, D. Simon, G. A. Vena, B. Wedi and Eaaci/Ga2Len/Edf (2006). "EAACI/GA2LEN/EDF guideline: management of urticaria." Allergy 61(3): 321-331.

Zylicz, Z., M. Krajnik, A. A. Sorge and M. Costantini (2003). "Paroxetine in the treatment of severe non-dermatological pruritus: a randomized, controlled trial." J Pain Symptom Manage 26(6): 1105-1112.

Zylicz, Z., C. Smits and M. Krajnik (1998). "Paroxetine for pruritus in advanced cancer." J Pain Symptom Manage 16(2): 121-124.

Zylicz, Z., R. Twycross and E. A. Jones (2004). Pruritus in advanced disease. Oxford, Oxford University Press.